

Kasuistik 01-21

83-jähriger Mann

seit vielen Jahren langsam zunehmende Schwellung rechte Leiste
jetzt Hautulzeration

Befund

6,5 cm im Durchmesser großer scharf demarkierter Tumor im
subkutanen Fettgewebe



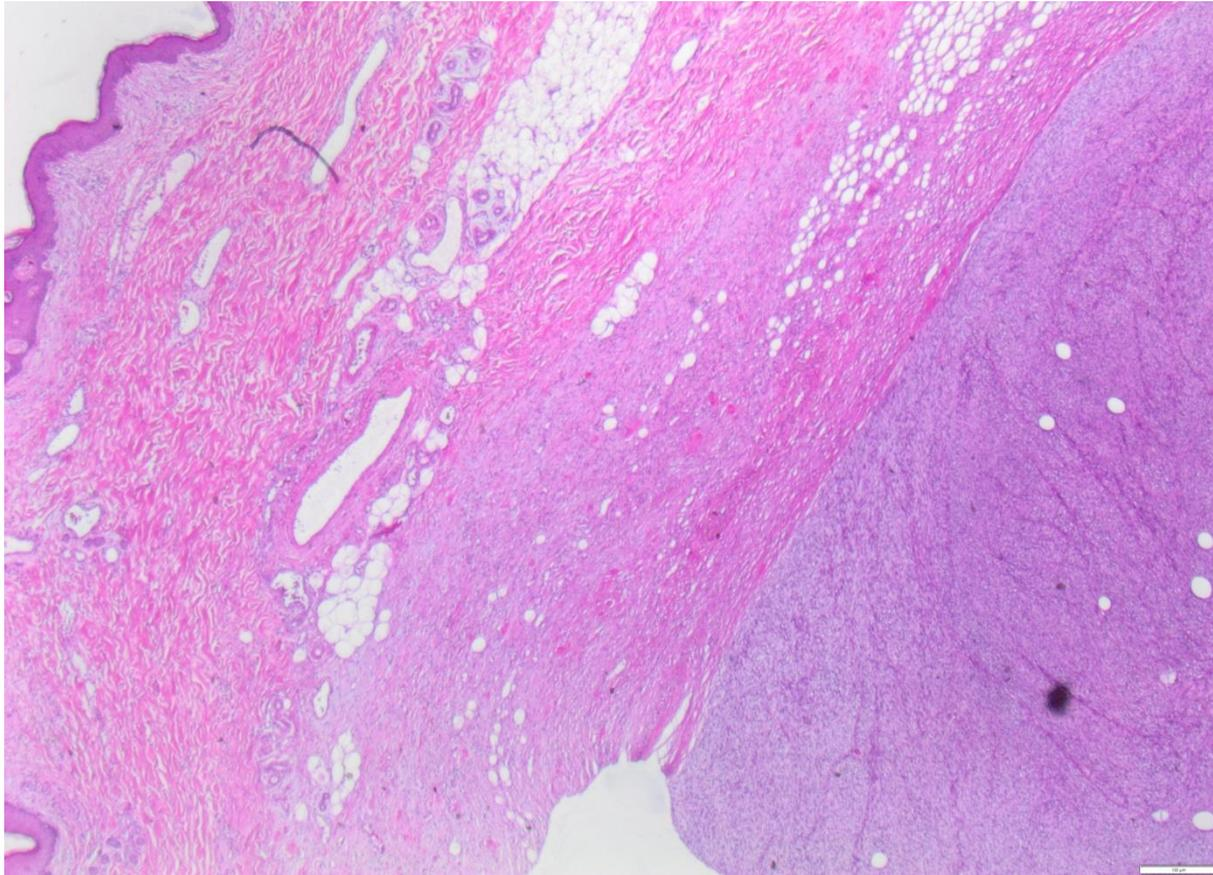

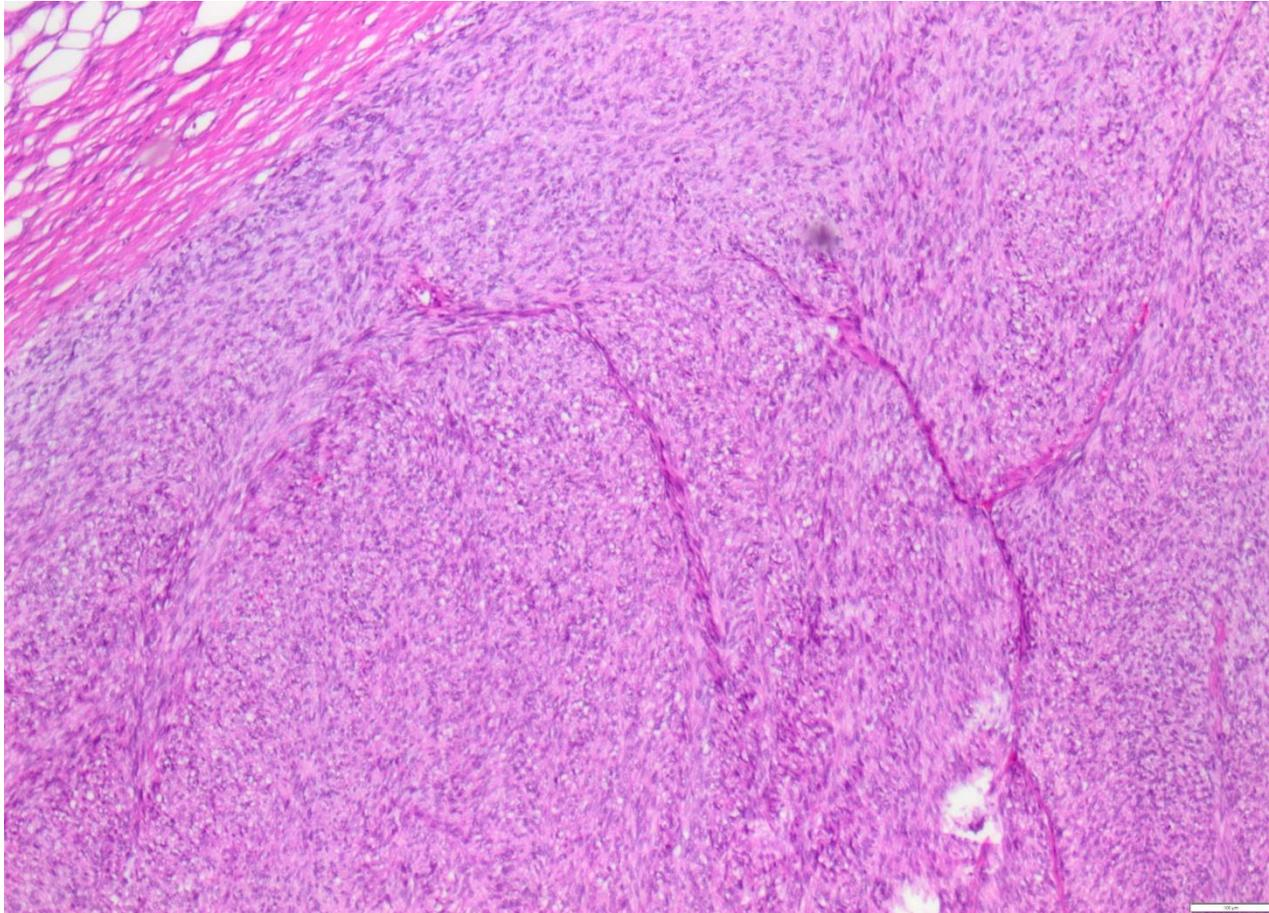

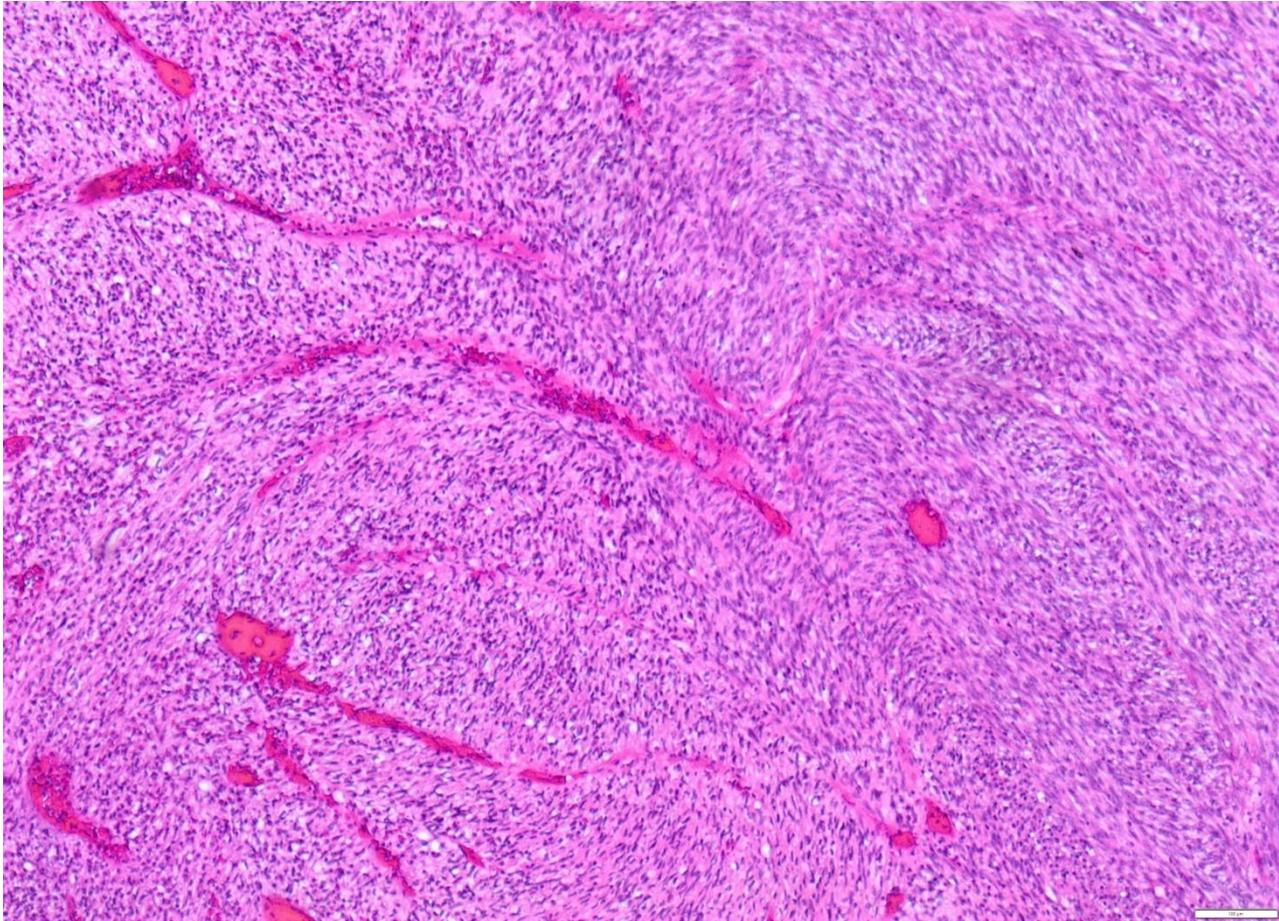

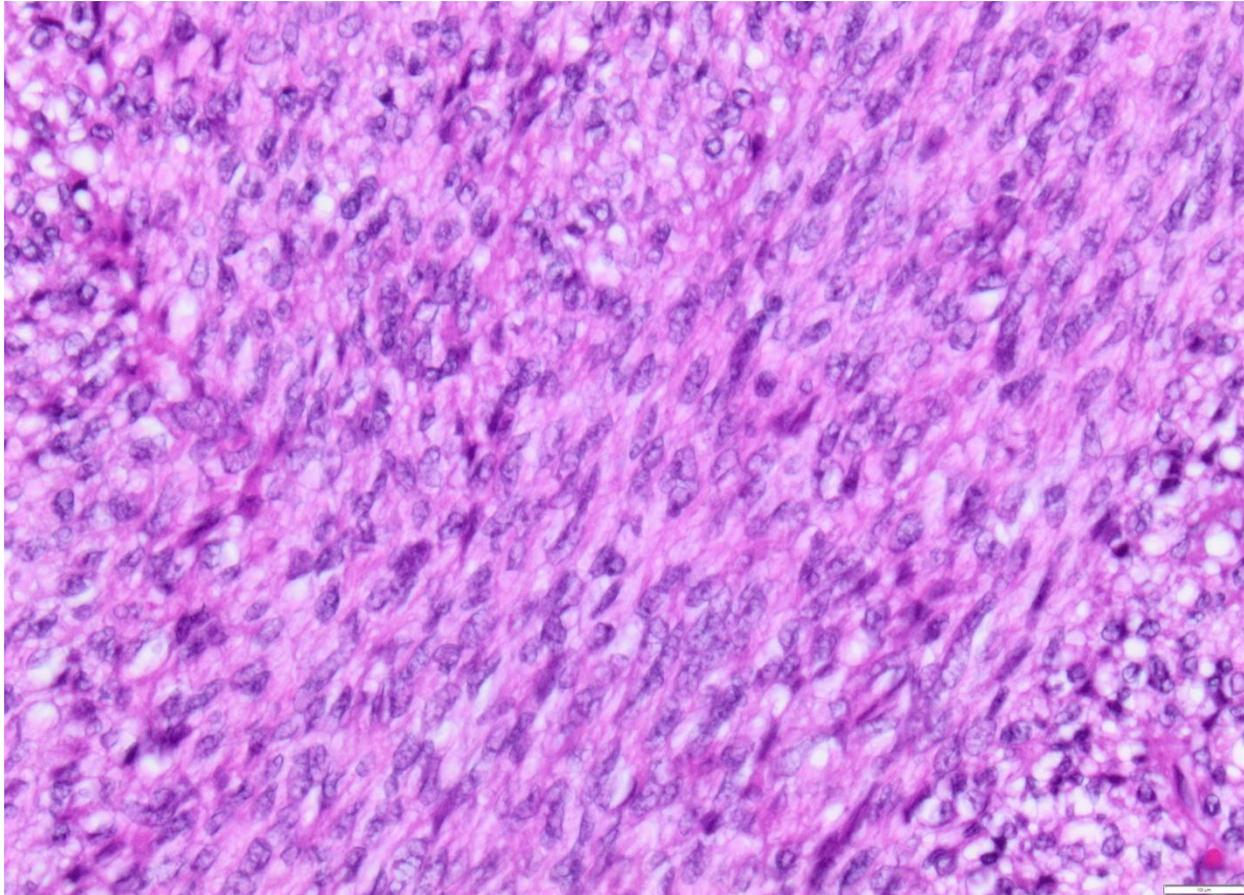

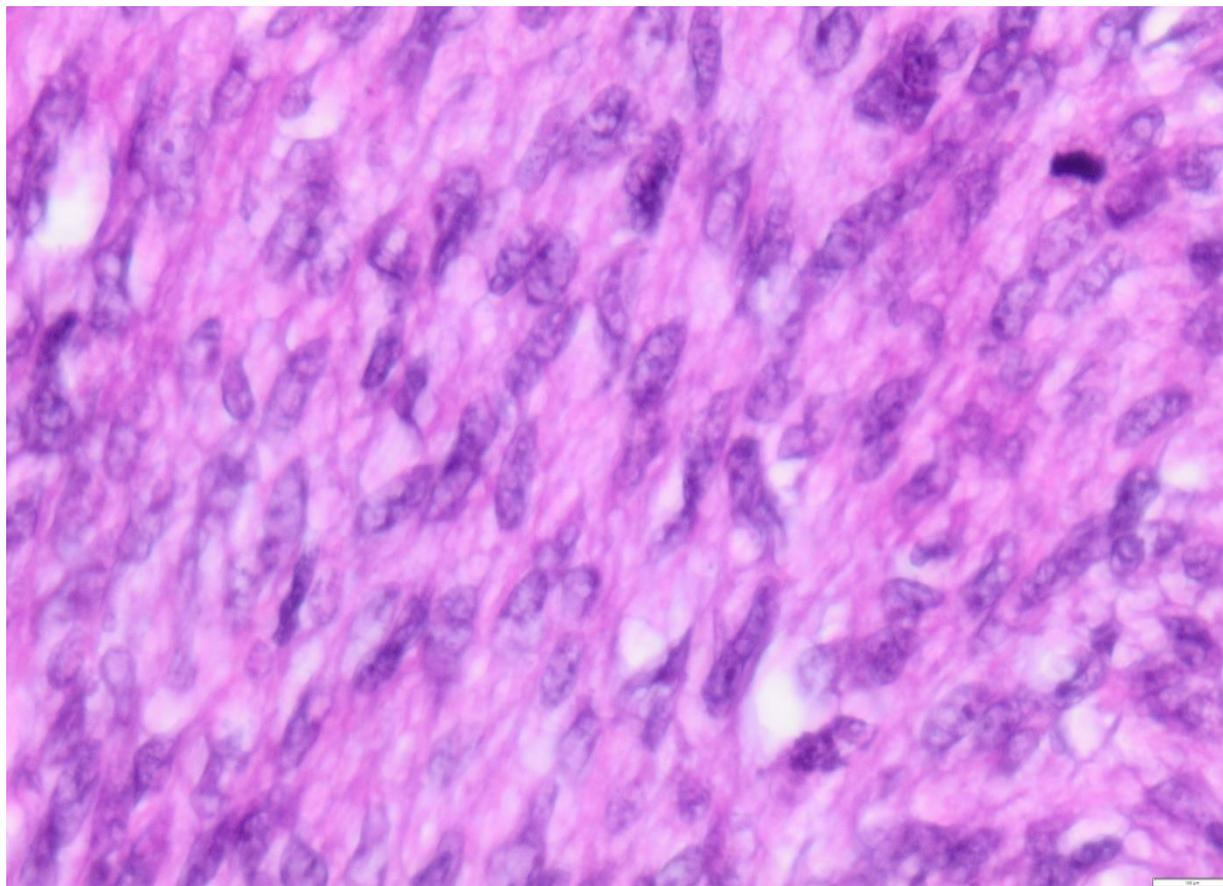

CD34



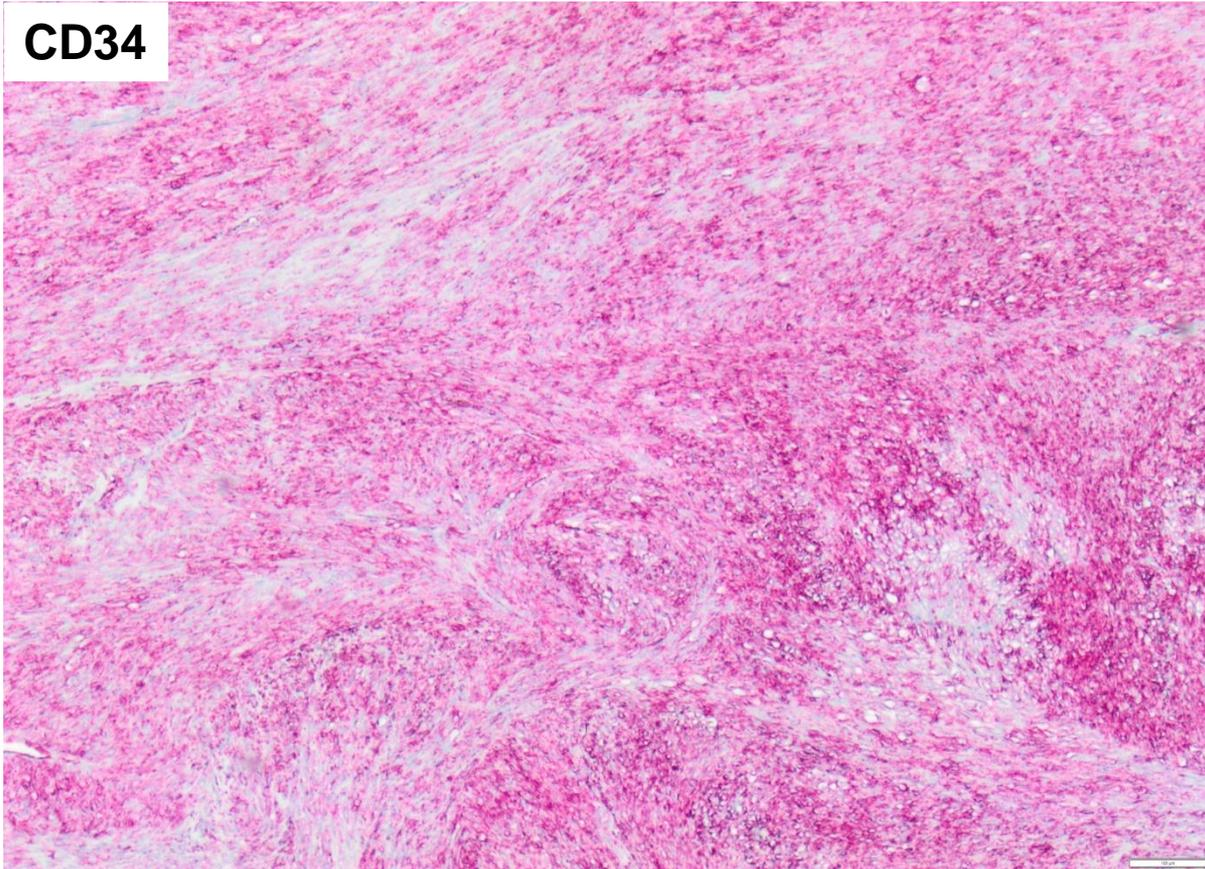

**Ki67
Areal 1**



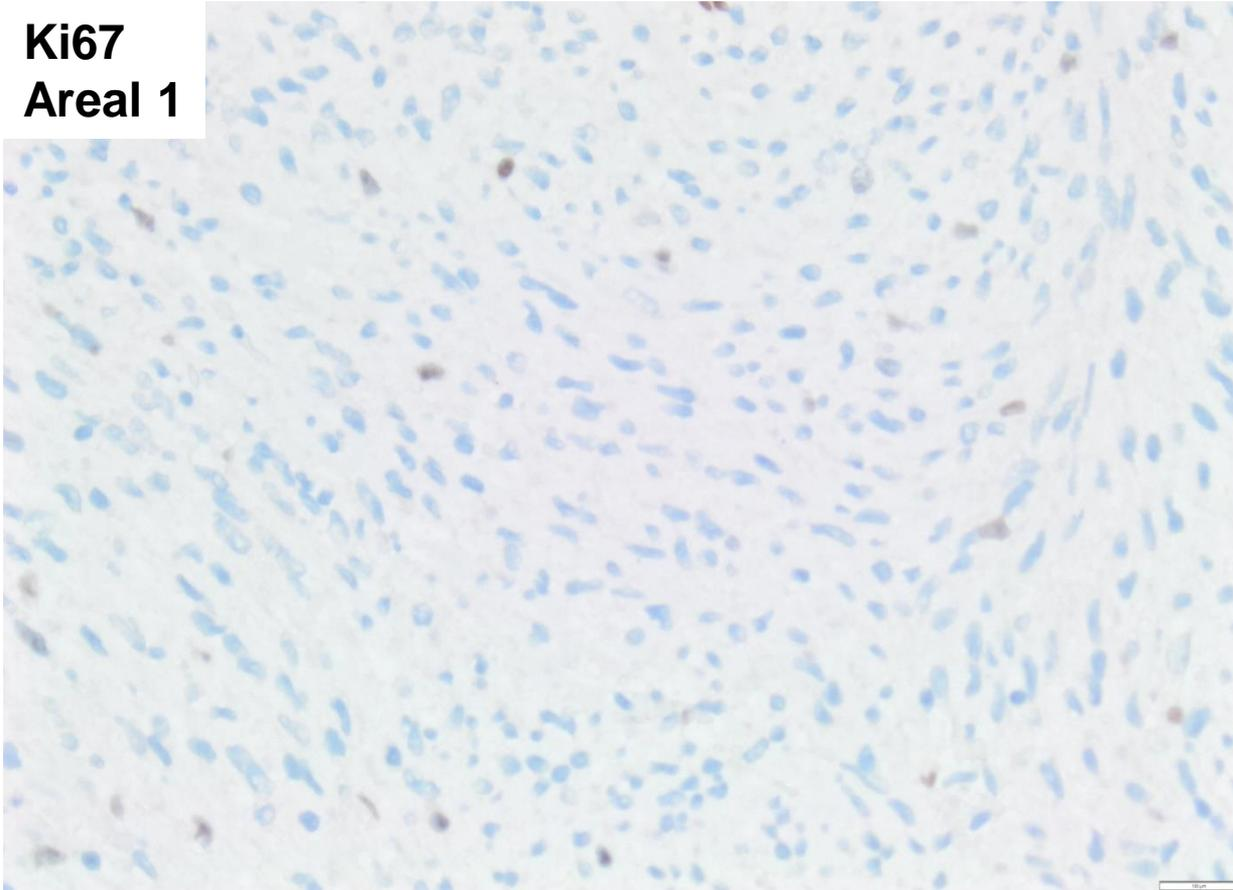

**Ki67
Areal 2**



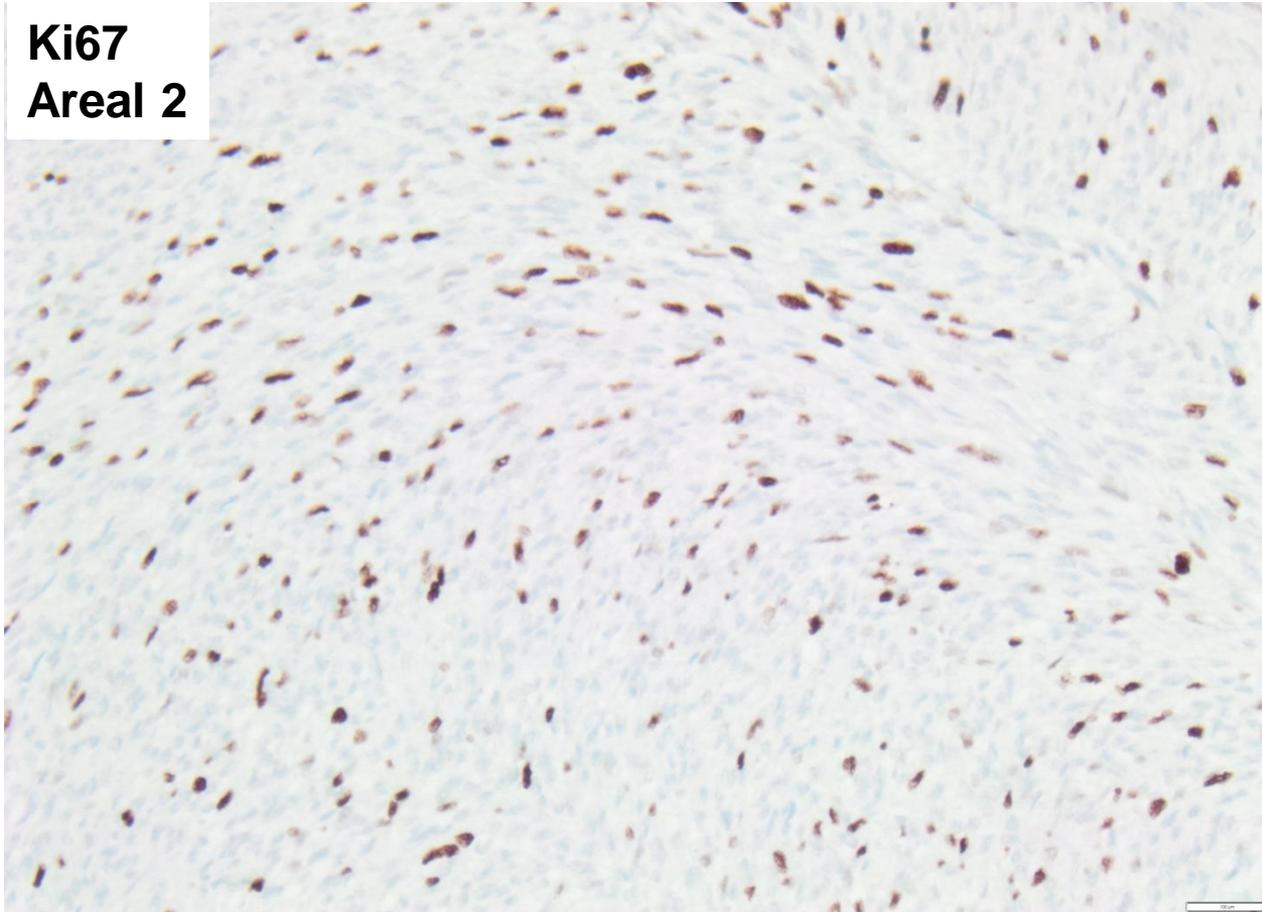

Kasuistik 01-21

Weitere IHC

Positiv: H3K27me3, bcl2, CD56

Negativ: Desmin, MyoD1, Aktin, S100, Sox10, CK8/18

Kasuistik 01-21

Welche Zusatzuntersuchungen beauftragen Sie?

Welche Diagnose stellen Sie?