

Kasuistik 02-21

66-jähriger Mann

seit Monaten Leistungseinschränkung und Dyspnoe

großer Tumor des hinteren Mediastinums unter Einbeziehung des Herzens

VATS-geführte Bx

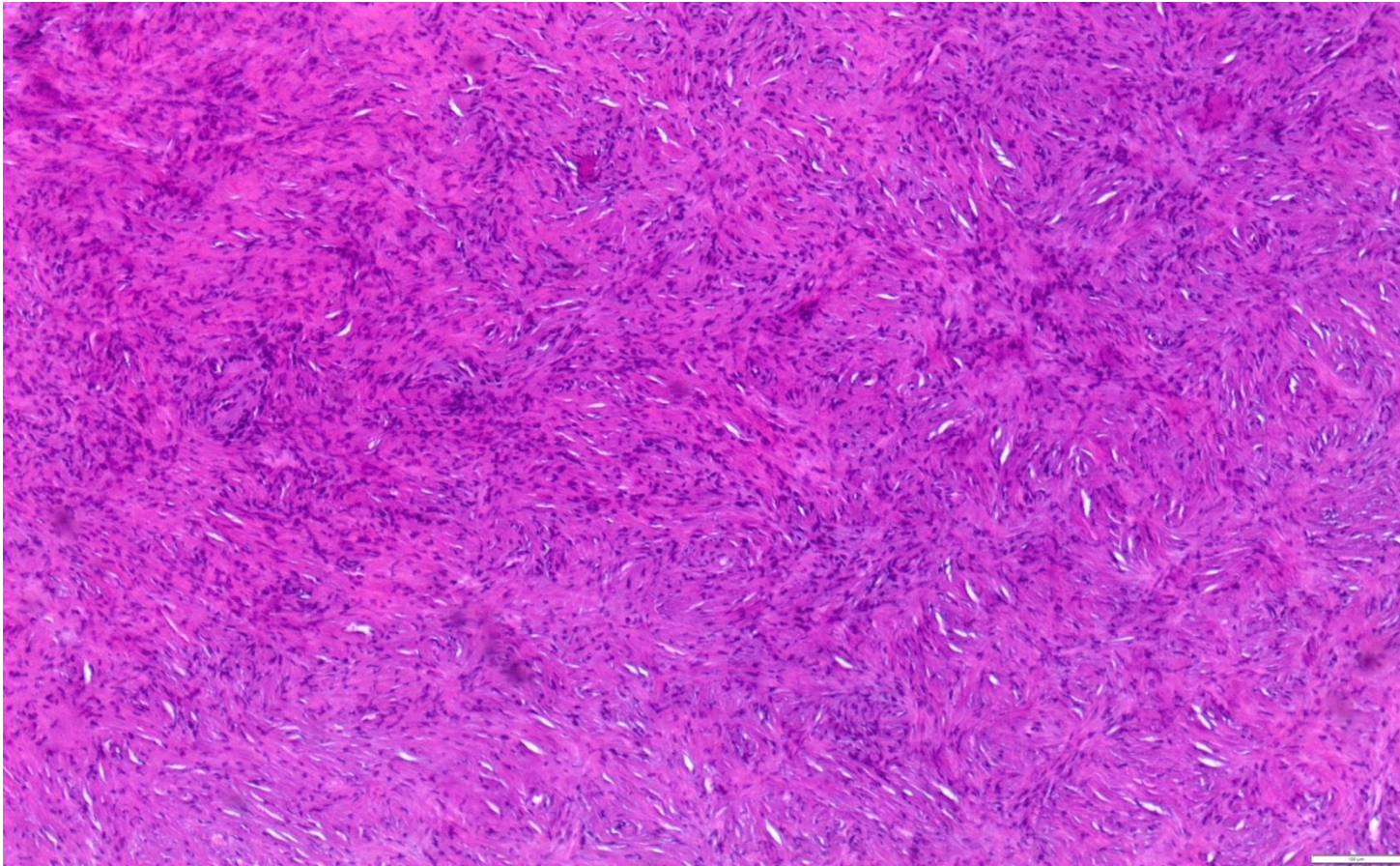

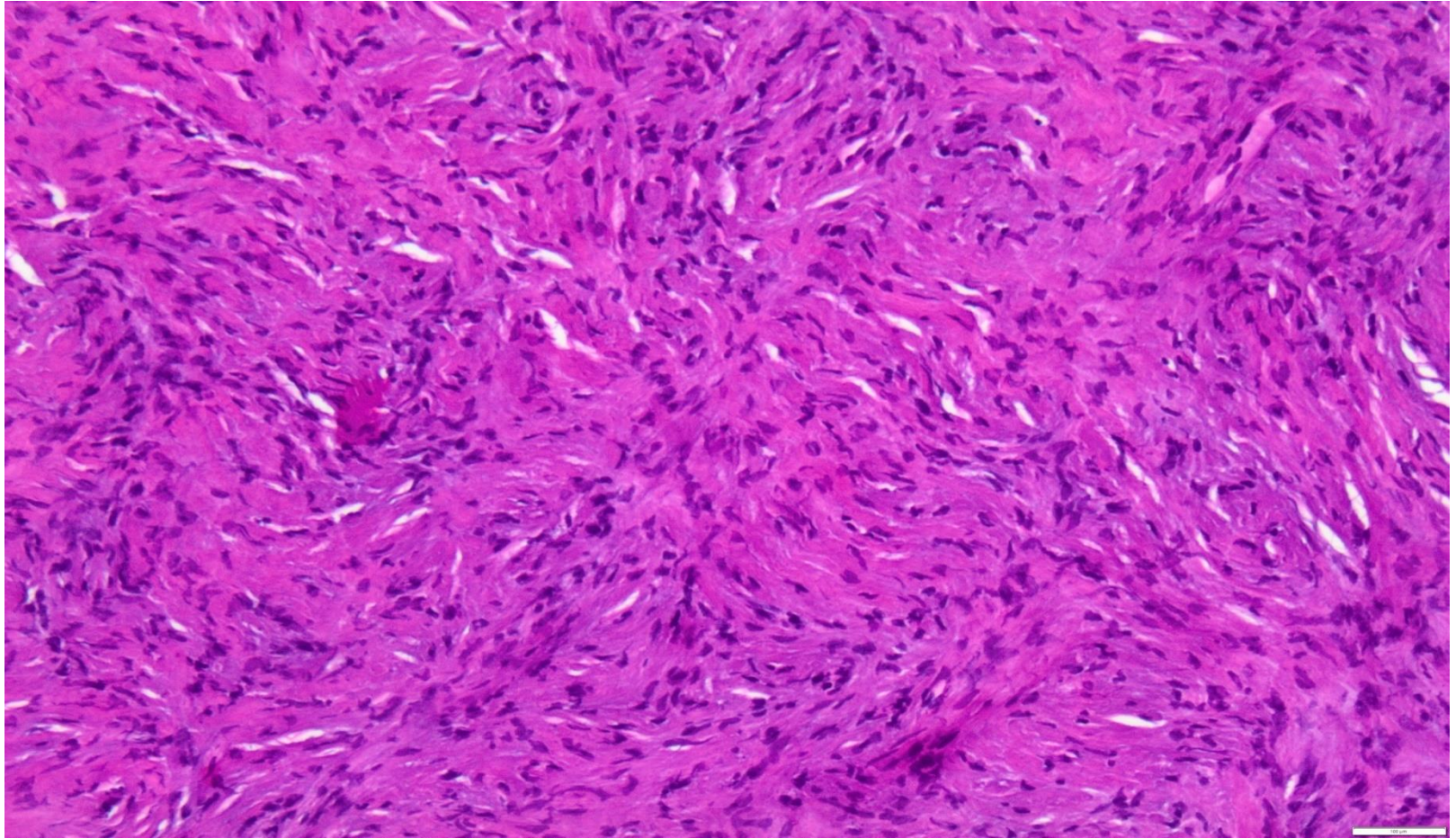

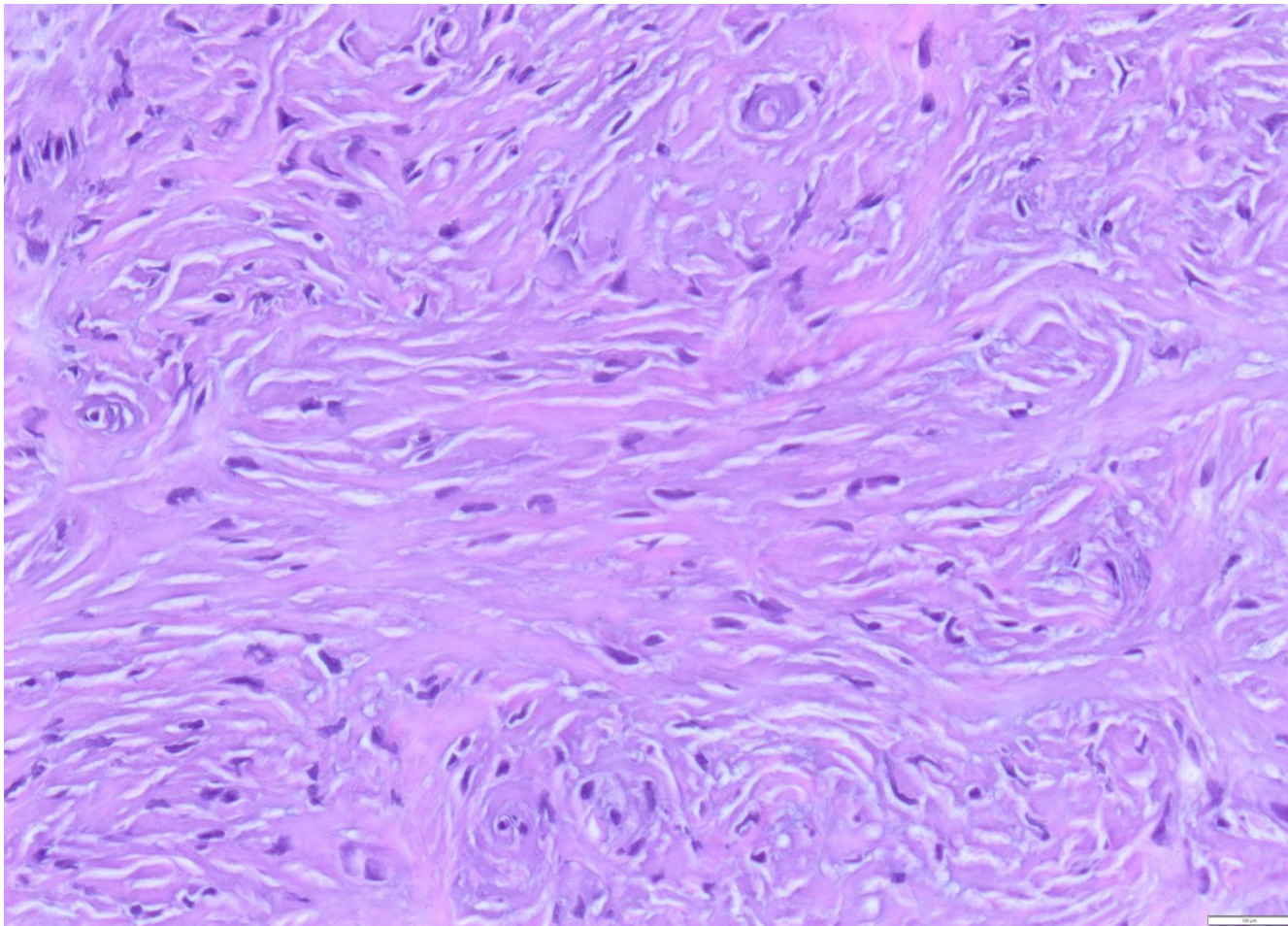

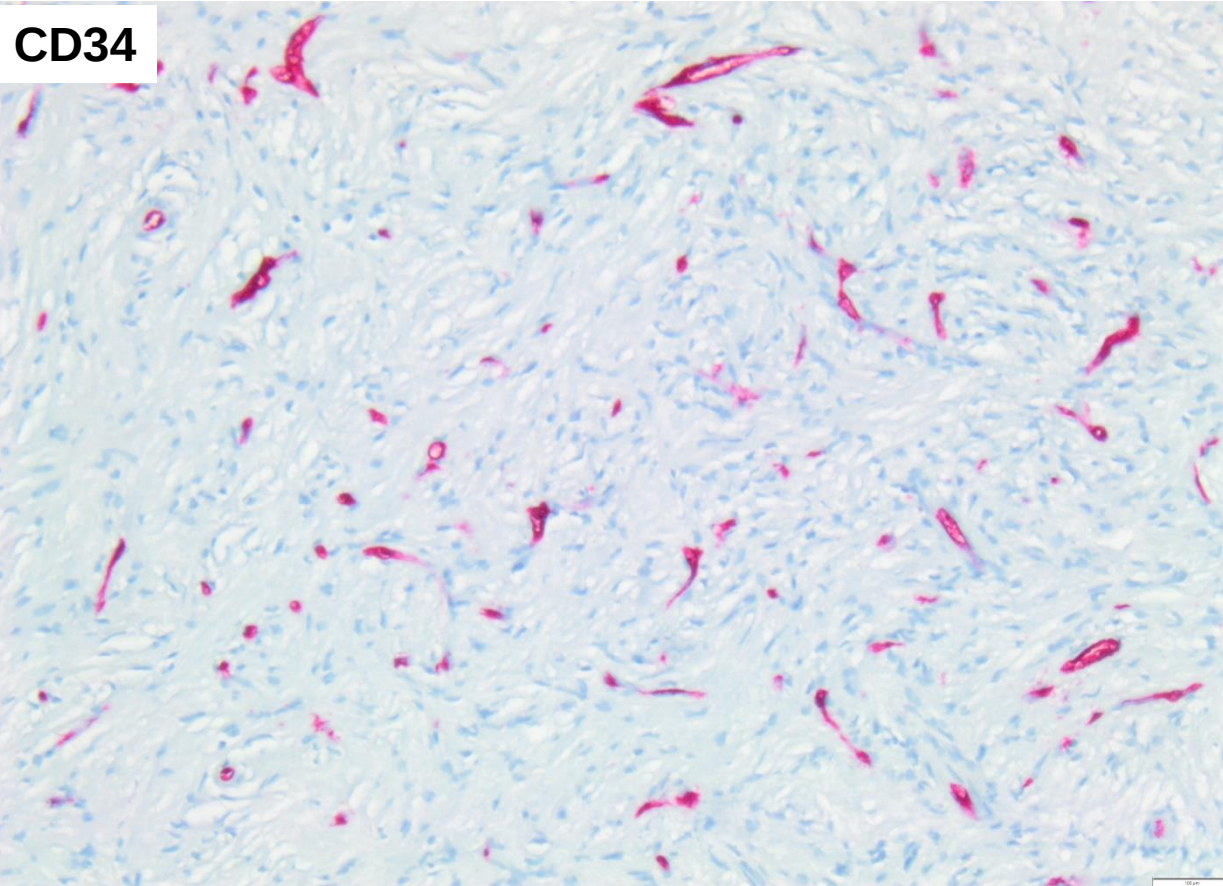

MUC4



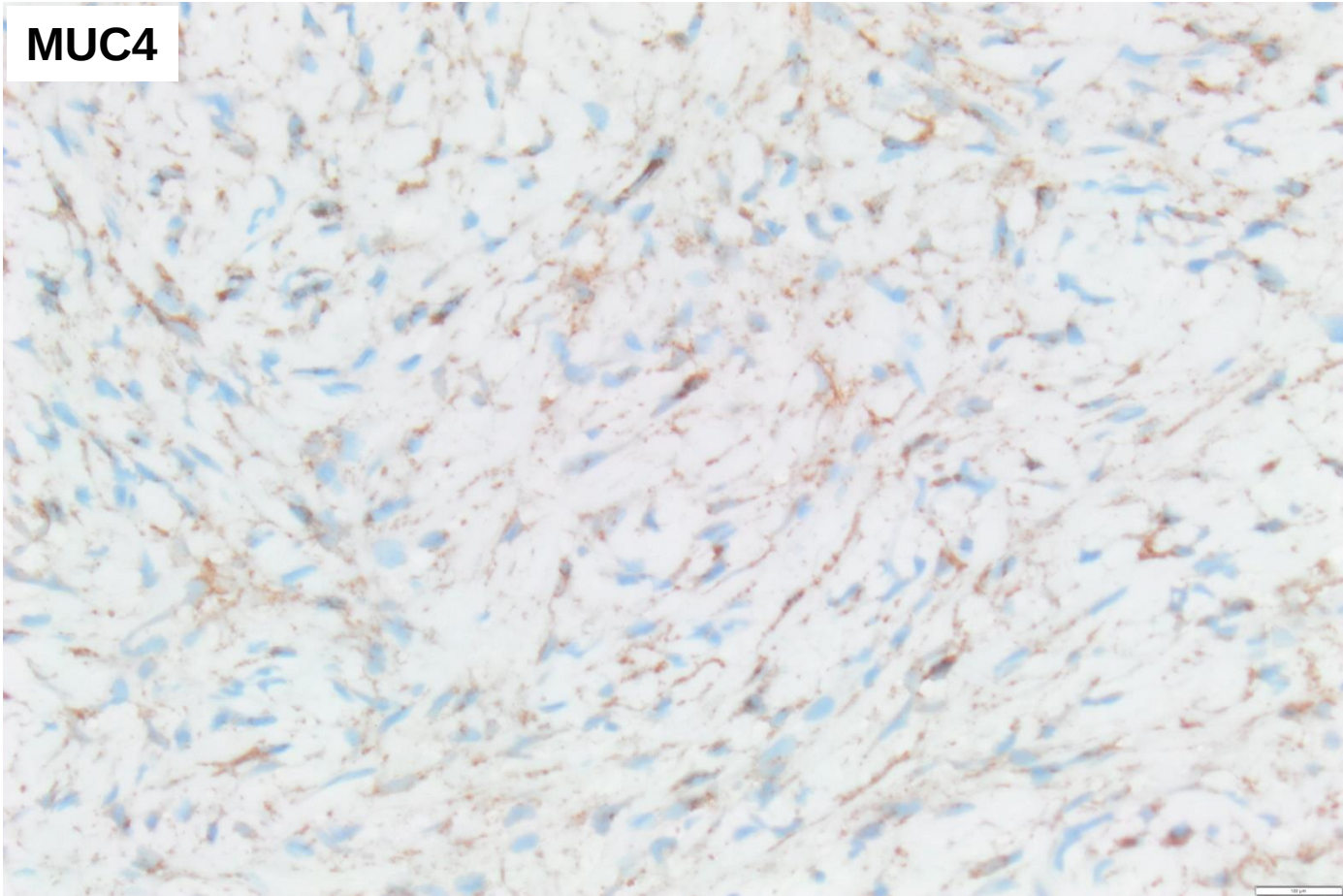

Ki67



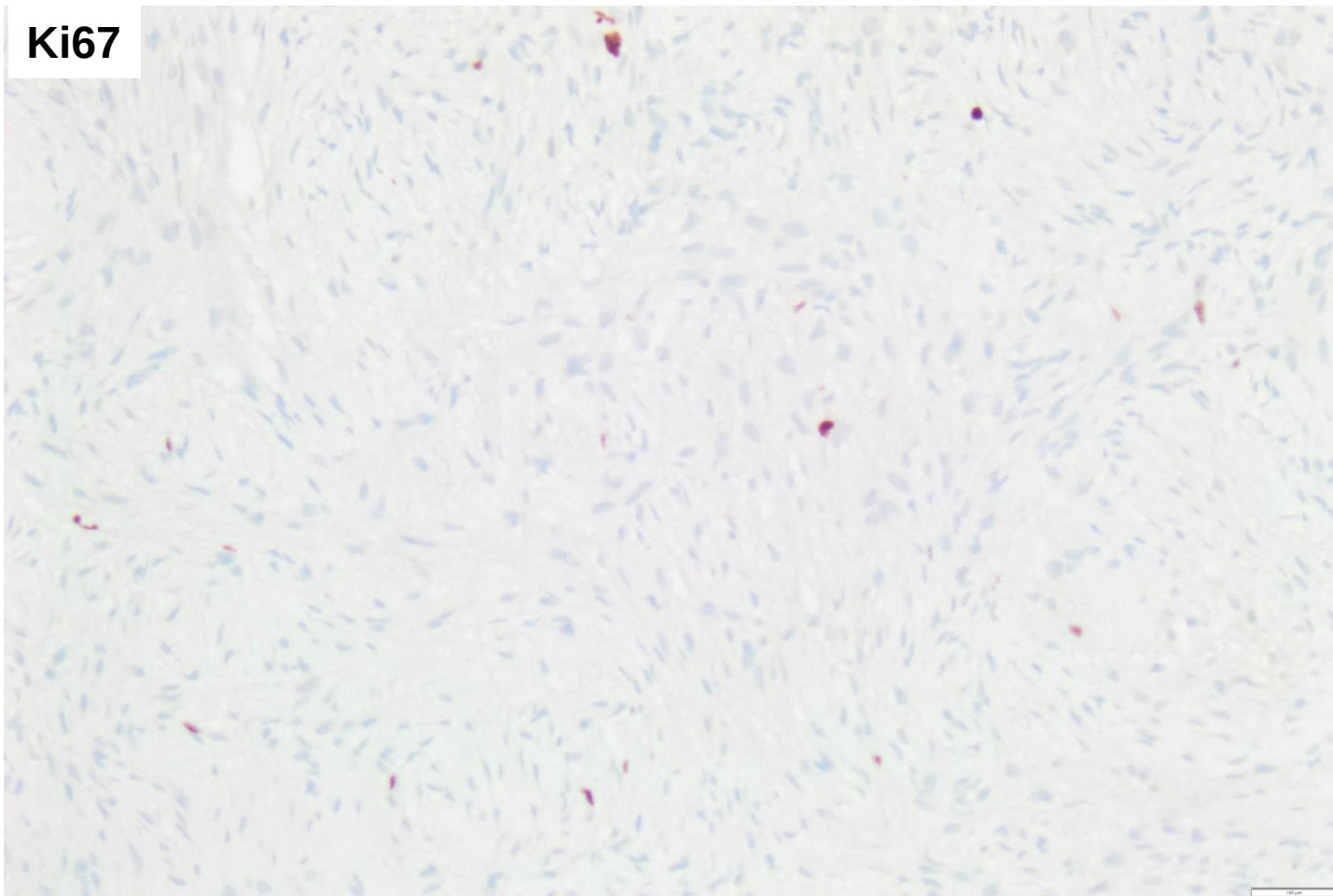

Kasuistik 02-21

Weitere IHC

Positiv: MUC4, bcl2

Negativ: Aktin, Desmin, S100, Sox10, CD99, CK, CD117, CD34, STAT6,
ER, PR, DOG1, b-catenin, ERG, Podoplanin, EMA, pan-TRK

Kasuistik 02-21

Welche Zusatzuntersuchungen beauftragen Sie?

Welche Diagnose stellen Sie?