

Kasuistik 04-21

28-jähriger Mann

Knoten der Schilddrüse

Befund

2,5 cm Knoten des rechten Schilddrüsenlappens



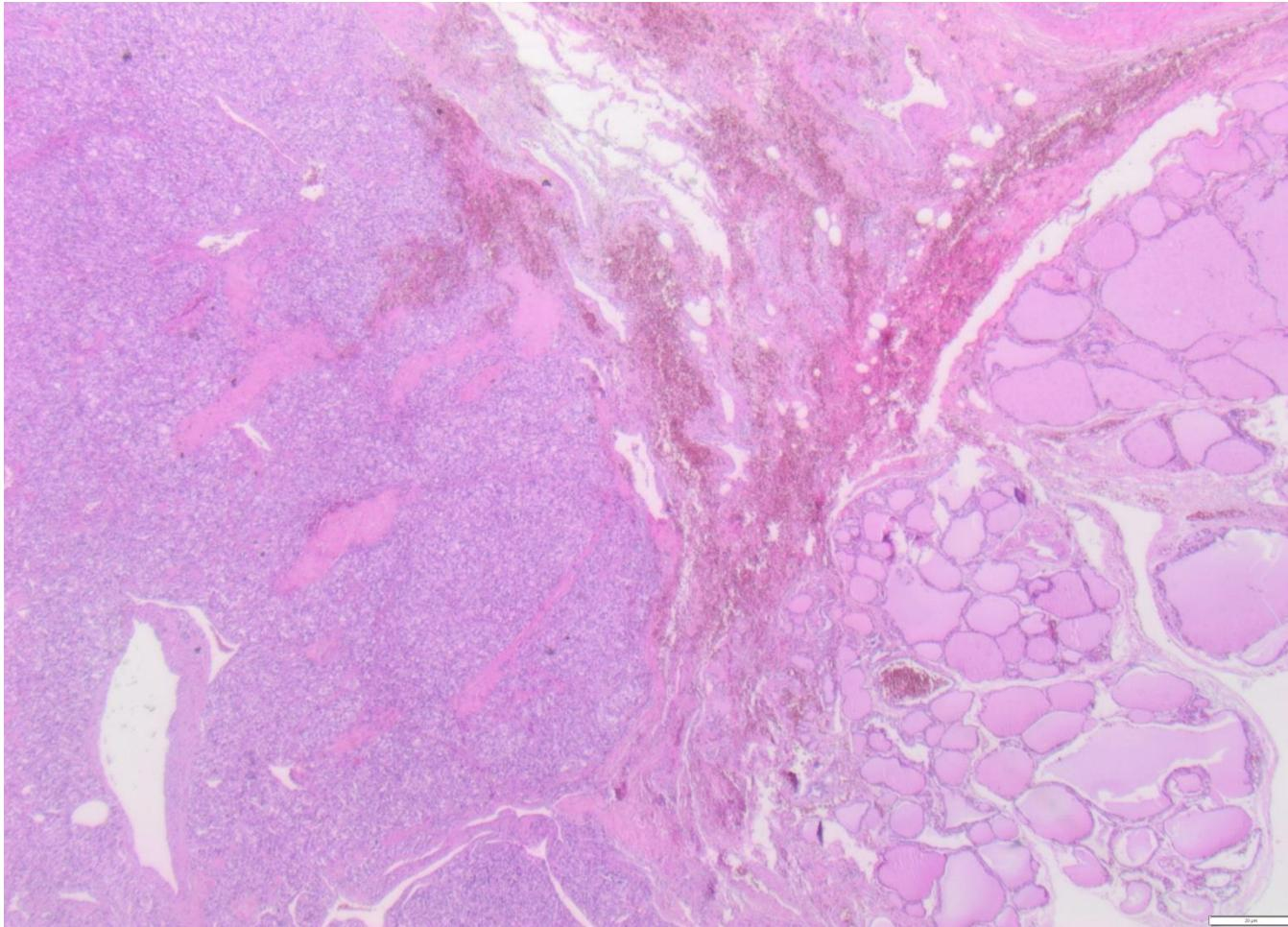

Kasuistik 04-21

MHH
Medizinische Hochschule
Hannover



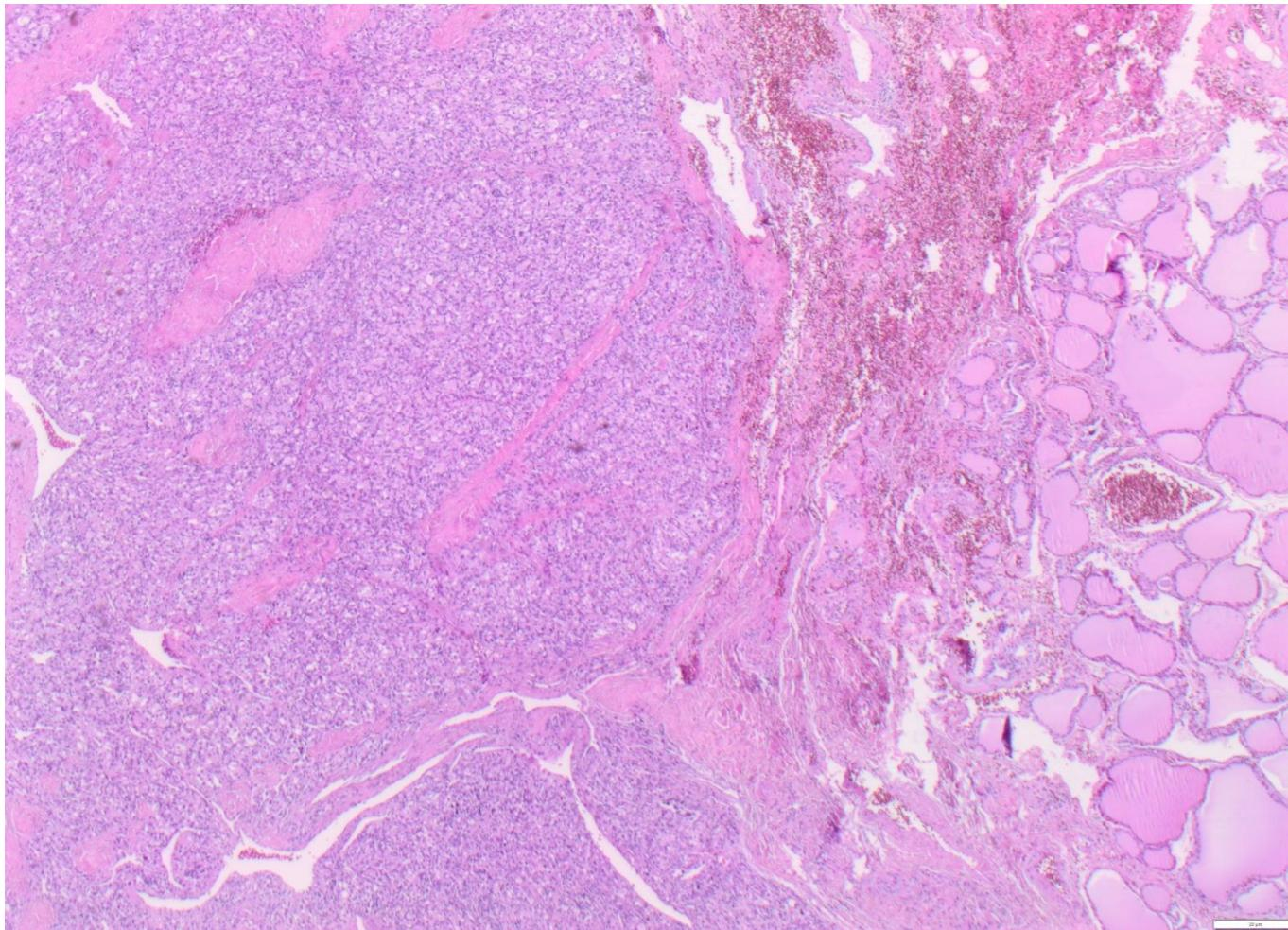

Kasuistik 04-21



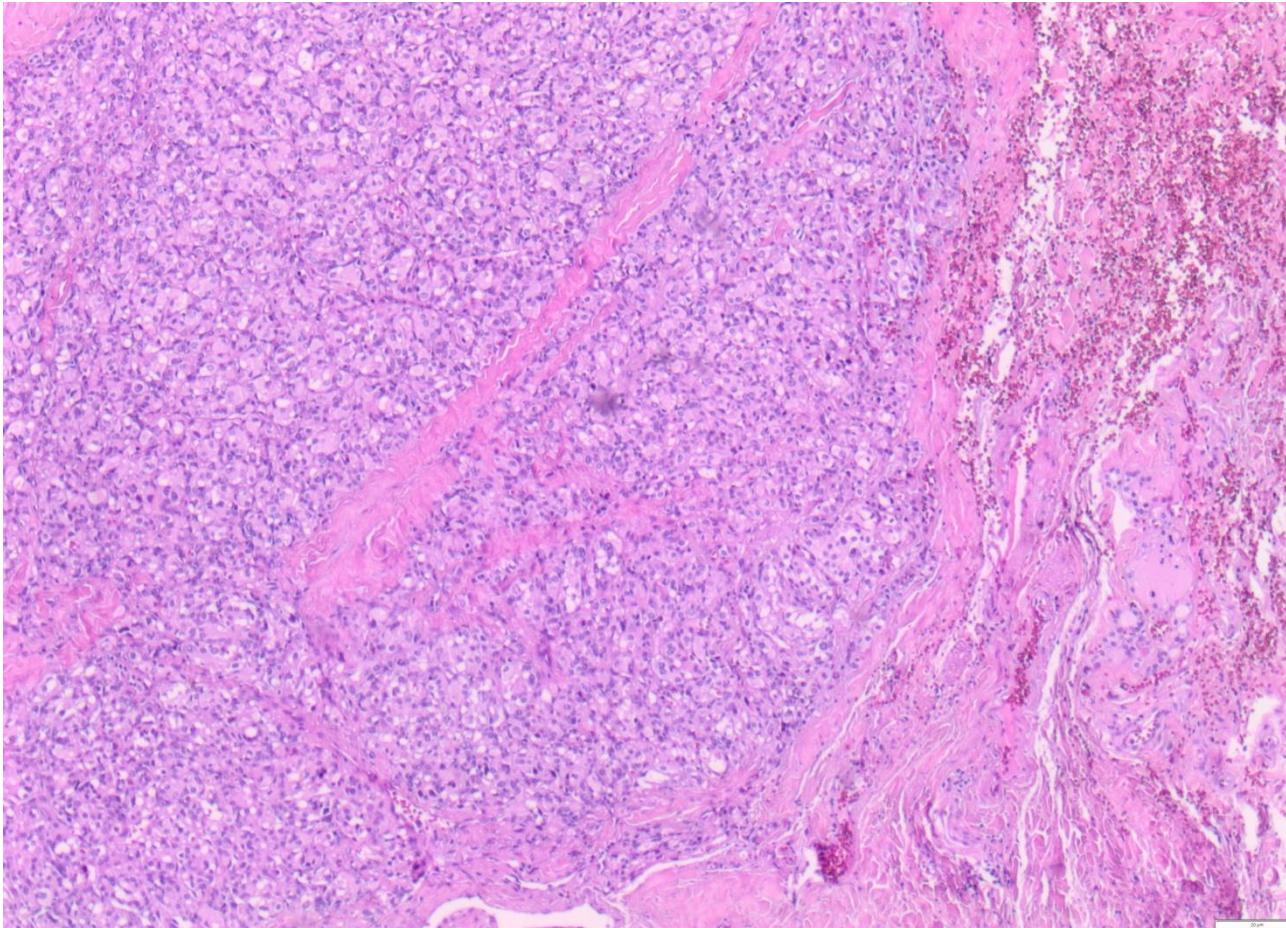

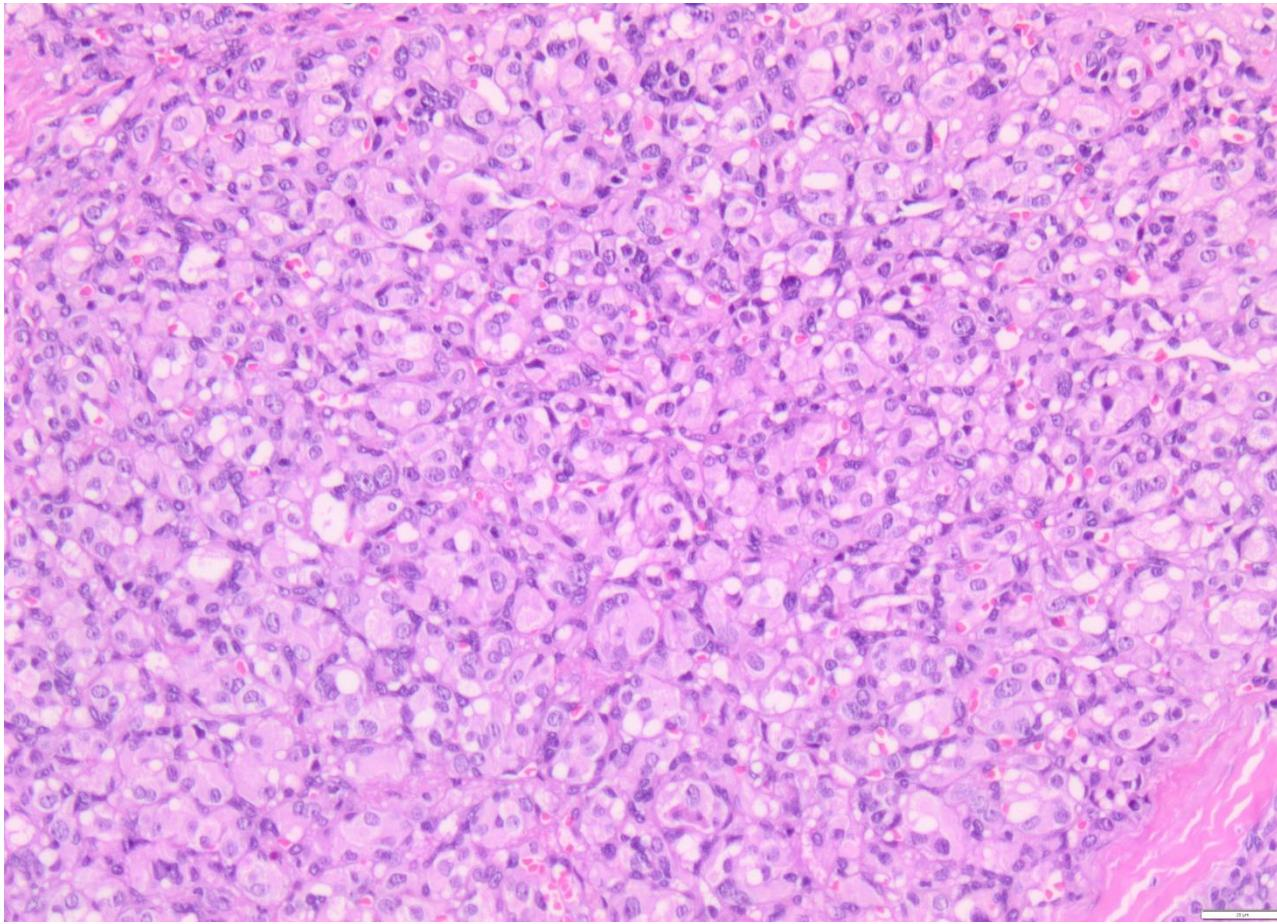

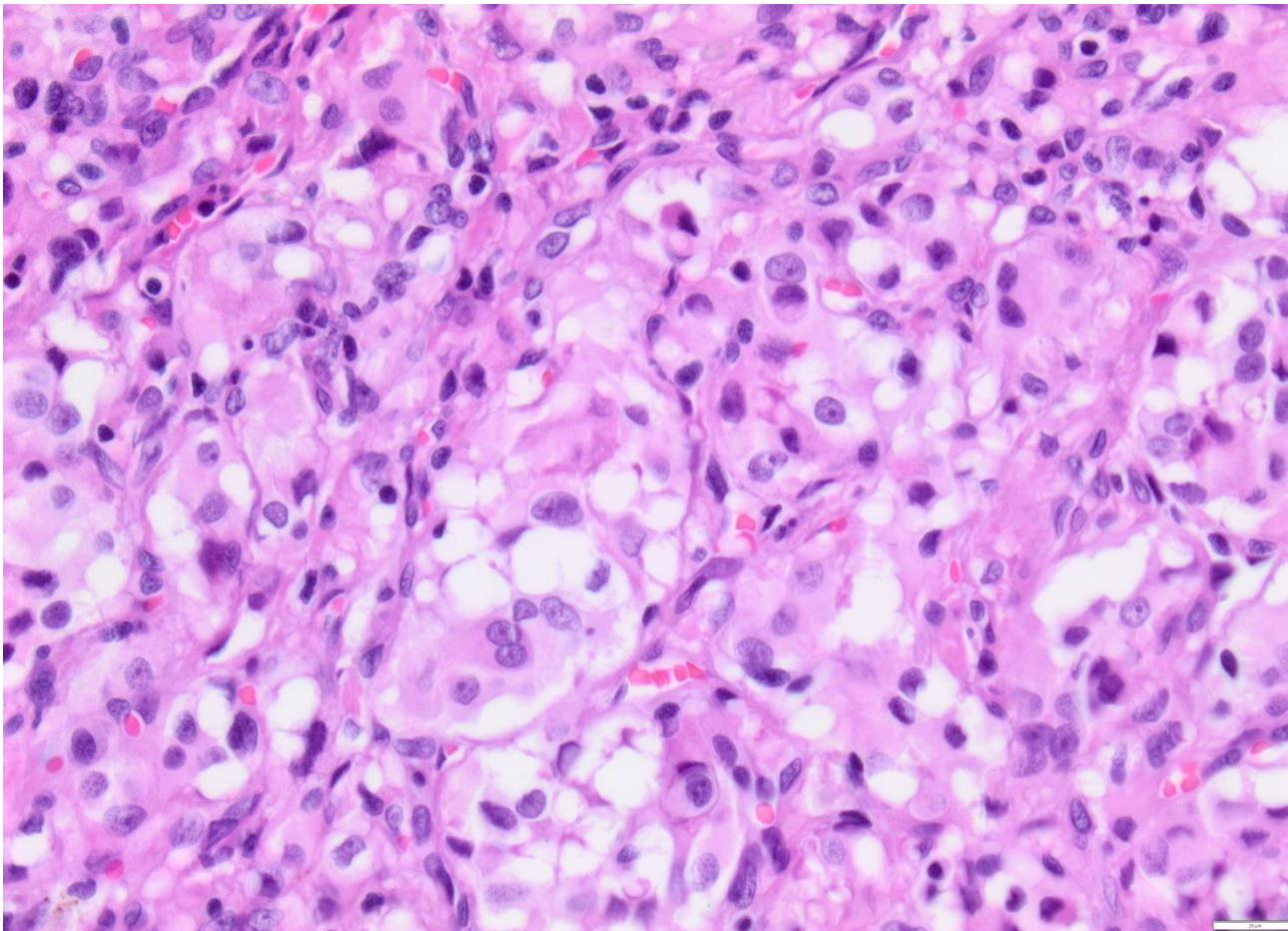

Chromogranin



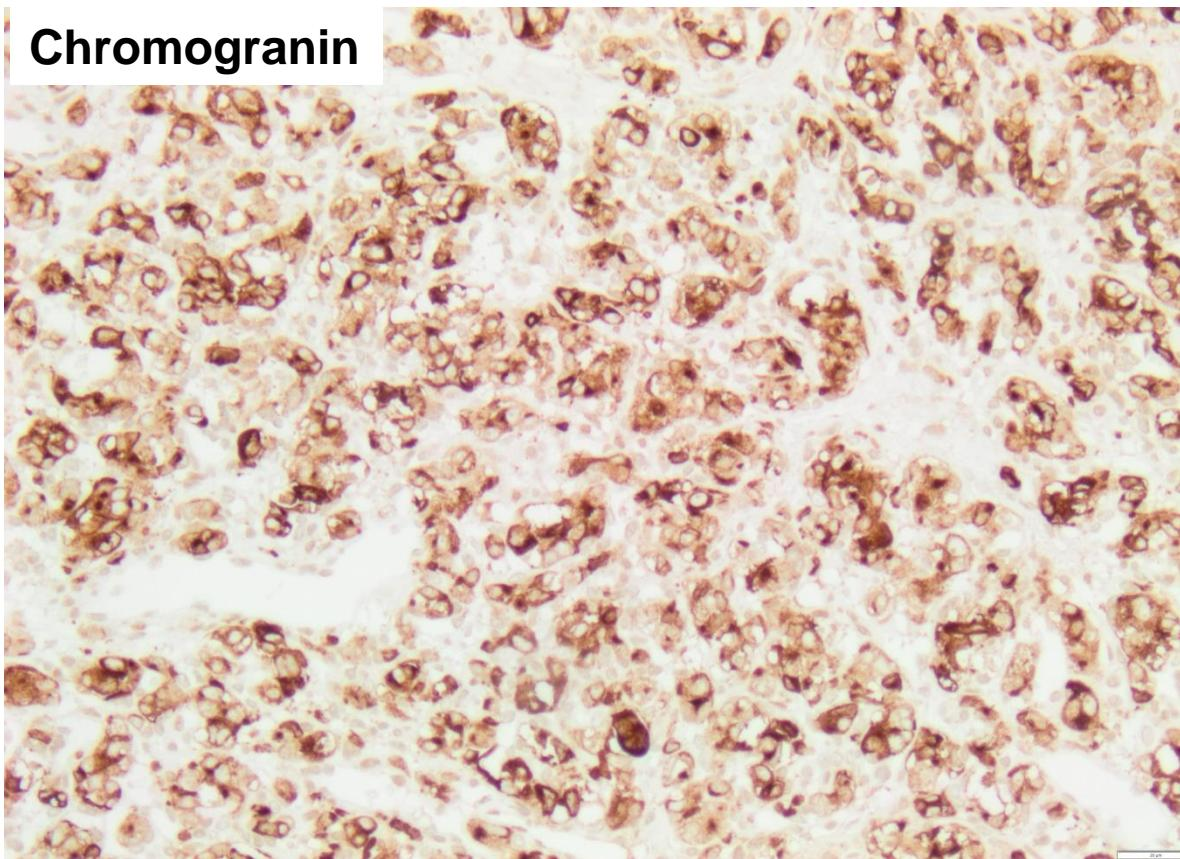

PAX8



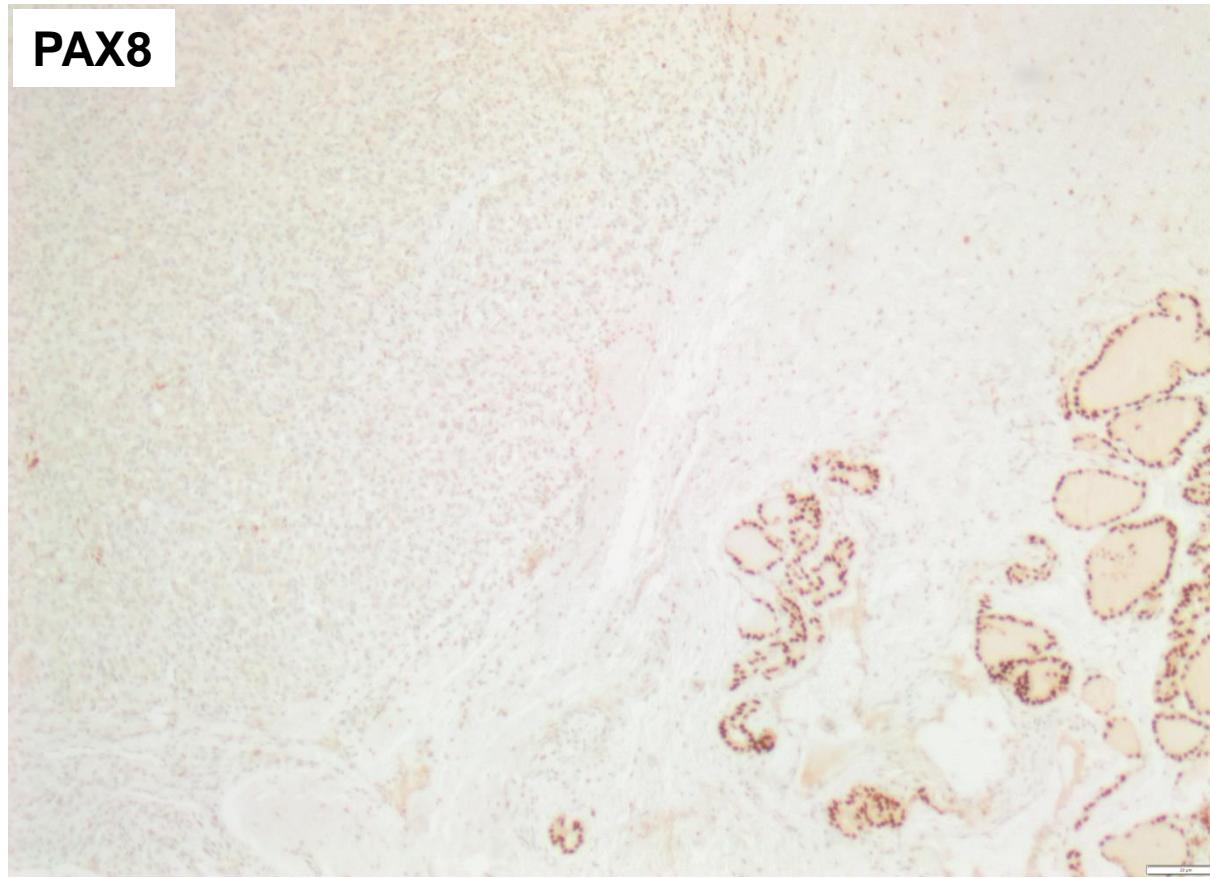

Kasuistik 04-21

Weitere IHC

Positiv: Synaptophysin, Chromogranin,

Negativ: TTF1, PAX8, Thyreoglobulin, CEA

Kasuistik 04-21

Welche Zusatzuntersuchungen beauftragen Sie?

Welche Diagnose stellen Sie?