

Kasuistik 06-21

55-jährige Frau

Raumforderungen beide Mammae

Befund

multiple bis 1,3 cm große intramammäre Knoten

51-jährige Patientin,
Verdacht auf
Mammakarzinom beidseits

Art / Lokalisation des Untersuchungsgutes:

1. Mamma rechts 11 Uhr
2. LK Axilla rechts
3. Mamma links 11 Uhr
4. LK Axilla links

Klinische Angaben und Fragestellung:

V.a. Mamma-CA beid



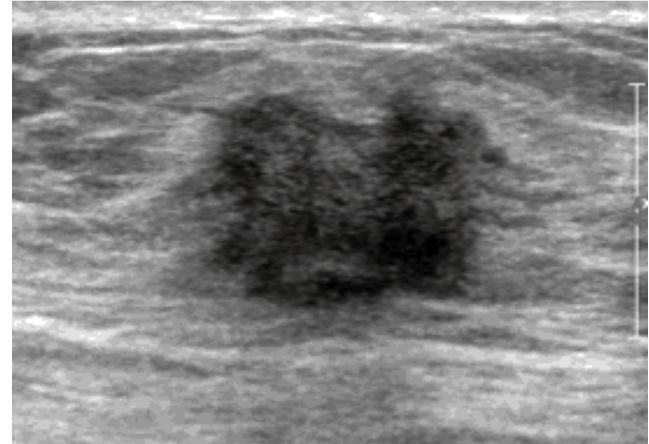

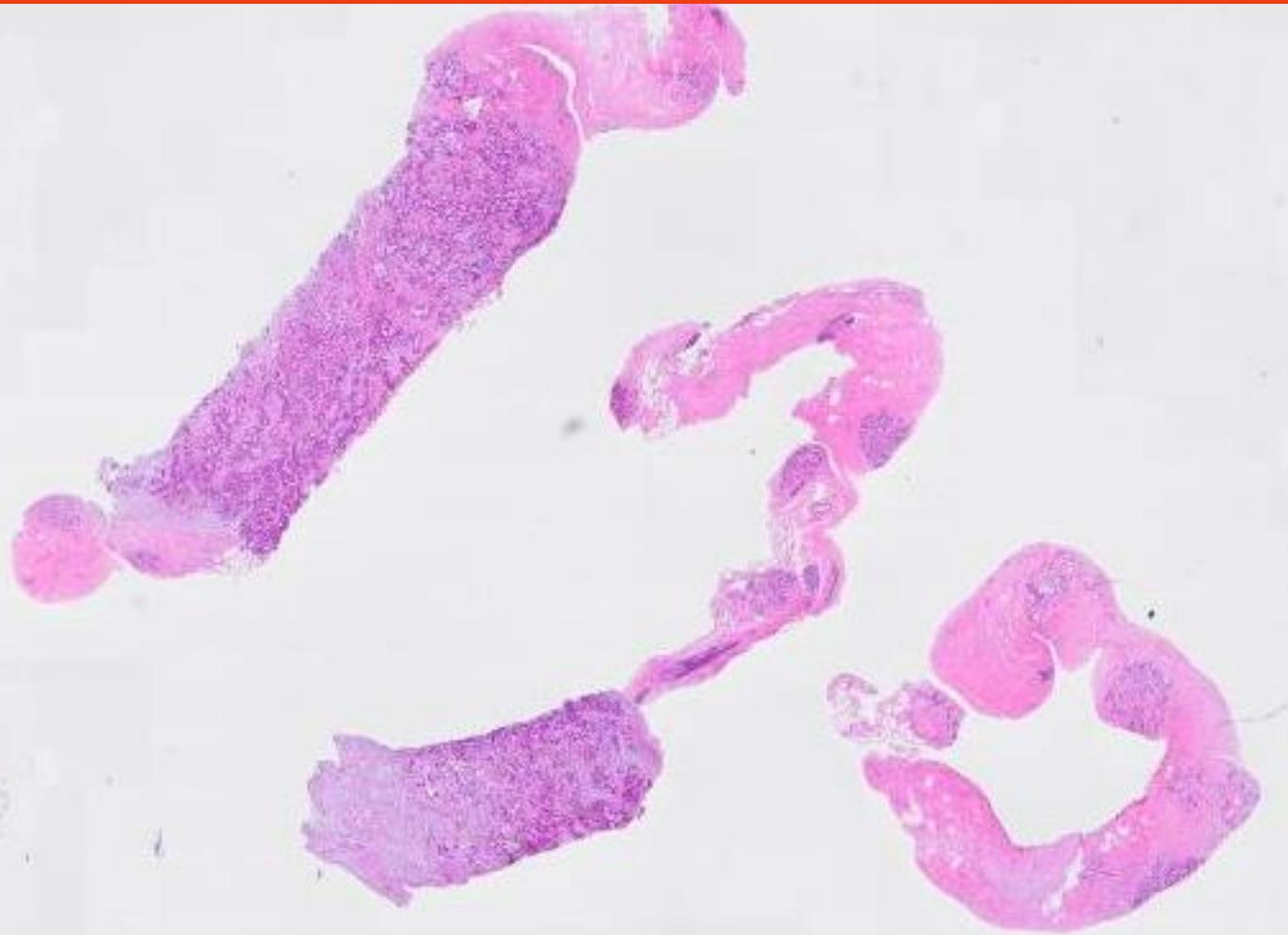

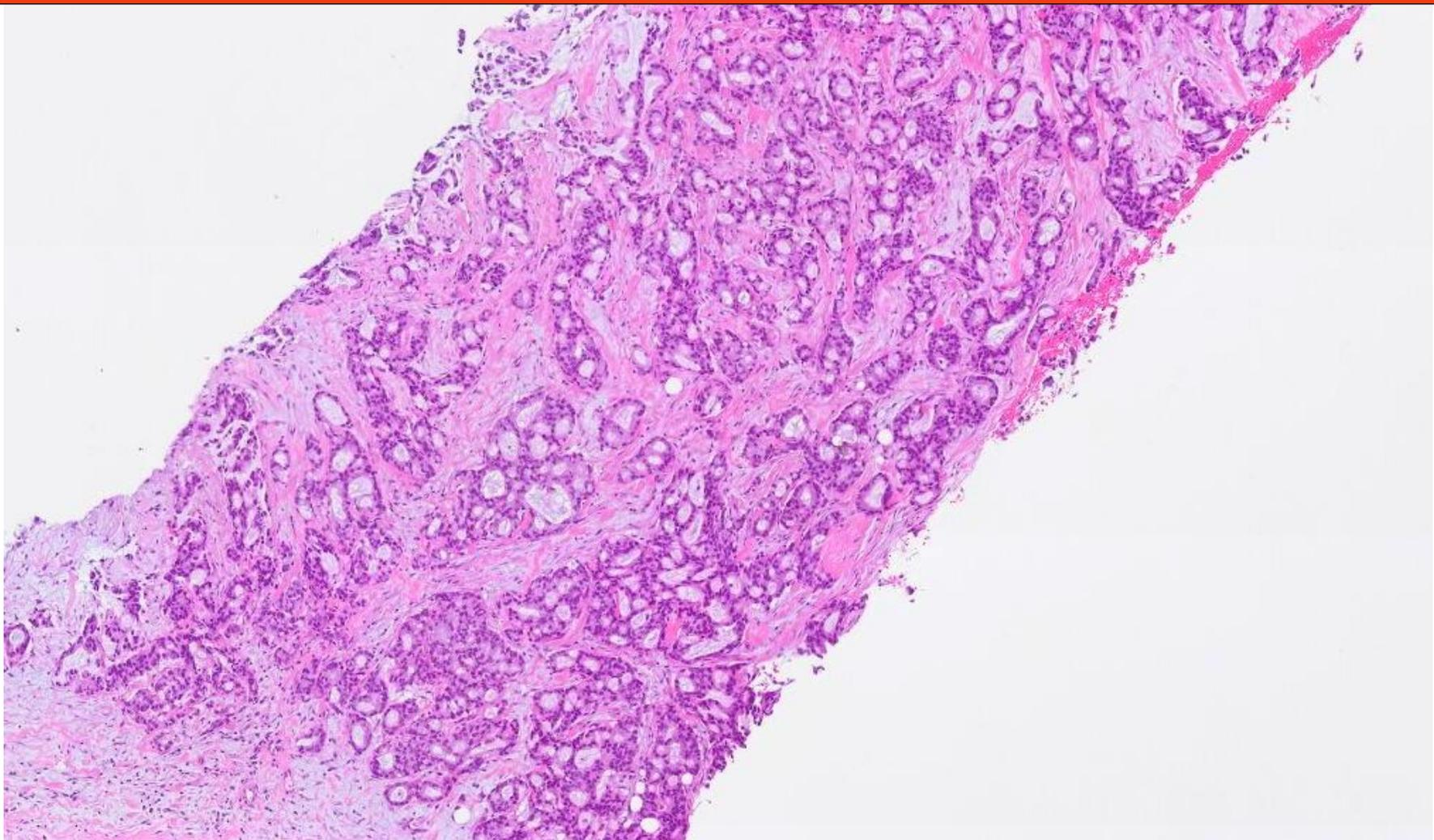

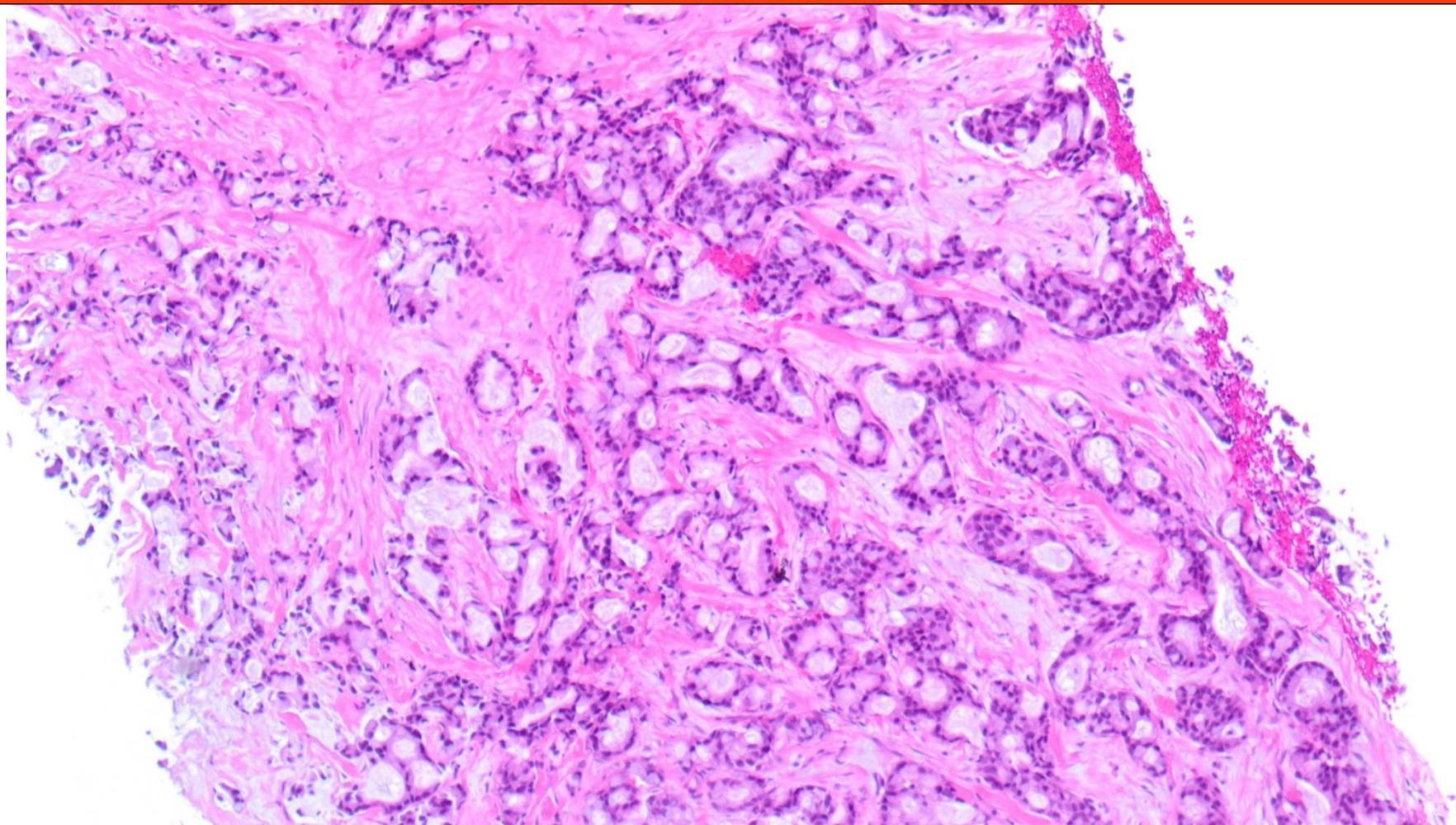

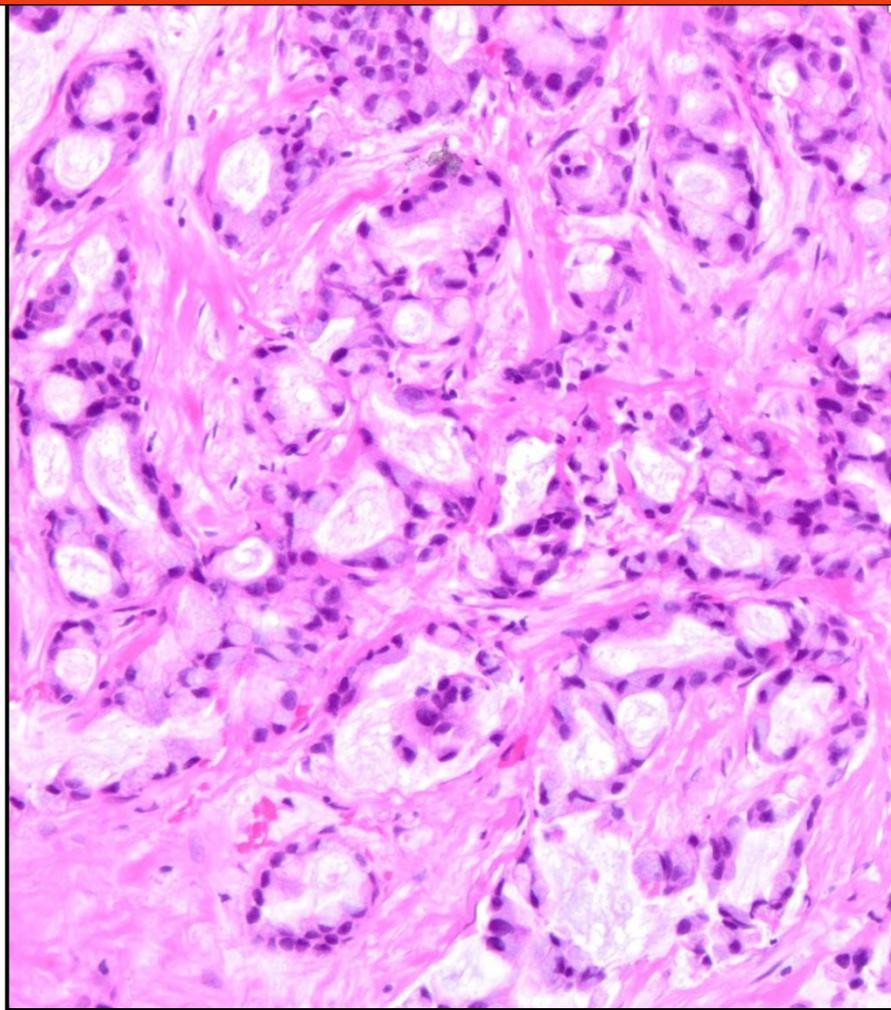

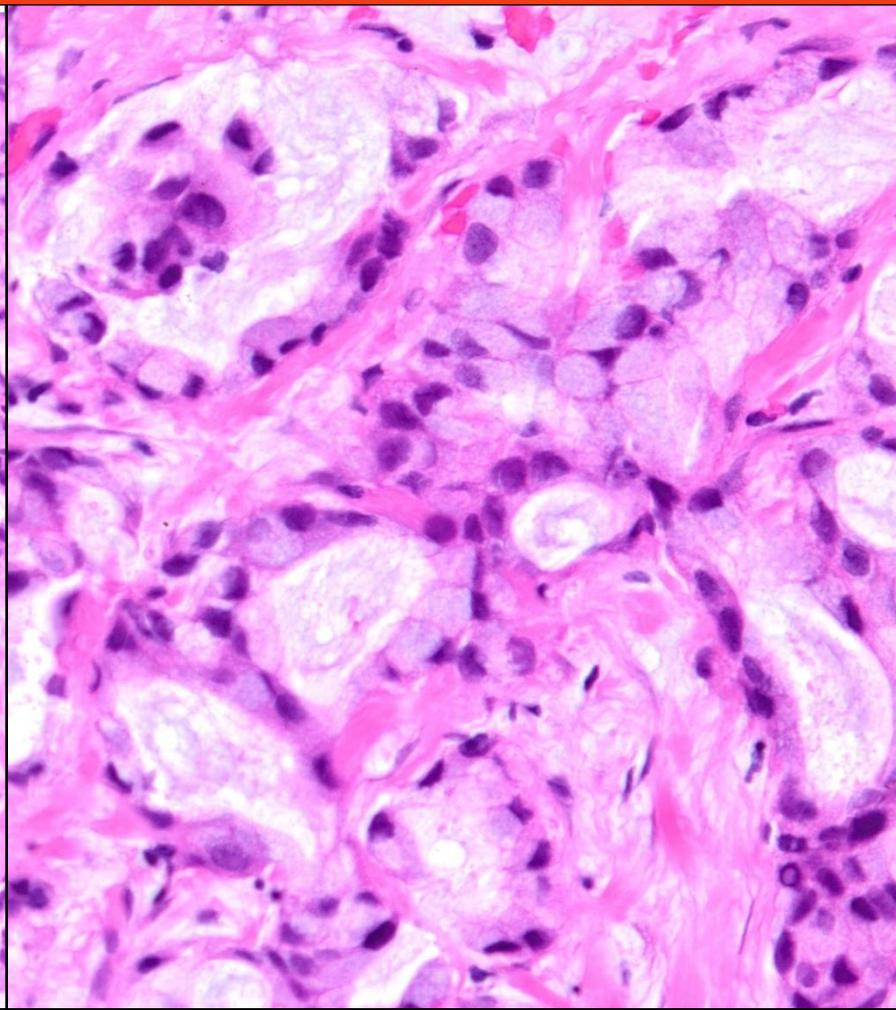

CK7



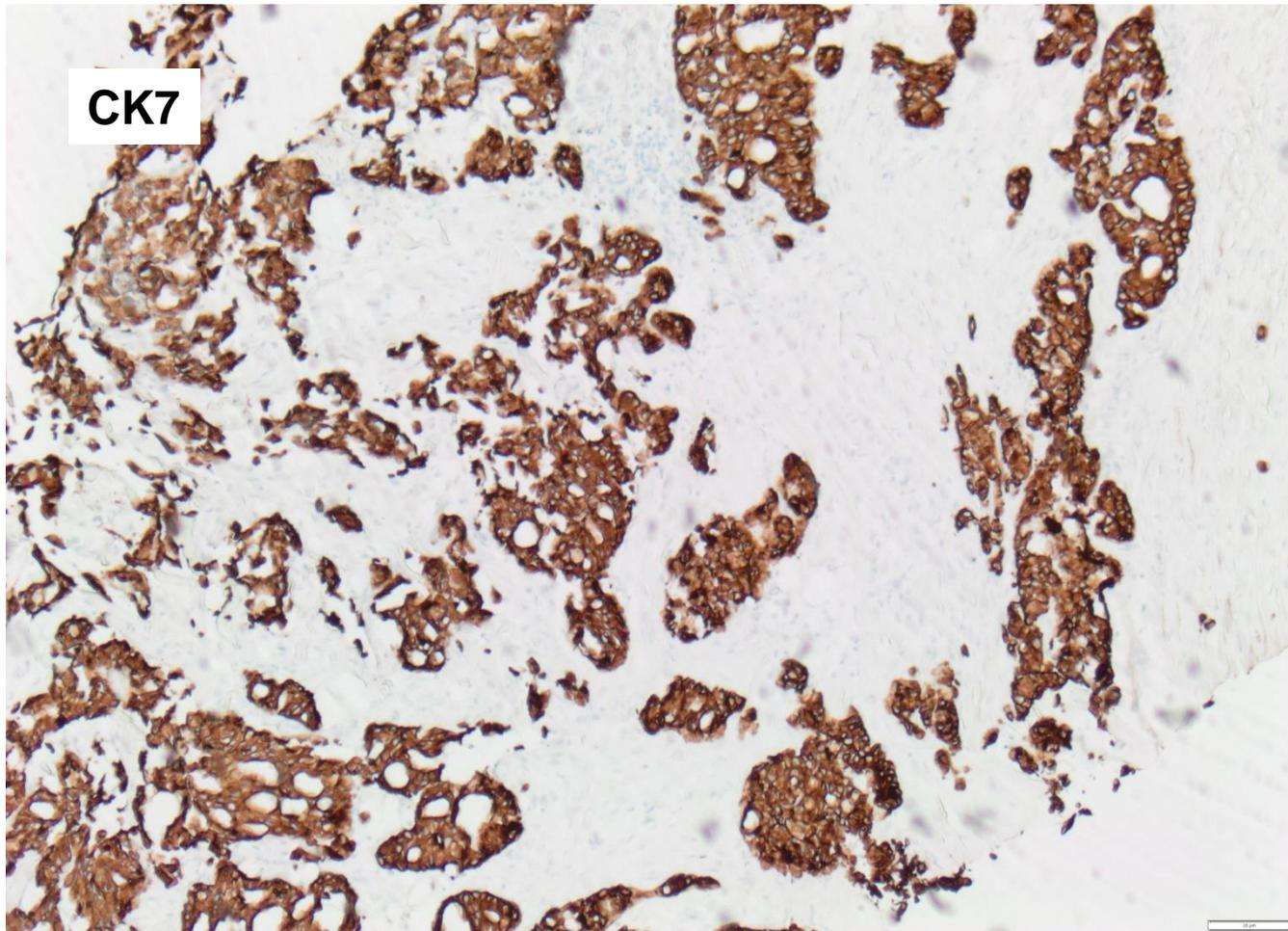

ER



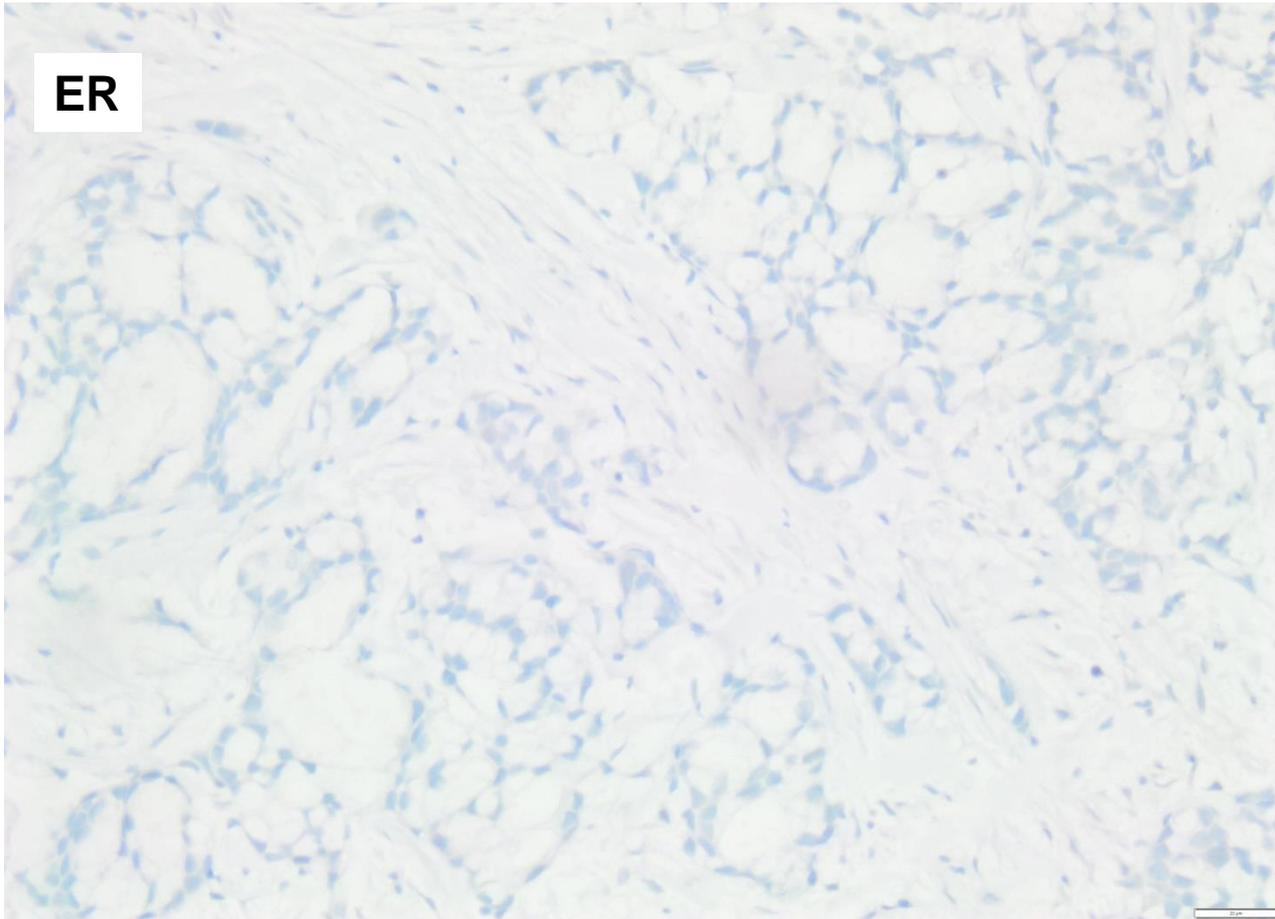

Kasuistik 06-21

IHC

Positiv: CK7

Negativ: CK20, SATB2, CDX2, GATA3, HER2, p40, CK5/14, CD117, ER, PR

Kasuistik 06-21

Welche Zusatzuntersuchungen beauftragen Sie?

Welche Diagnose stellen Sie?