

## Kasuistik 07-21

51-jährige Frau

Raumforderung präsakral unter Einbeziehung der Neuroforamina

8 cm maximaler Durchmesser, scharf berandet

V.a. Neurofibrom/Schwannom

Chirurgische Biopsie

# Kasuistik 07-21











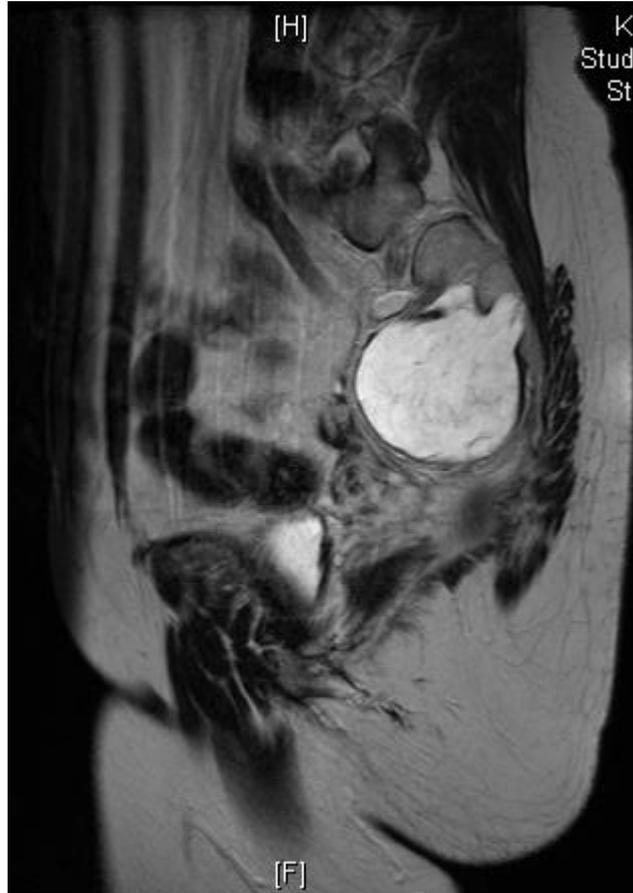

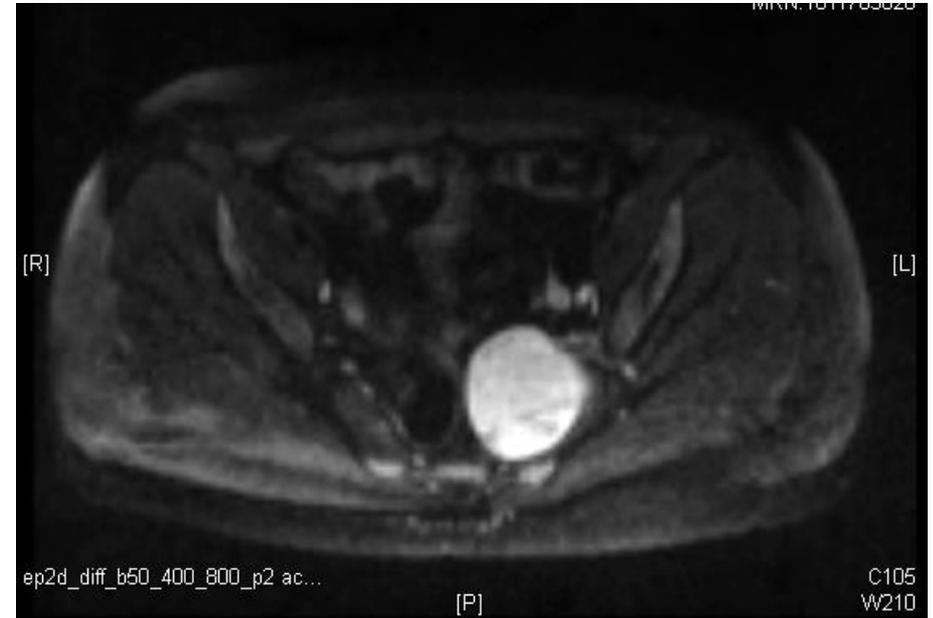

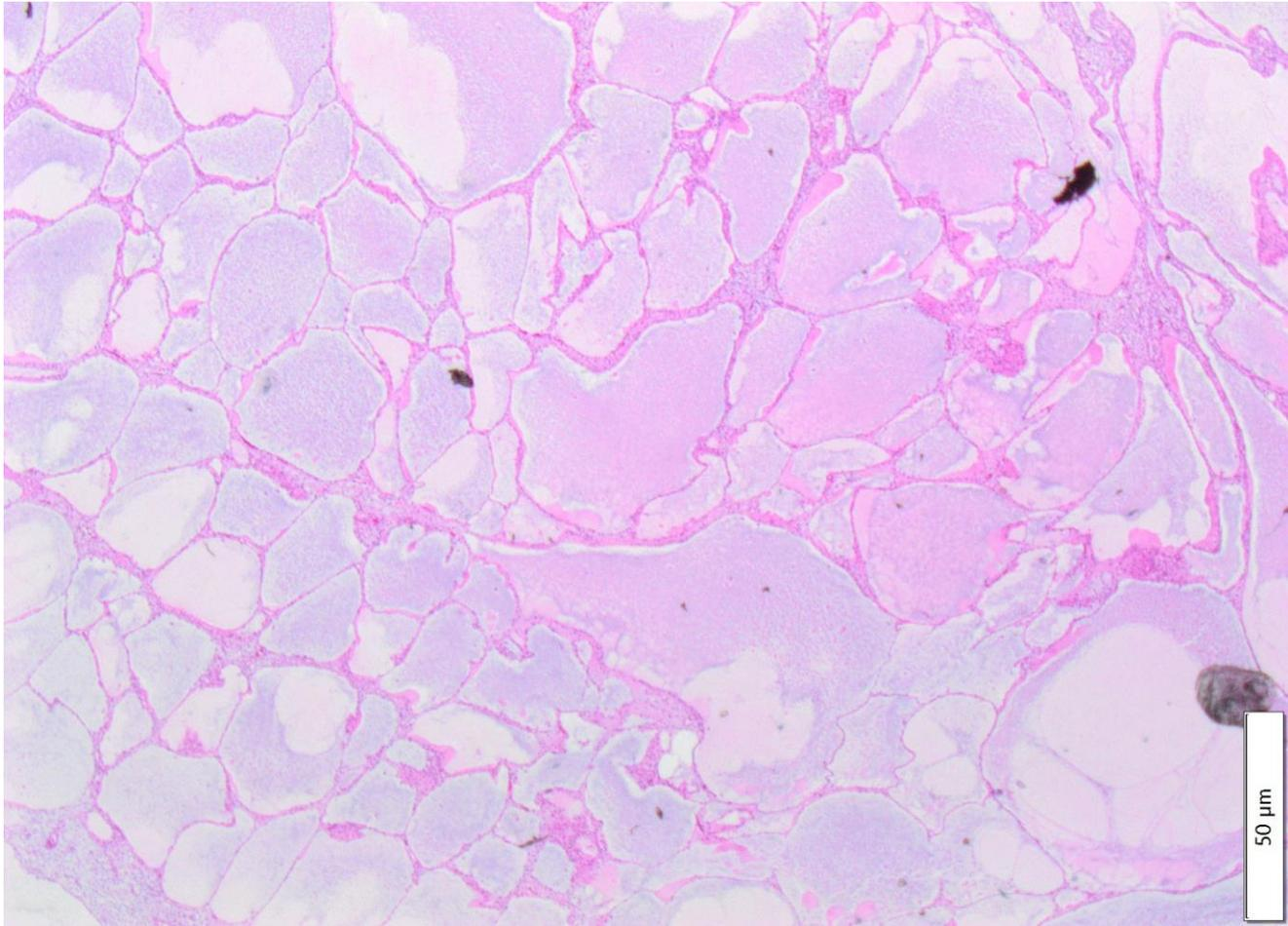

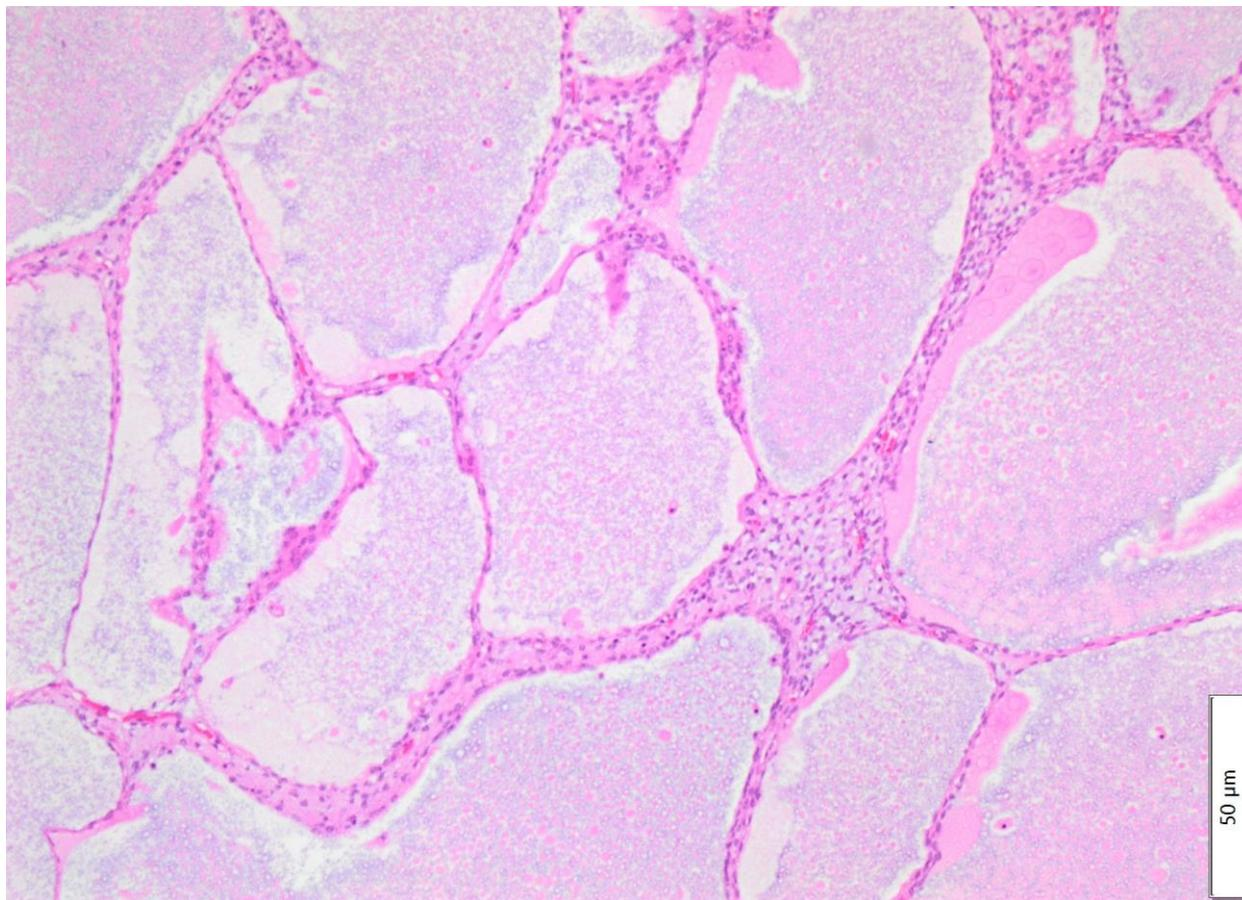

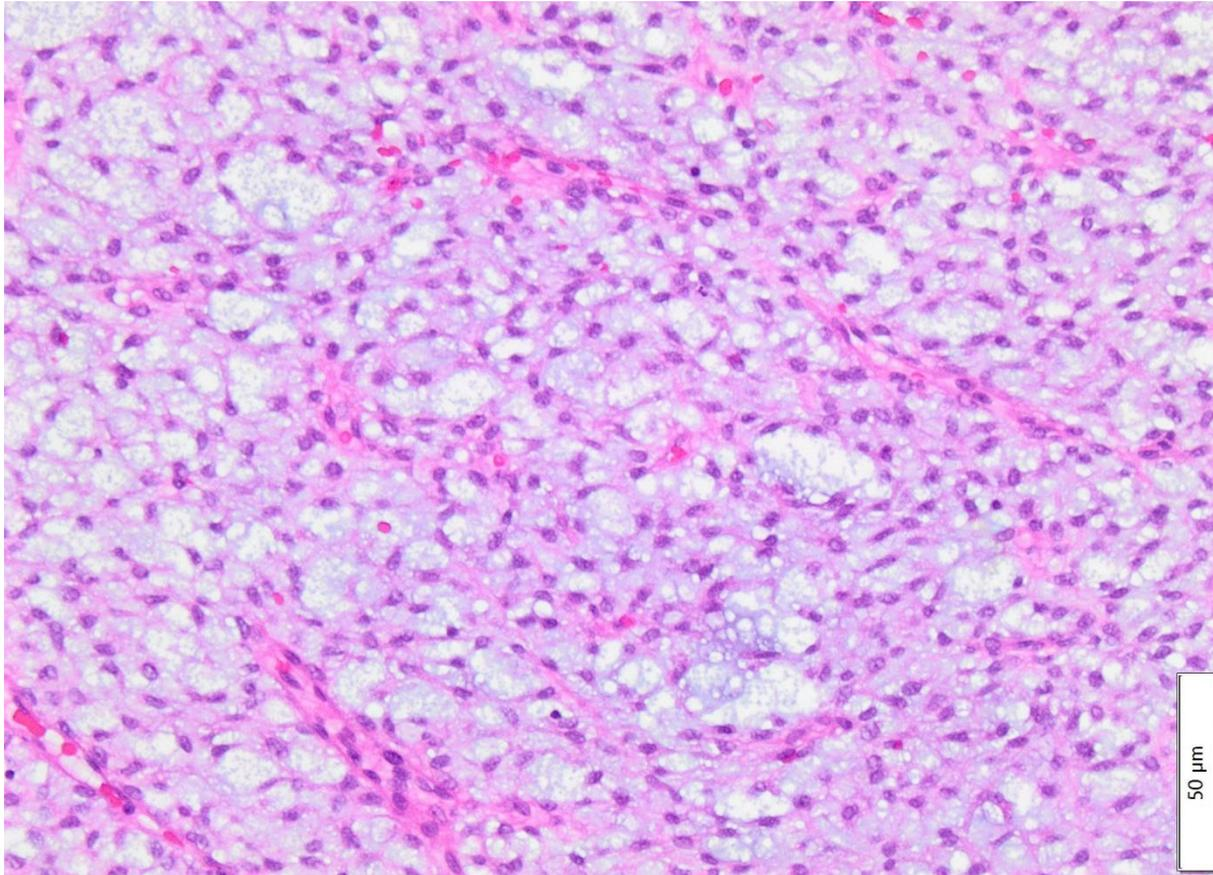

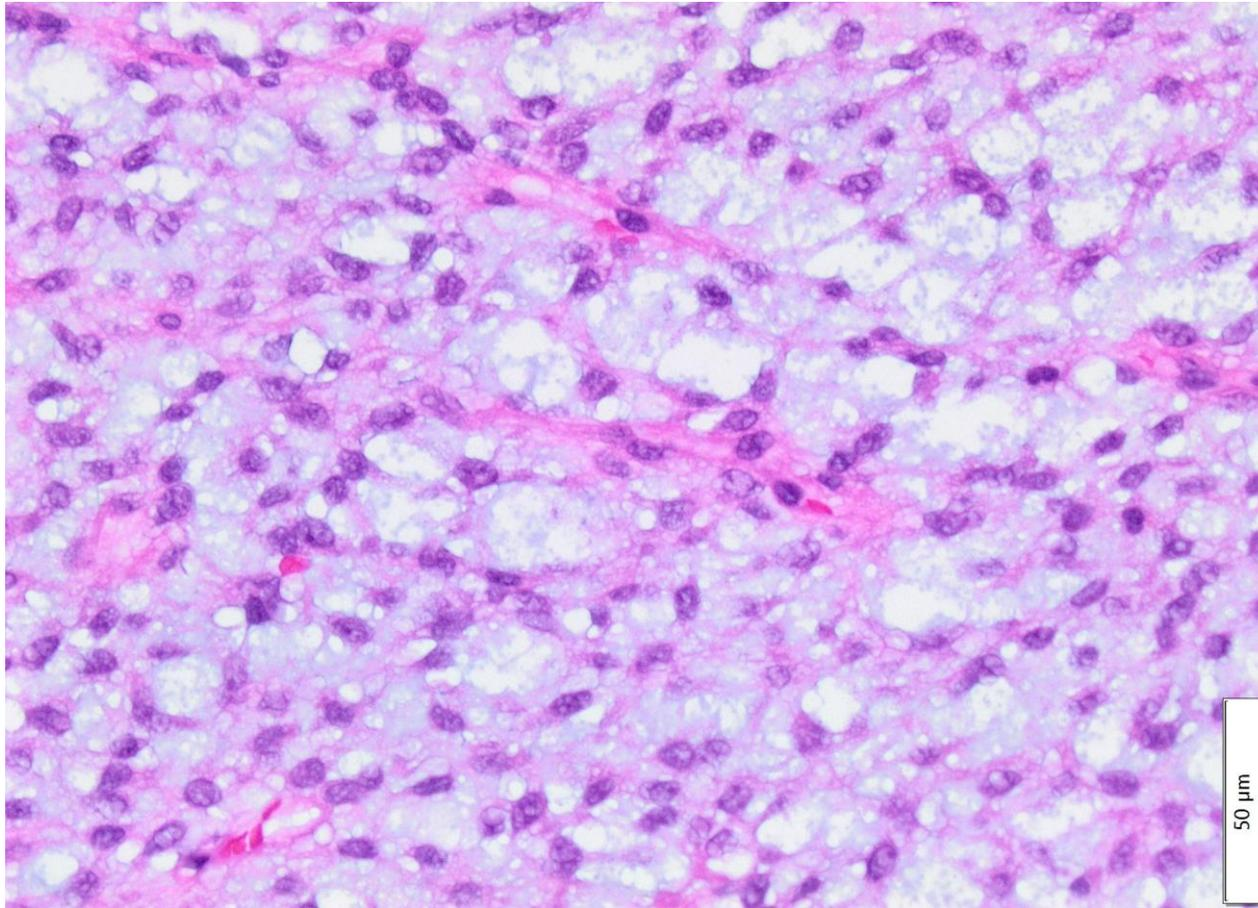

## Kasuistik 07-21

Welche Zusatzuntersuchungen beauftragen Sie?

Welche Diagnose stellen Sie?