

## Kasuistik 09-21

22-jähriger Mann

Schwellung linker  
distaler Oberschenkel

Befund

8 cm unscharf demarkierte  
Tumormasse



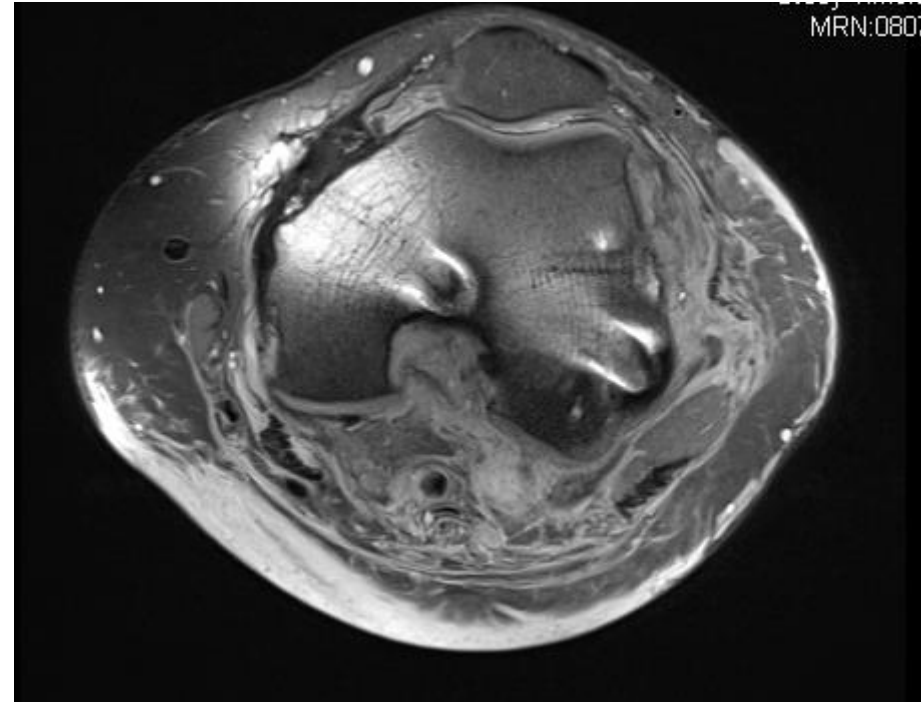

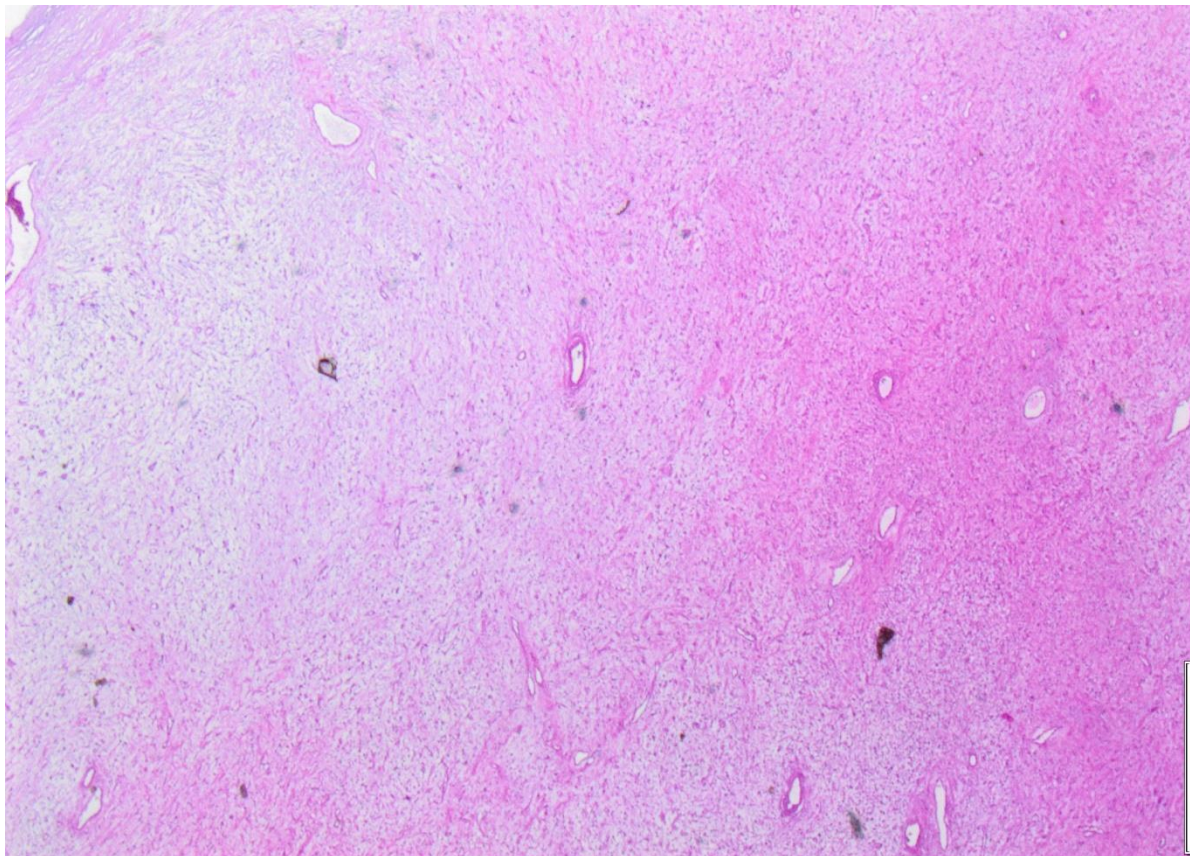

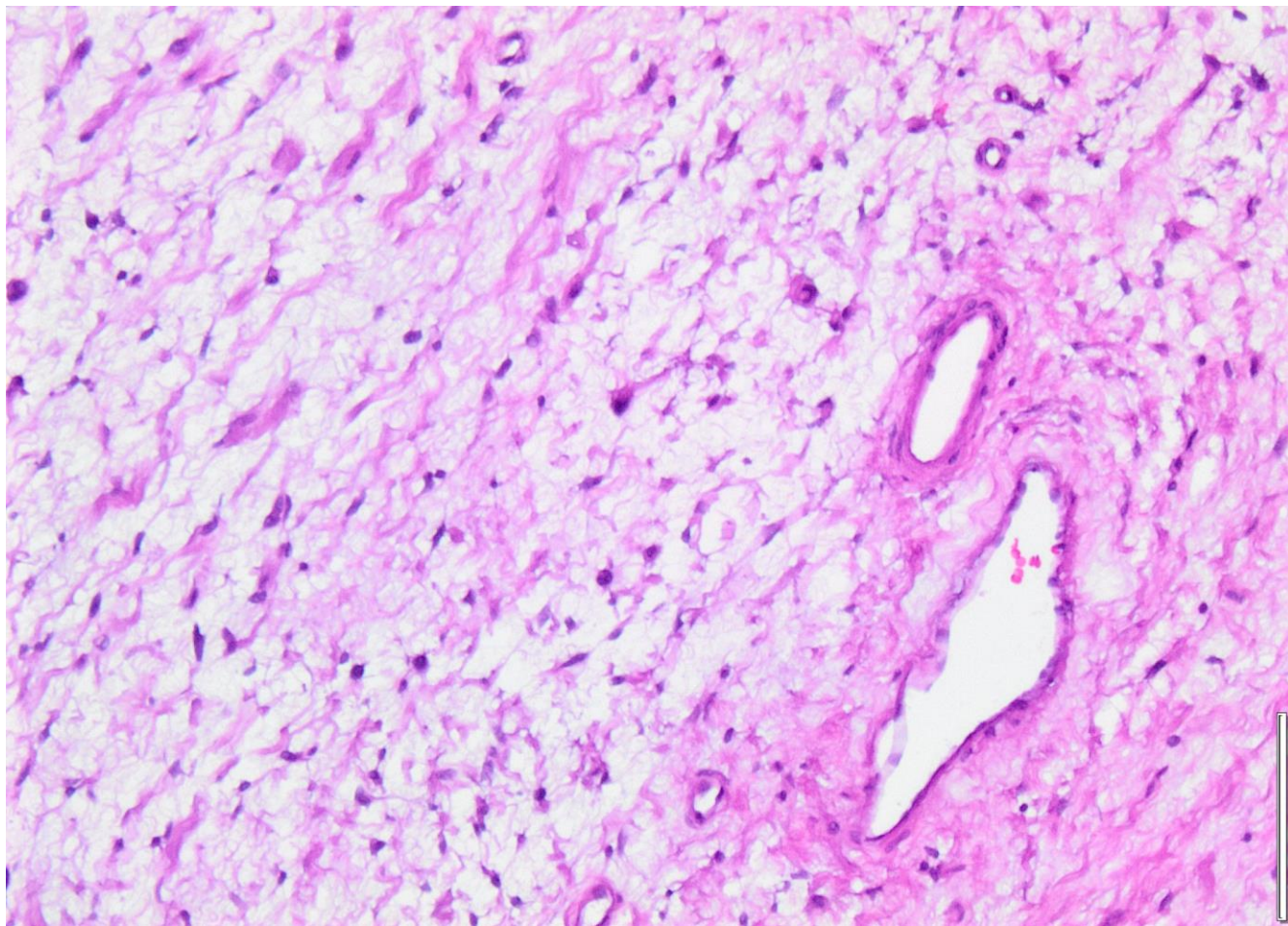

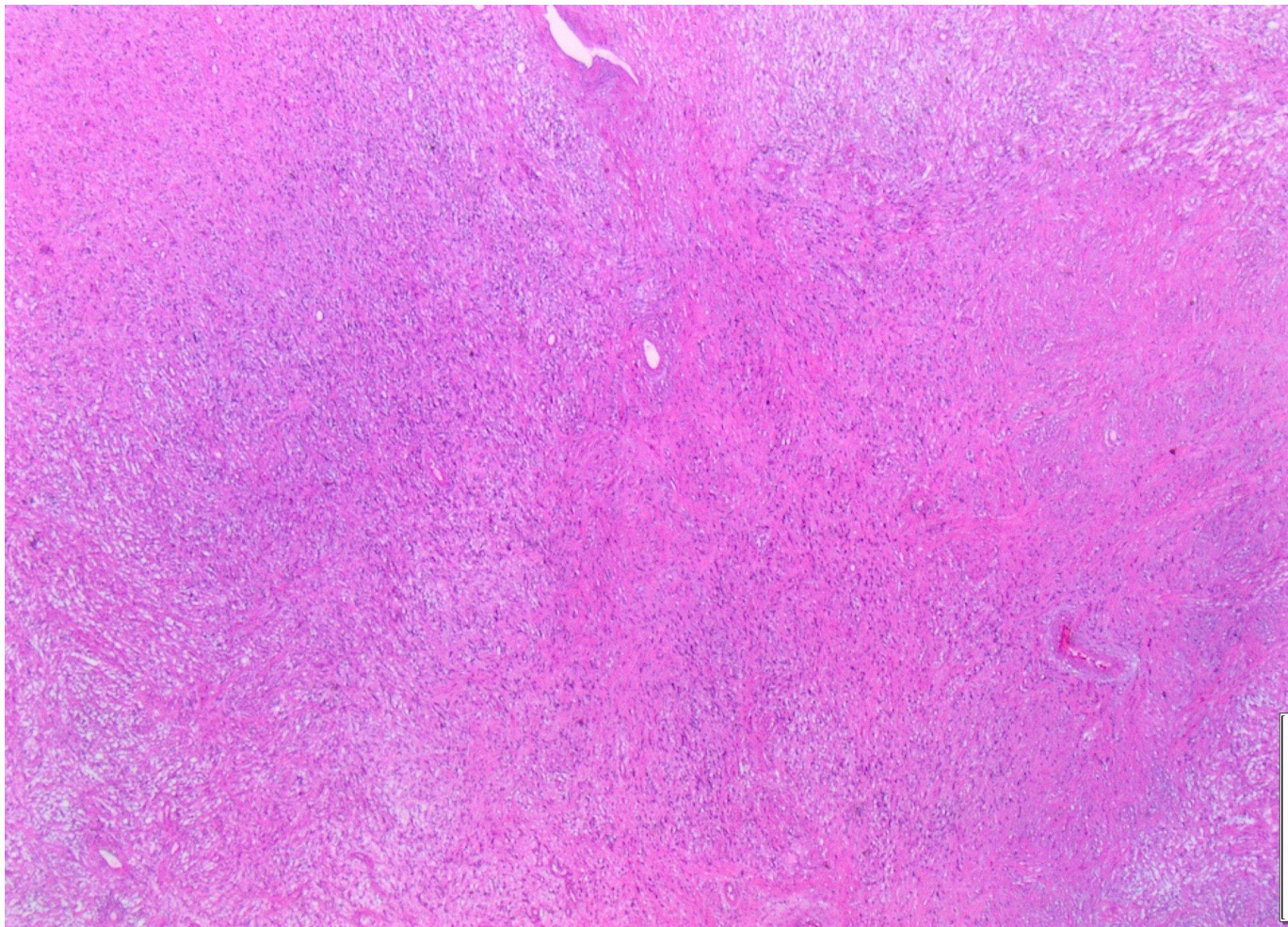

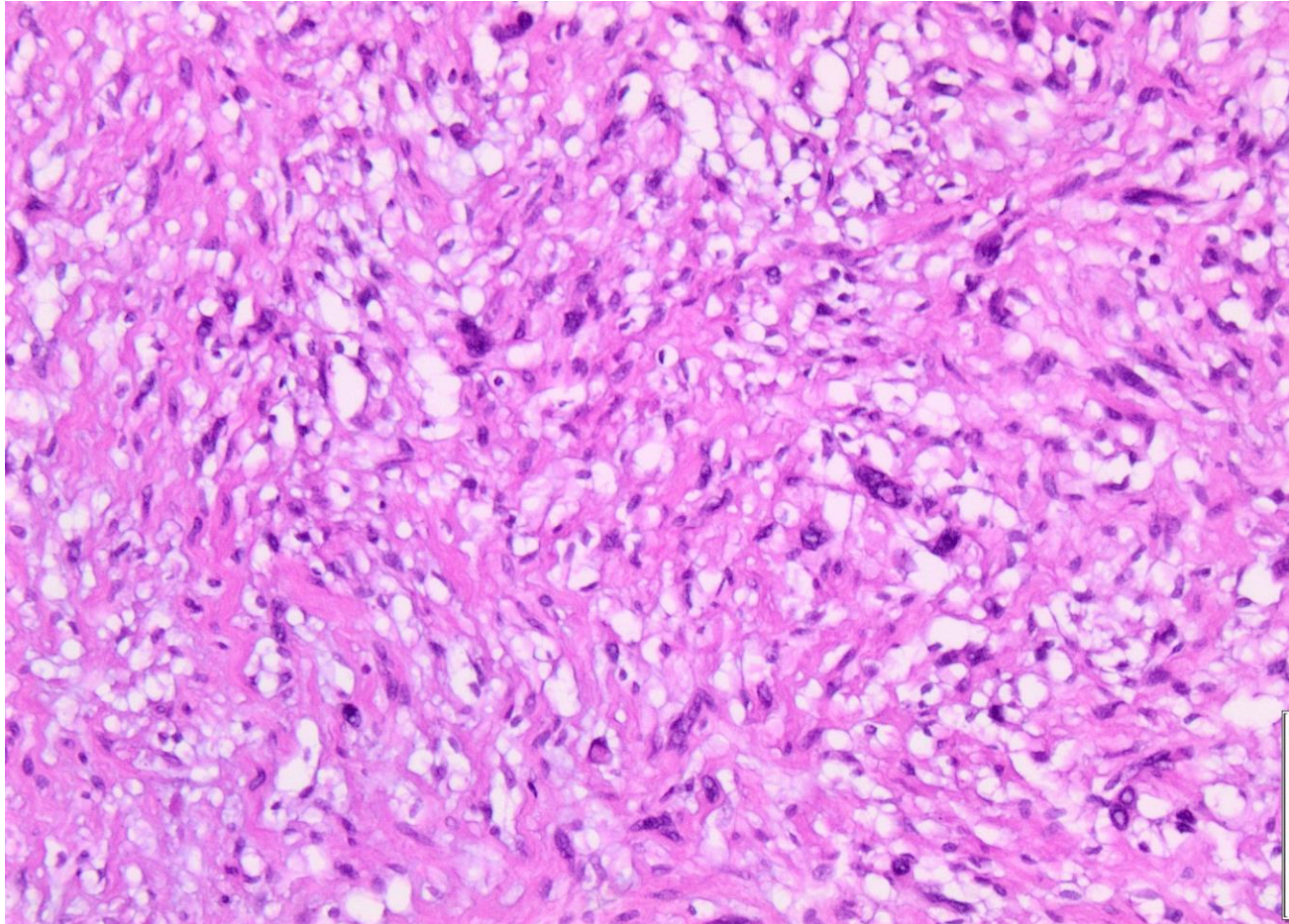

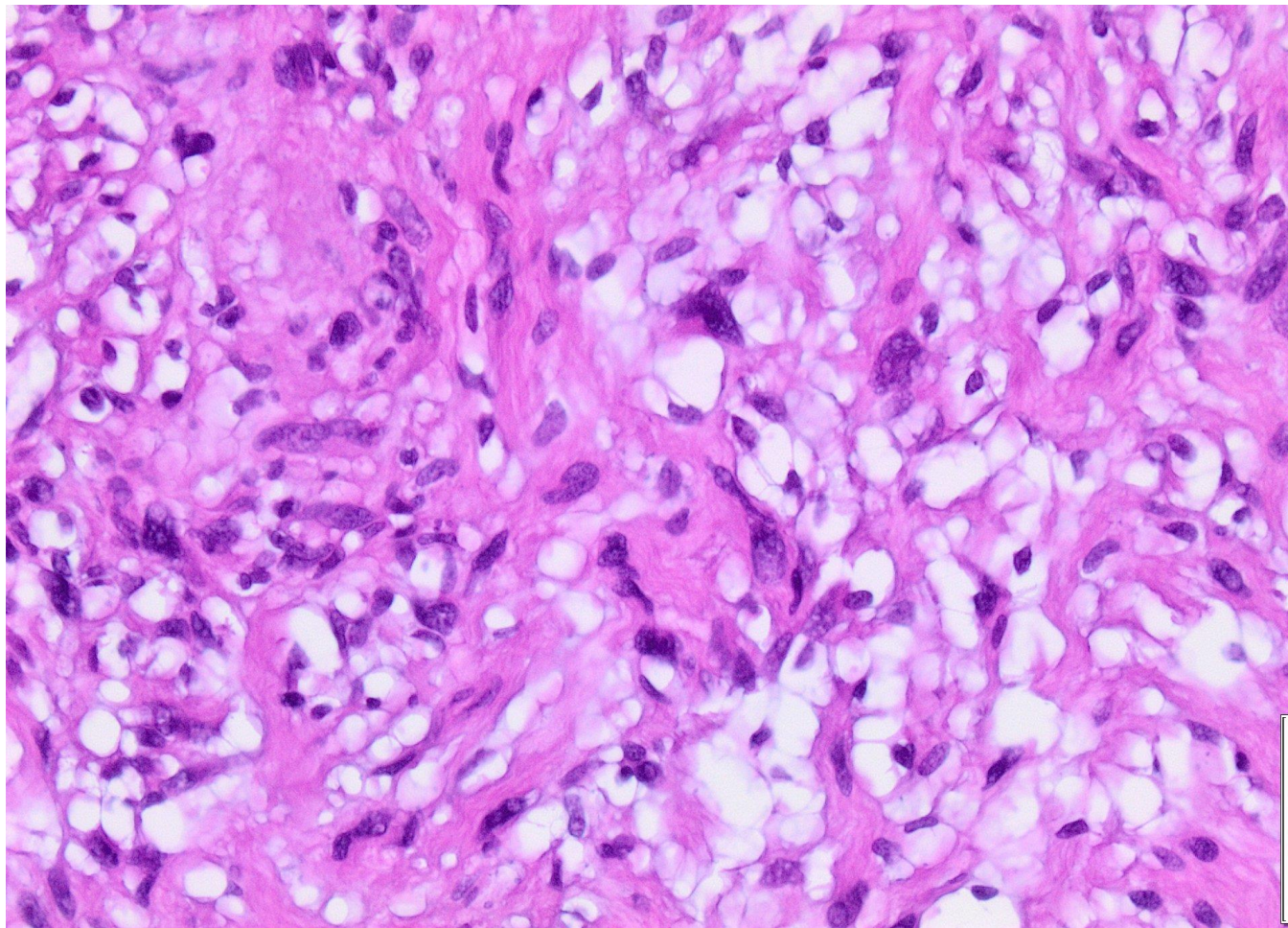

# Kasuistik 09-21

IHC

Positiv: S100



## Kasuistik 09-21

Welche Zusatzuntersuchungen beauftragen Sie?

Welche Diagnose stellen Sie?