

Kasuistik 11-21

59-jährige Frau

Raumforderung linker OS

intramuskulär

Befund

4,5 cm unscharf demarkierte

Läsion



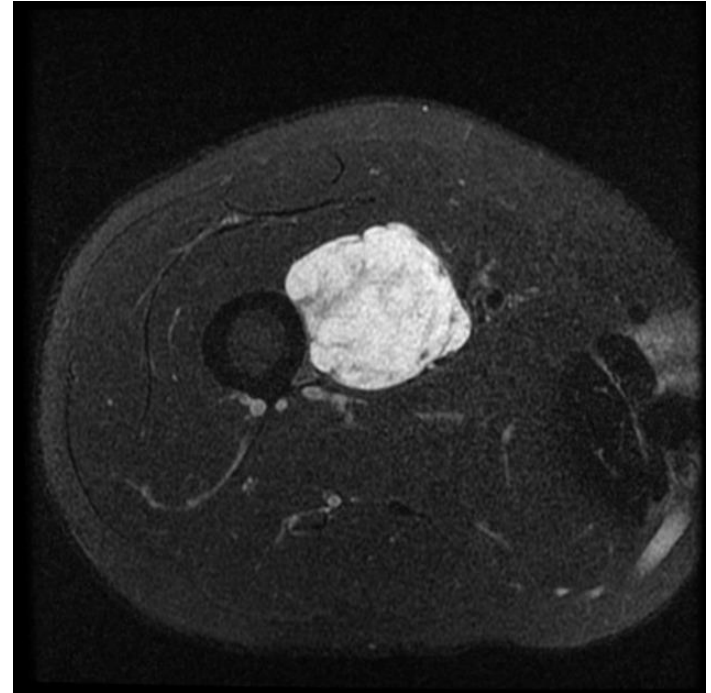

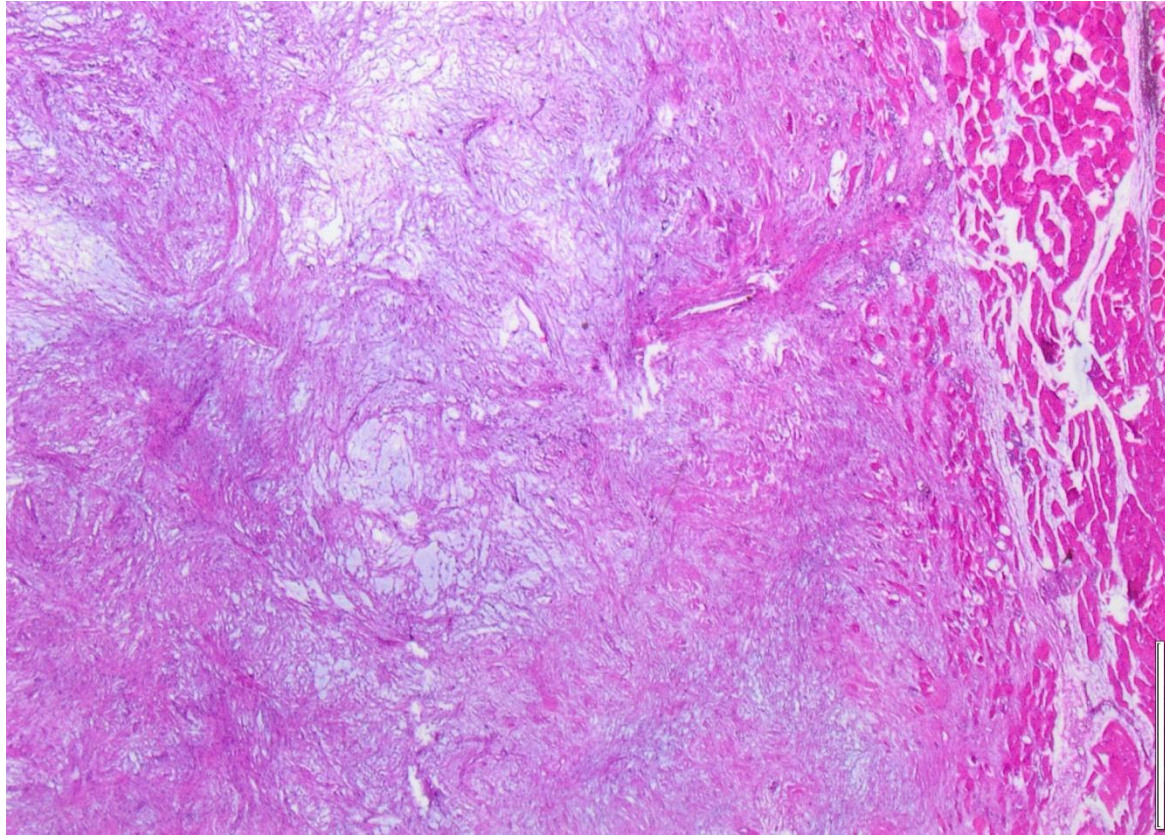

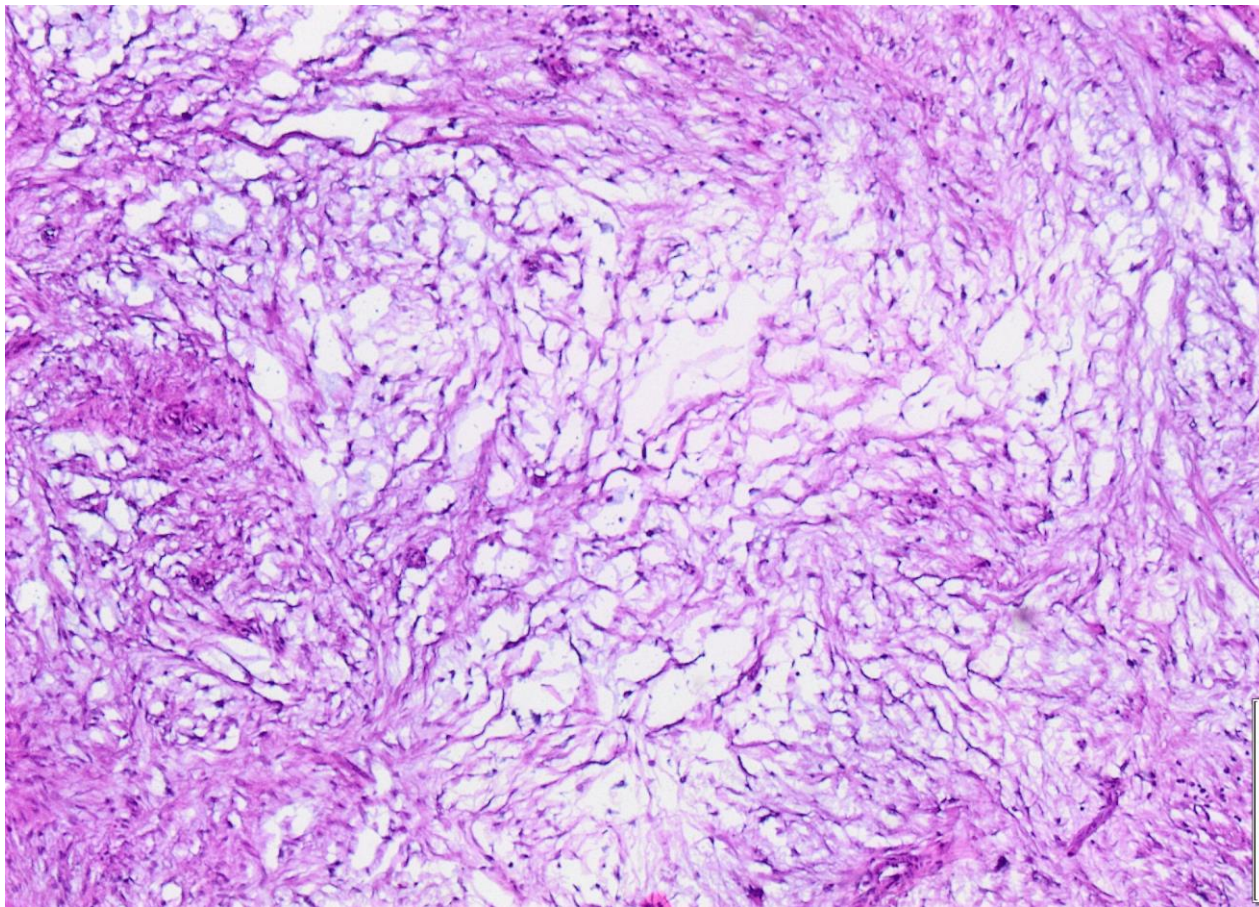

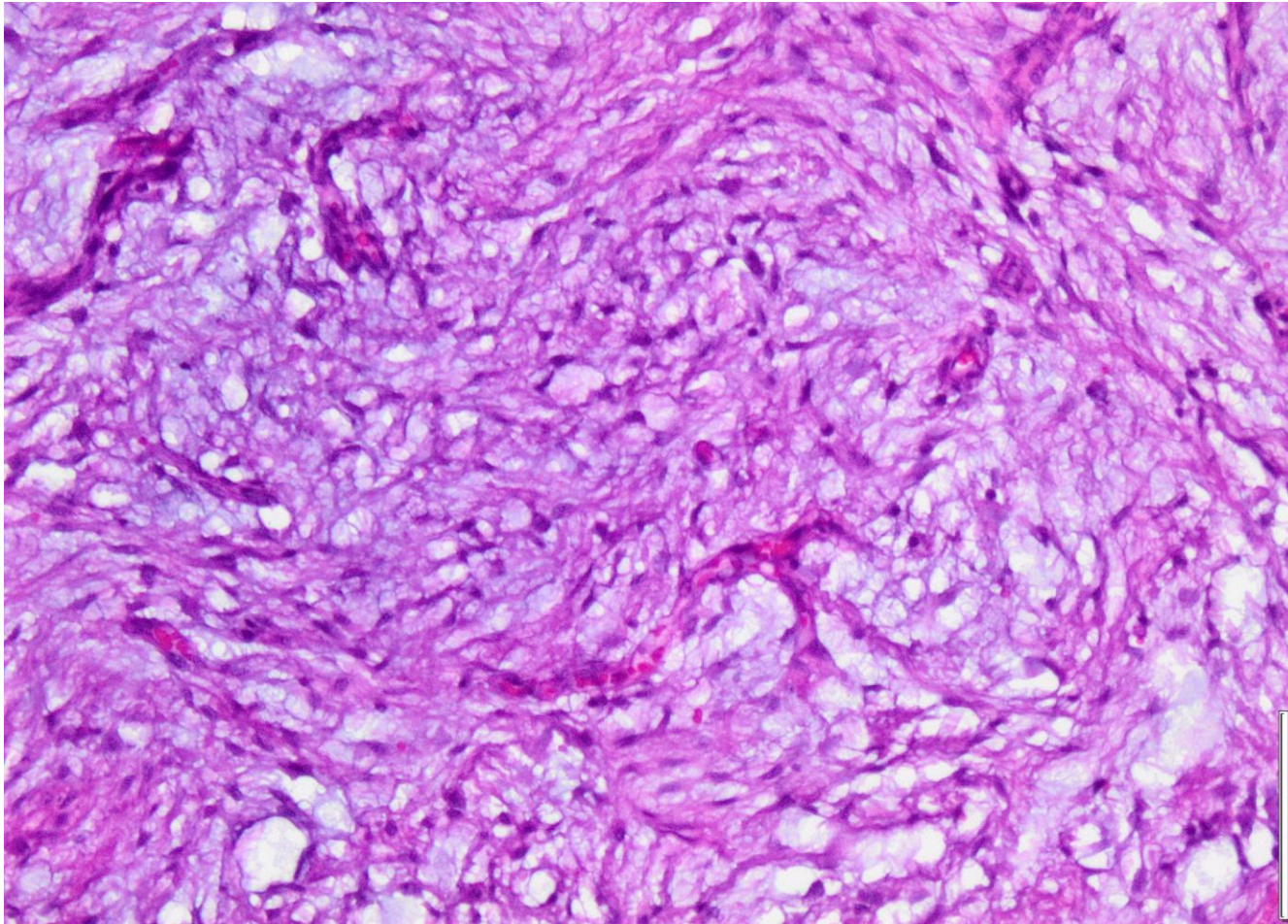

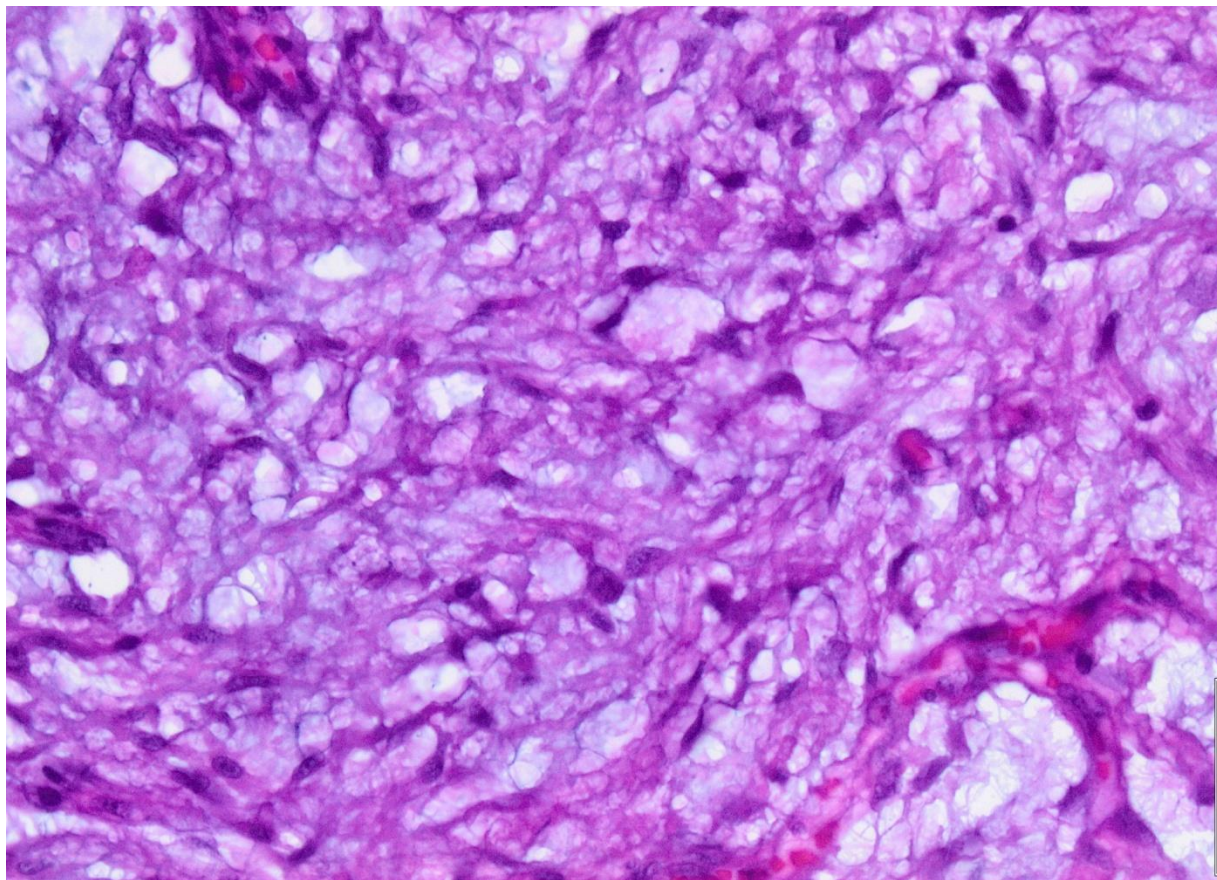

CD34



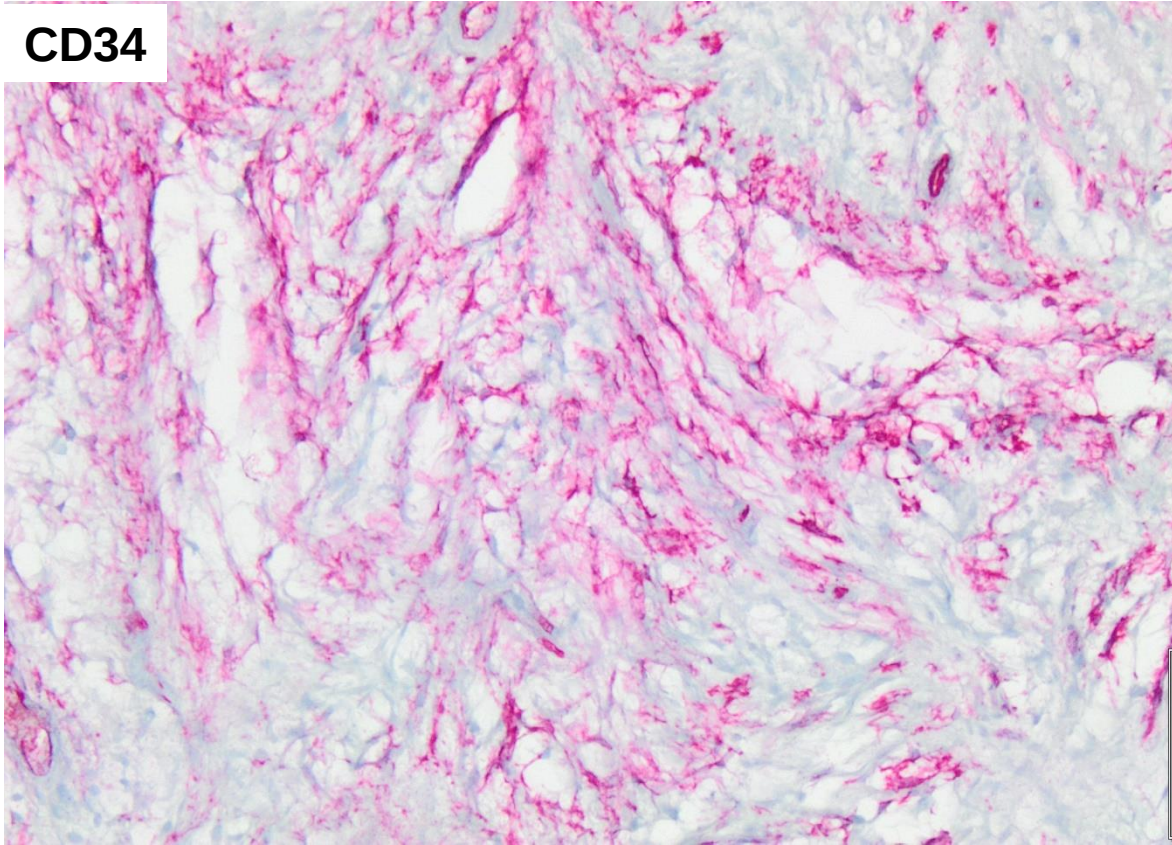

Ki67



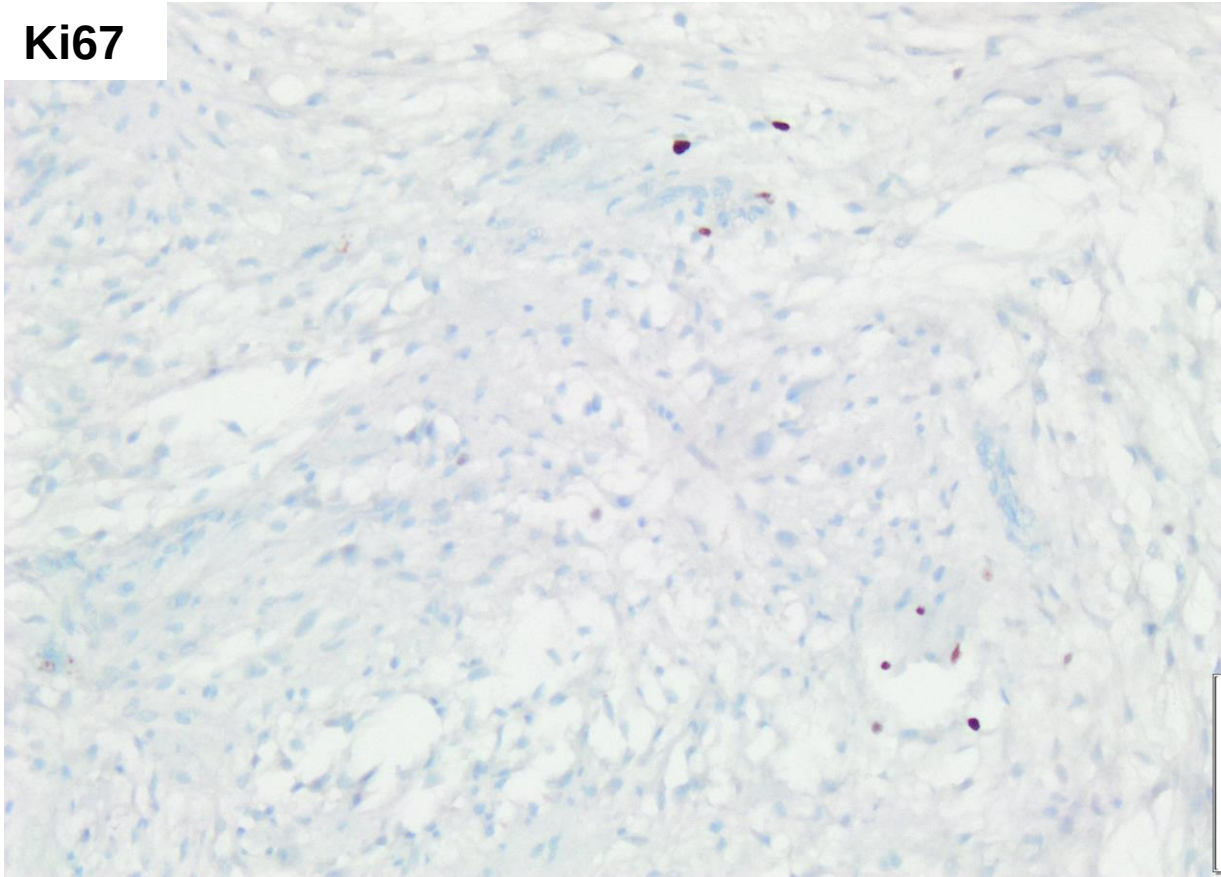

Kasuistik 11-21

IHC

Positiv: CD34

Negativ: S100, MUC4, sm-Aktin

Kasuistik 11-21

Welche Zusatzuntersuchungen beauftragen Sie?

Welche Diagnose stellen Sie?