## Kasuistik 12-21

67-jähriger Mann
Raumforderung rechter
Lungenunterlappen

Befund

12 cm unscharf demarkierte

Läsion unter pleuraler Beteiligung

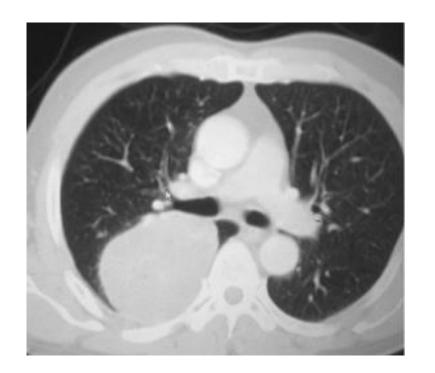

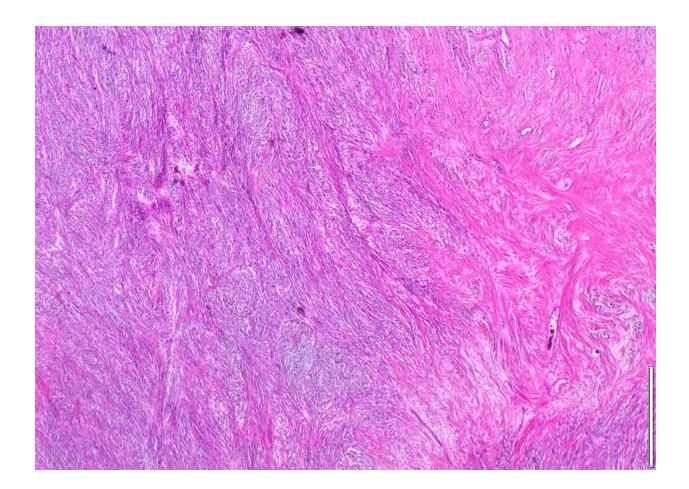

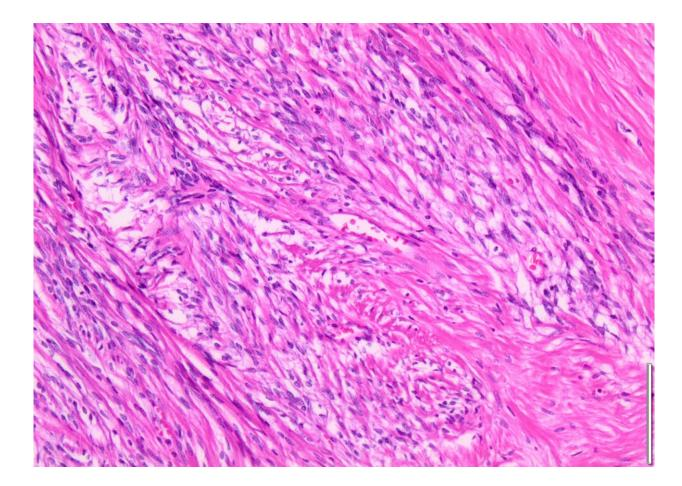

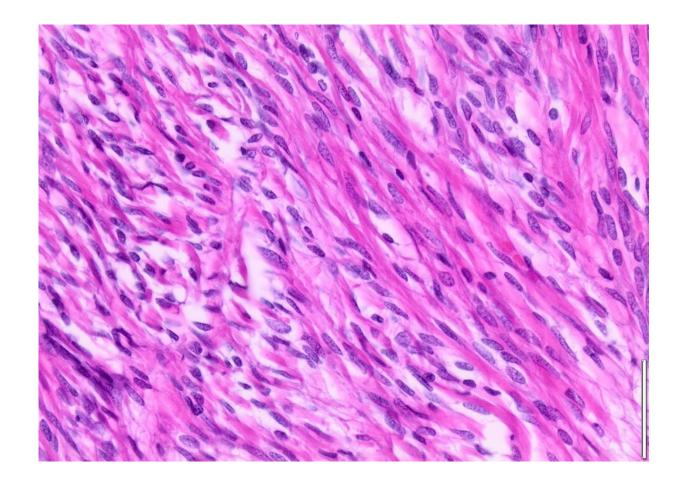

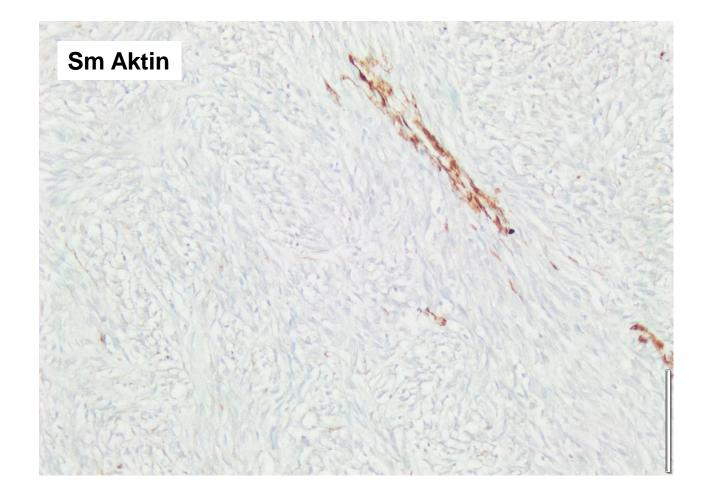

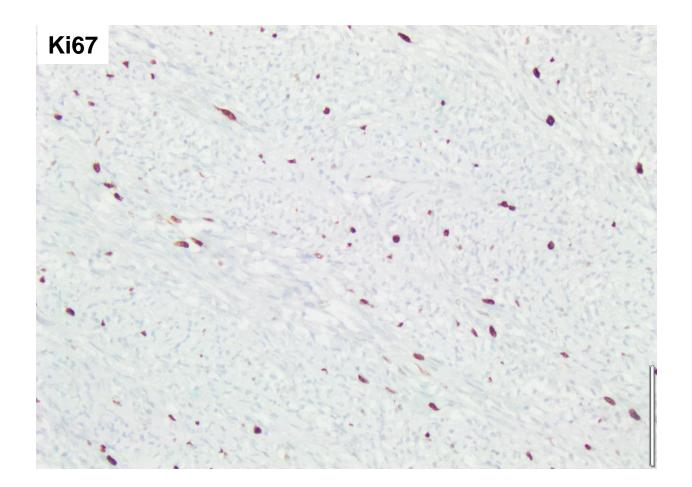

## Kasuistik 12-21

**IHC** 

Positiv:

Negativ: S100, sm-Aktin

## Kasuistik 12-21

Welche Zusatzuntersuchungen beauftragen Sie?

Welche Diagnose stellen Sie?