

Kasuistik 14-21

28-jährige Frau

Osteosarkom Oberarm

Resektion

Tumorfreiheit Armplexus?

Befund

Intraoperative SS-Untersuchung
des Absetzungsrandes











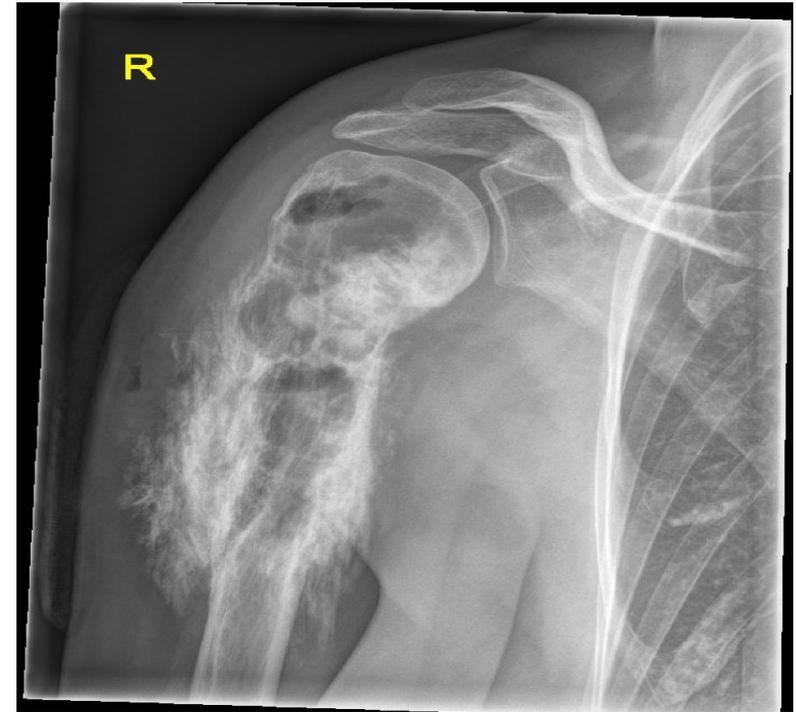

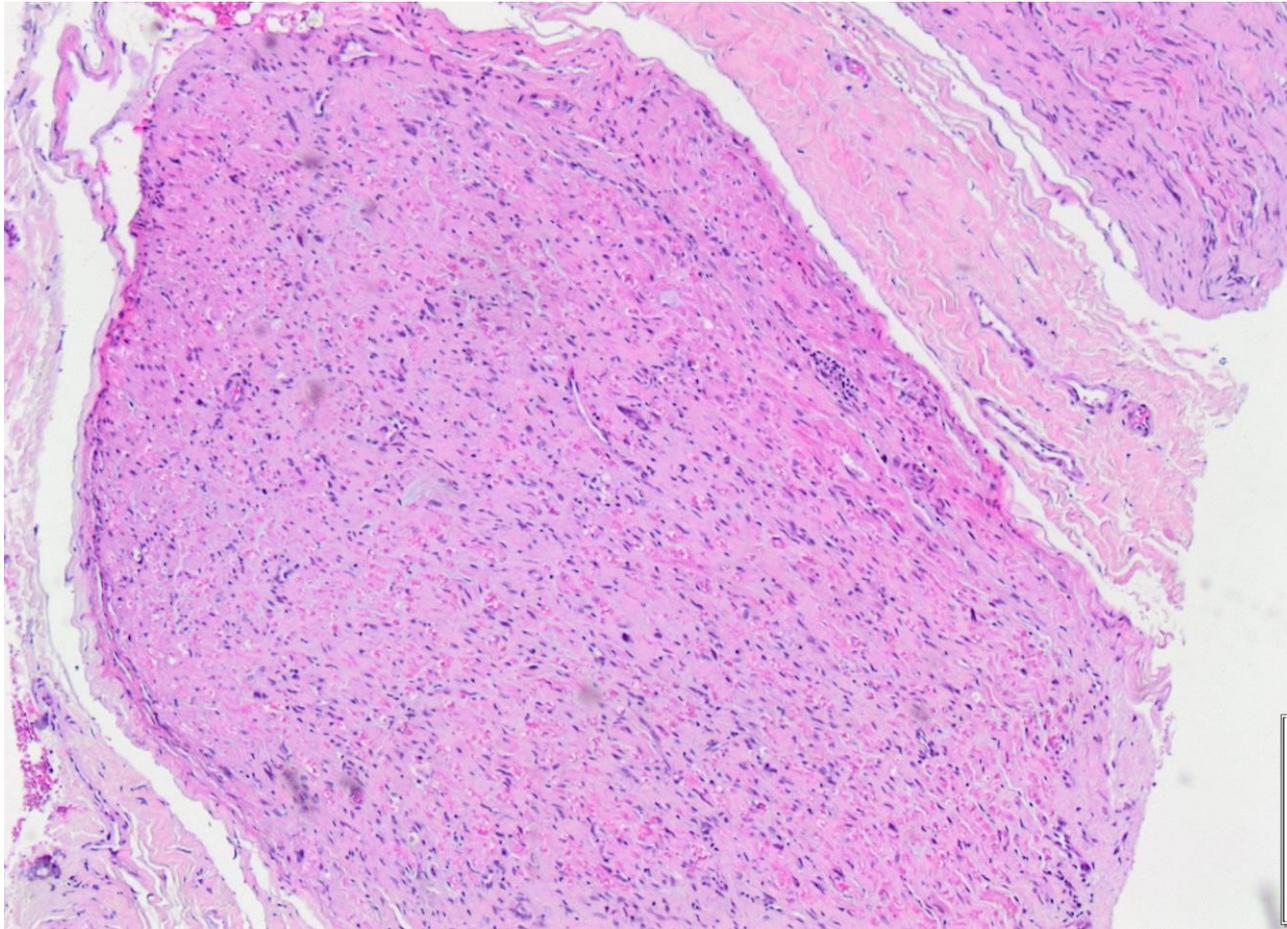

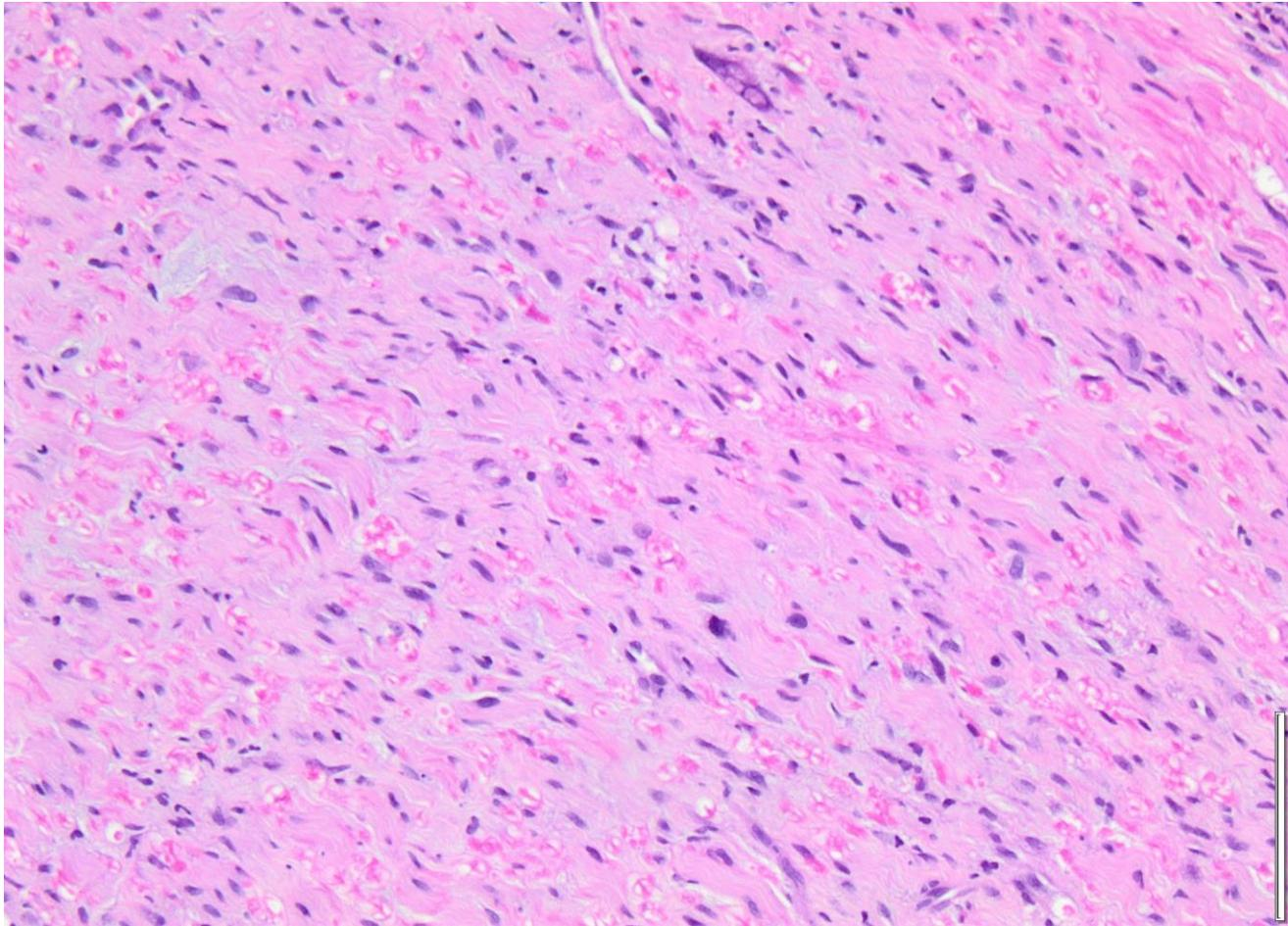

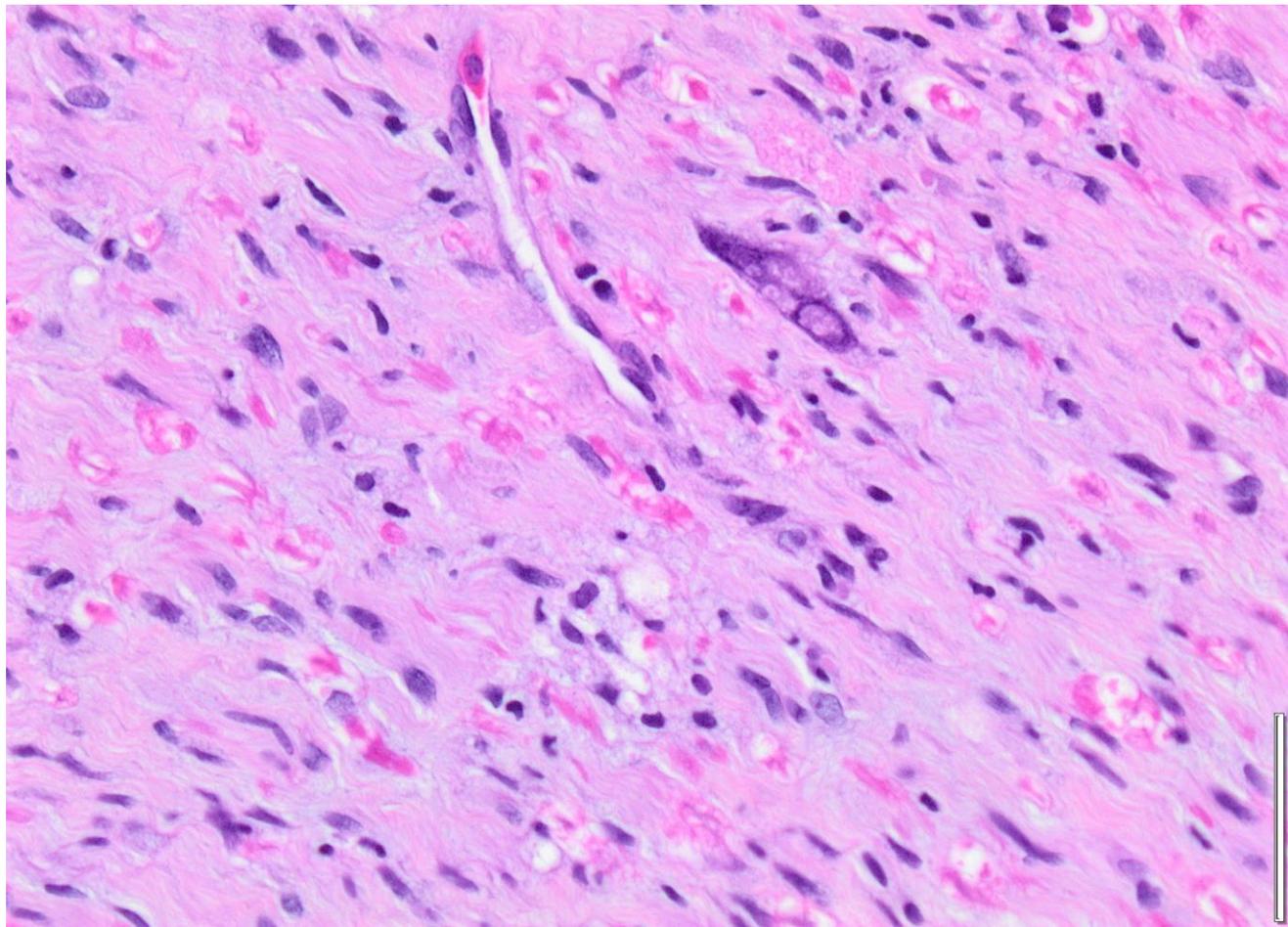

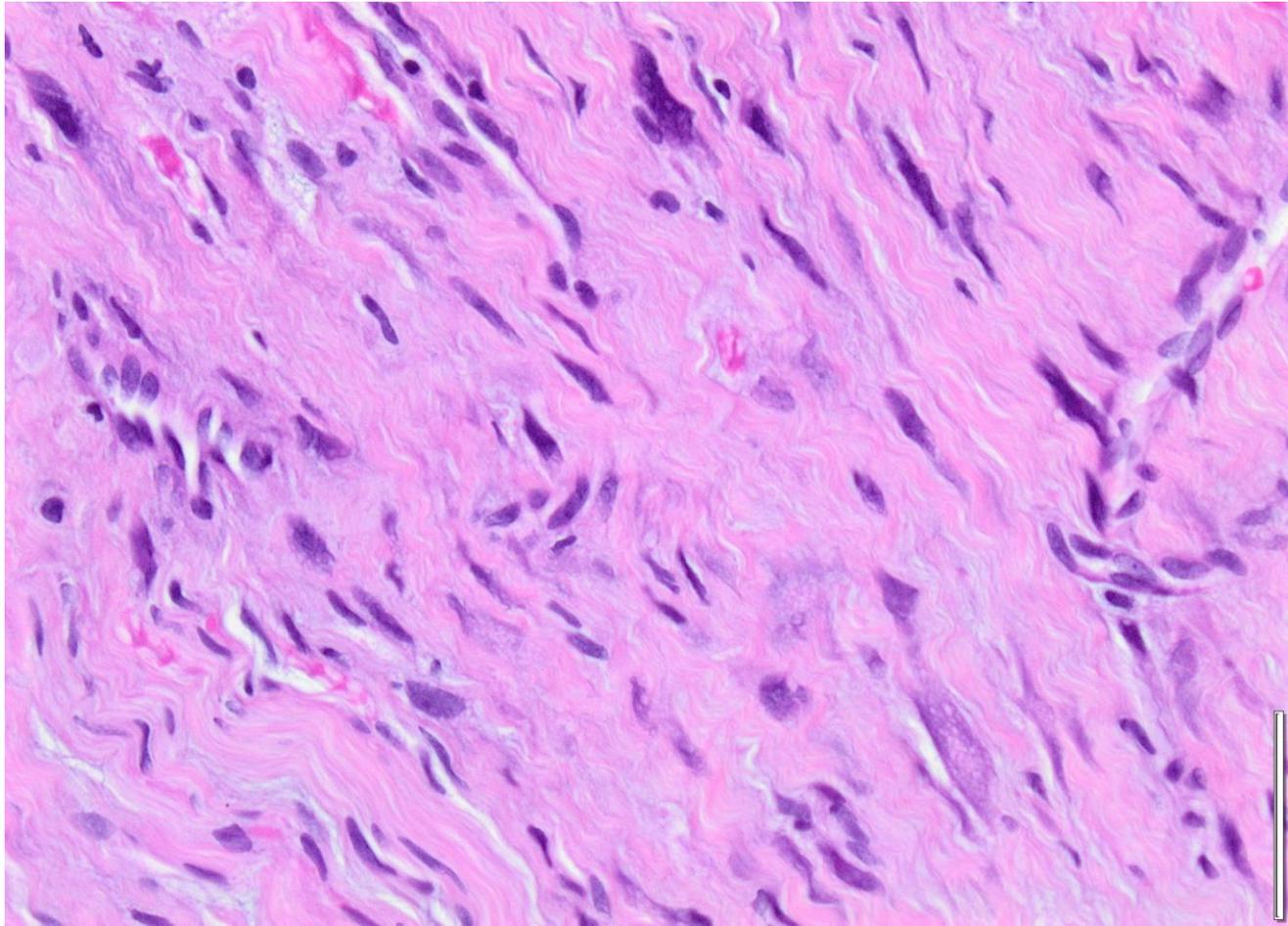

Kasuistik 14-21

Welche Zusatzuntersuchungen beauftragen Sie?

Welche Diagnose stellen Sie?