Kasuistik 22-21

41-jährige Frau

5 cm großer Tumor periartikulär

Knie rechts



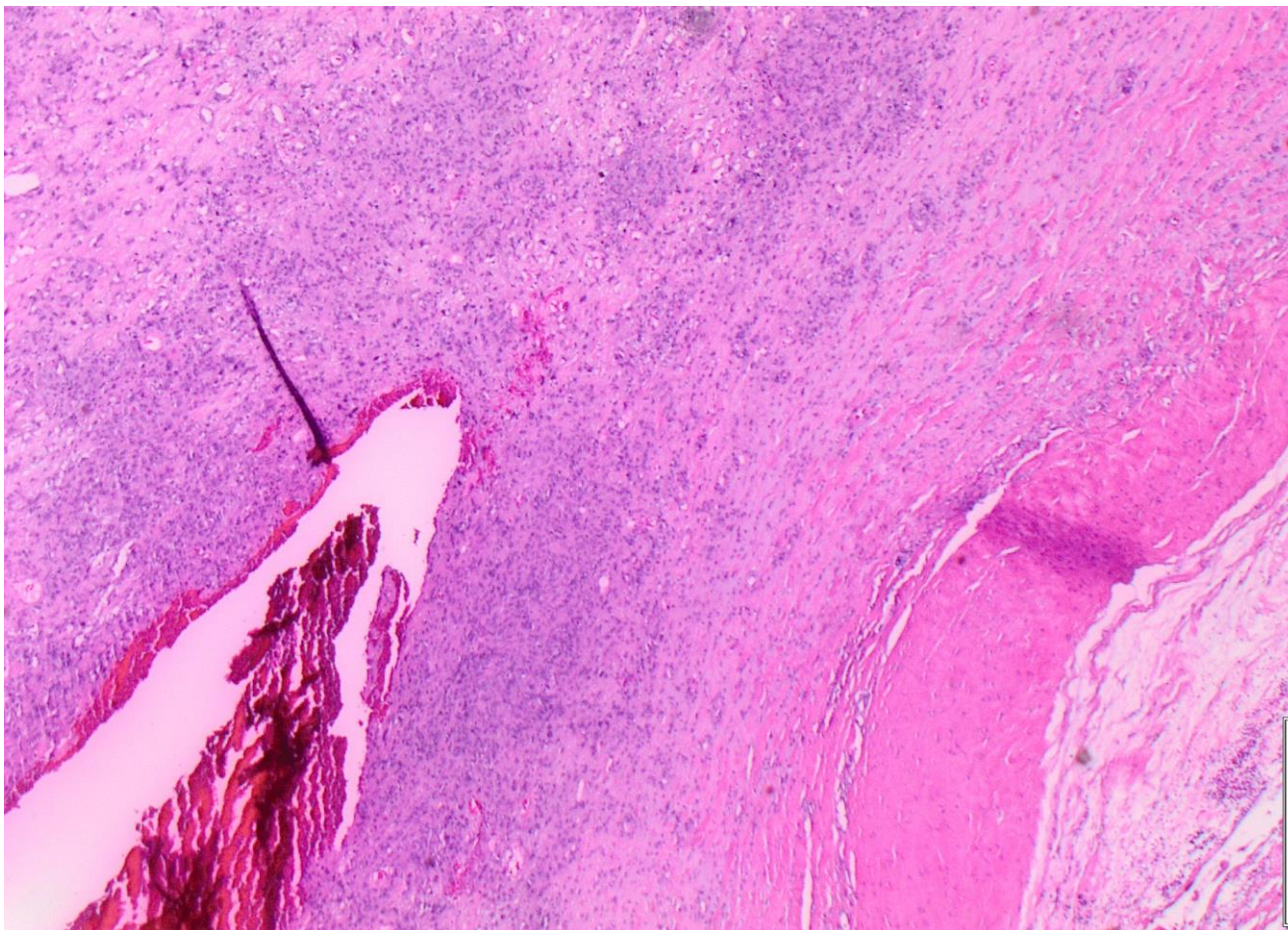

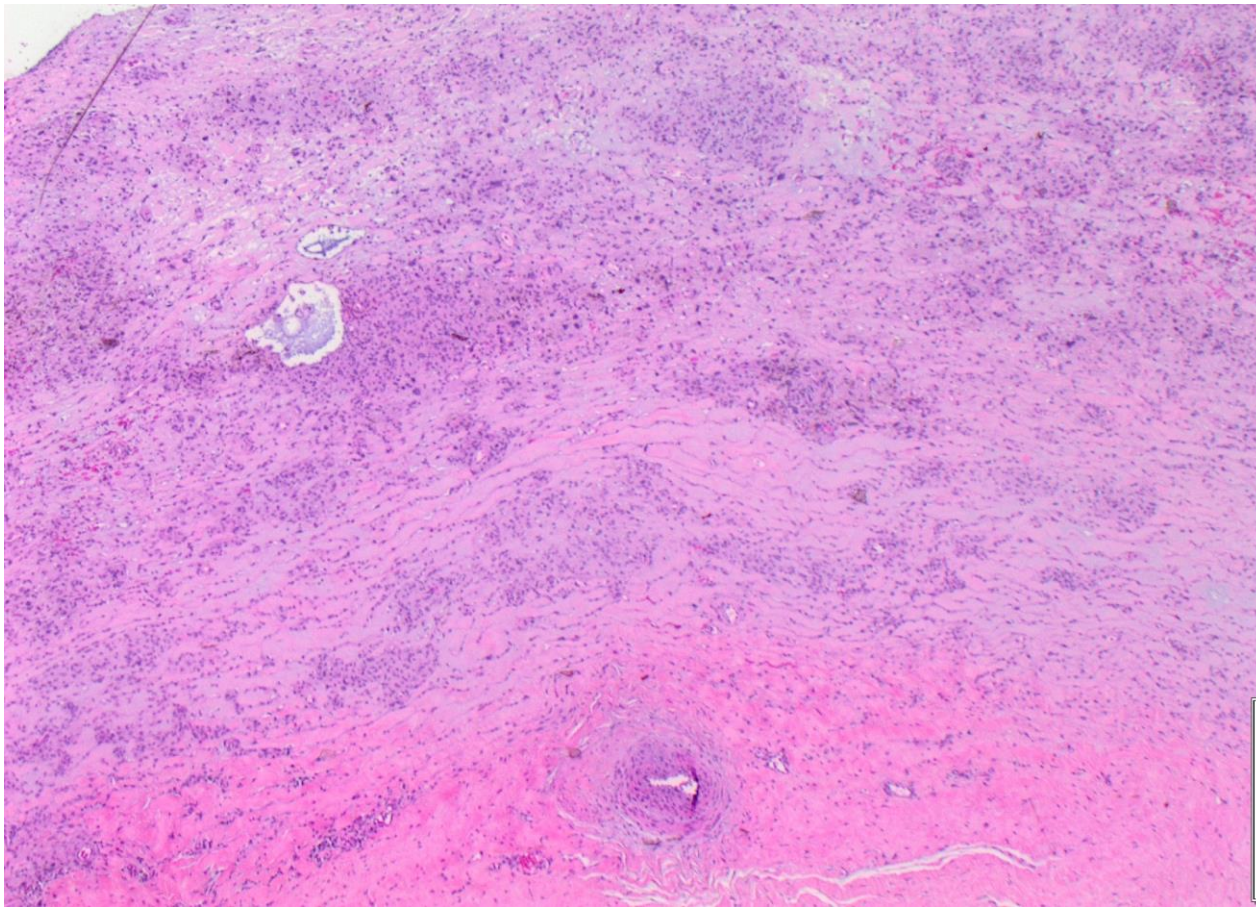

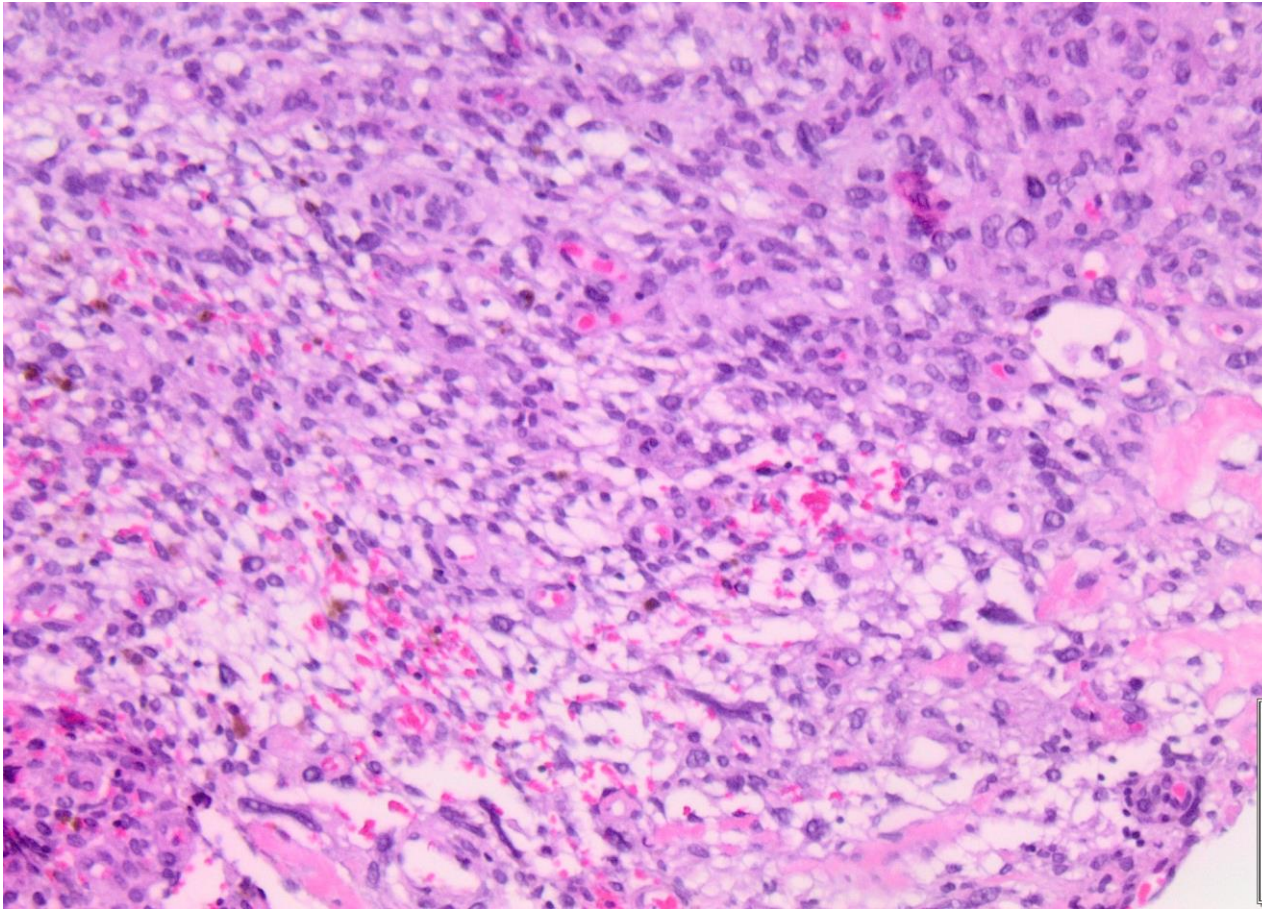

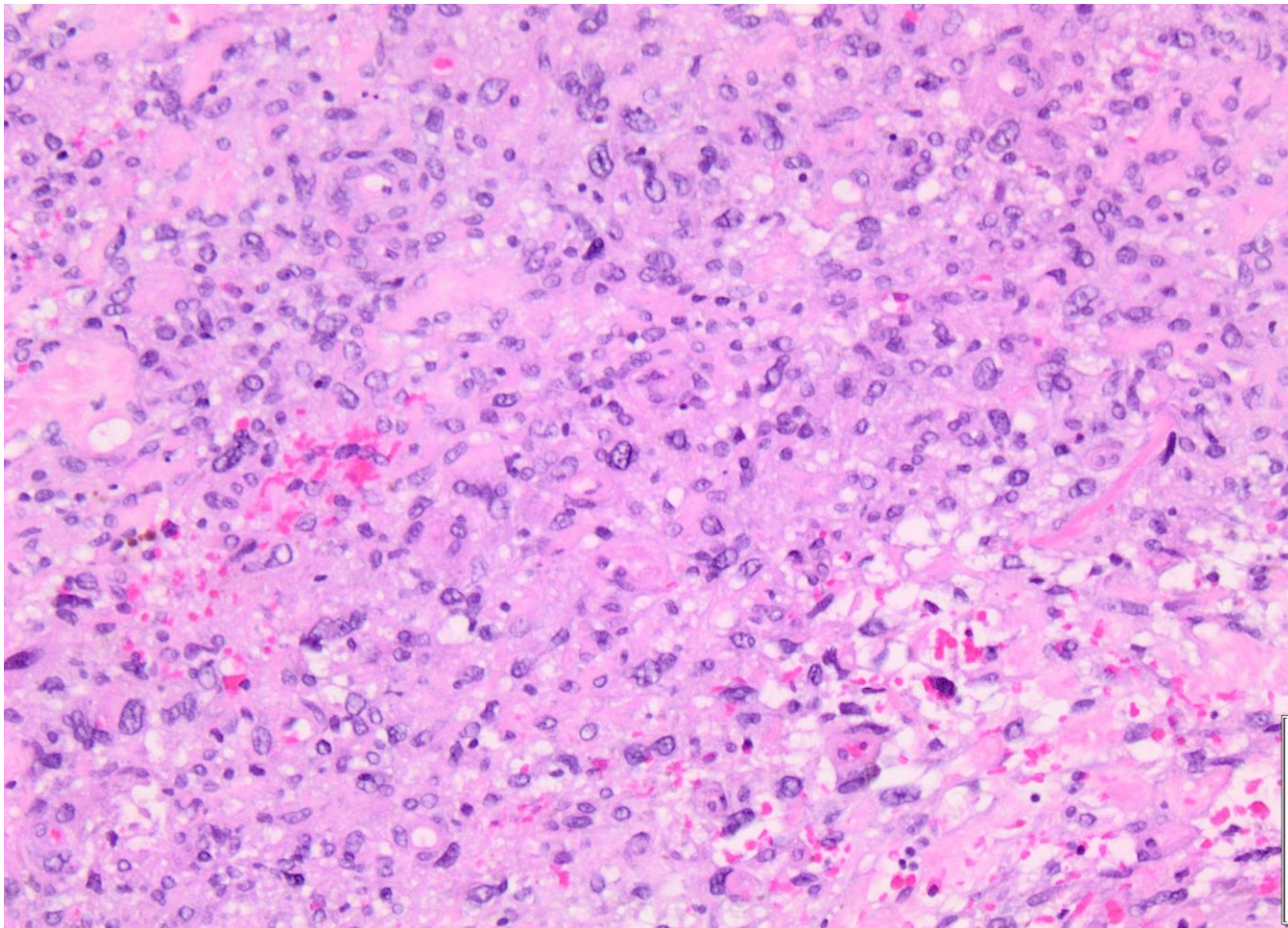

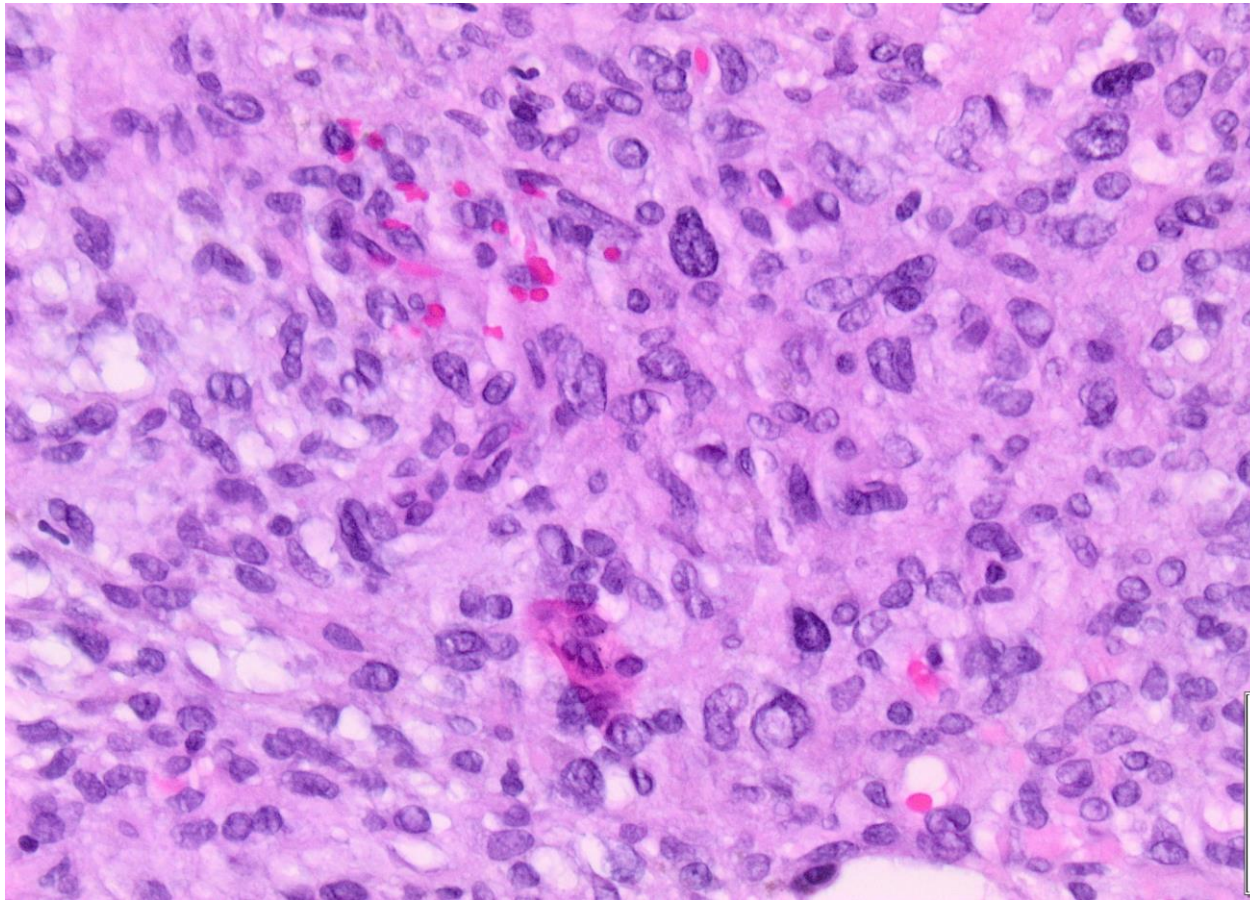

Desmin



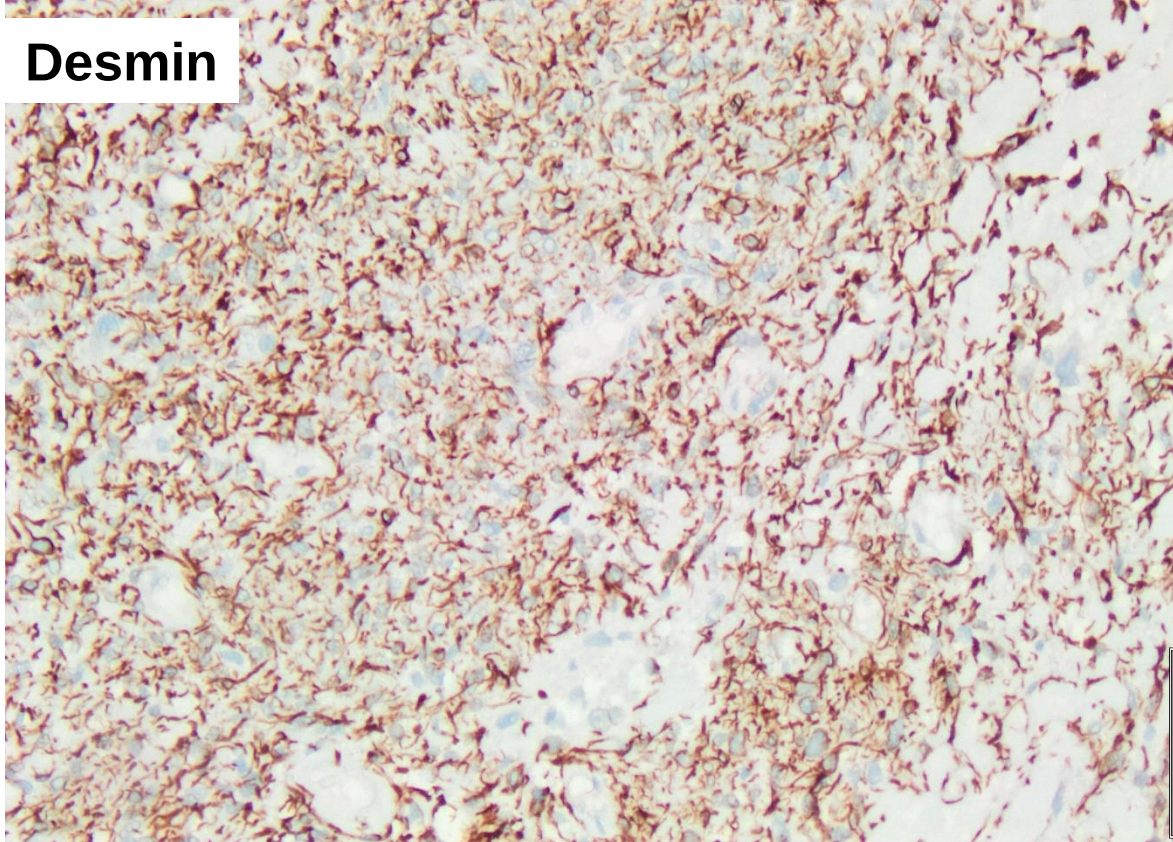

Ki67



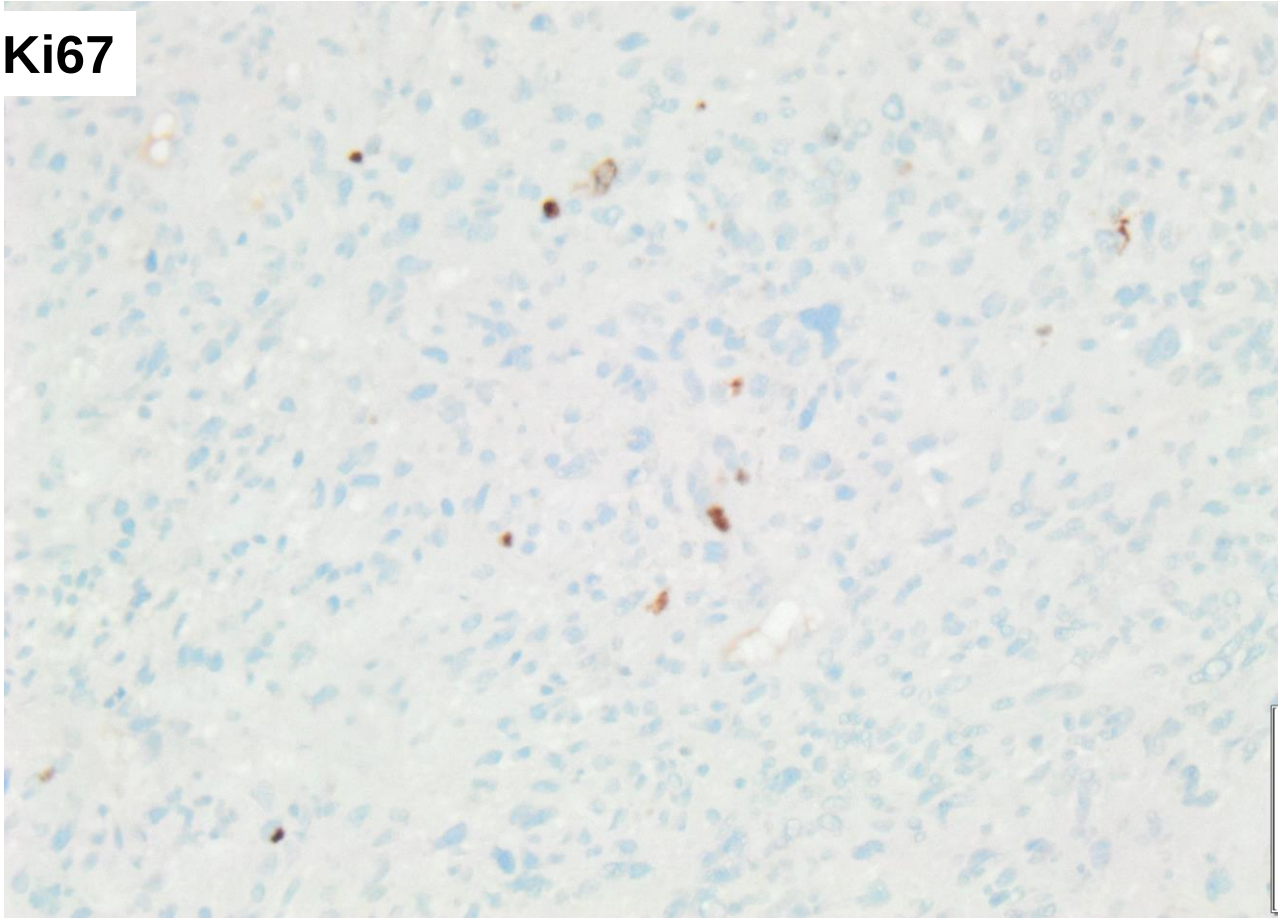

Kasuistik 22-21

Welche Zusatzuntersuchungen beauftragen Sie?

Welche Diagnose stellen Sie?