# Kasuistik 24-21

40-jährige Frau

8 cm großer teils zystischer  
Tumor des distalen Femur



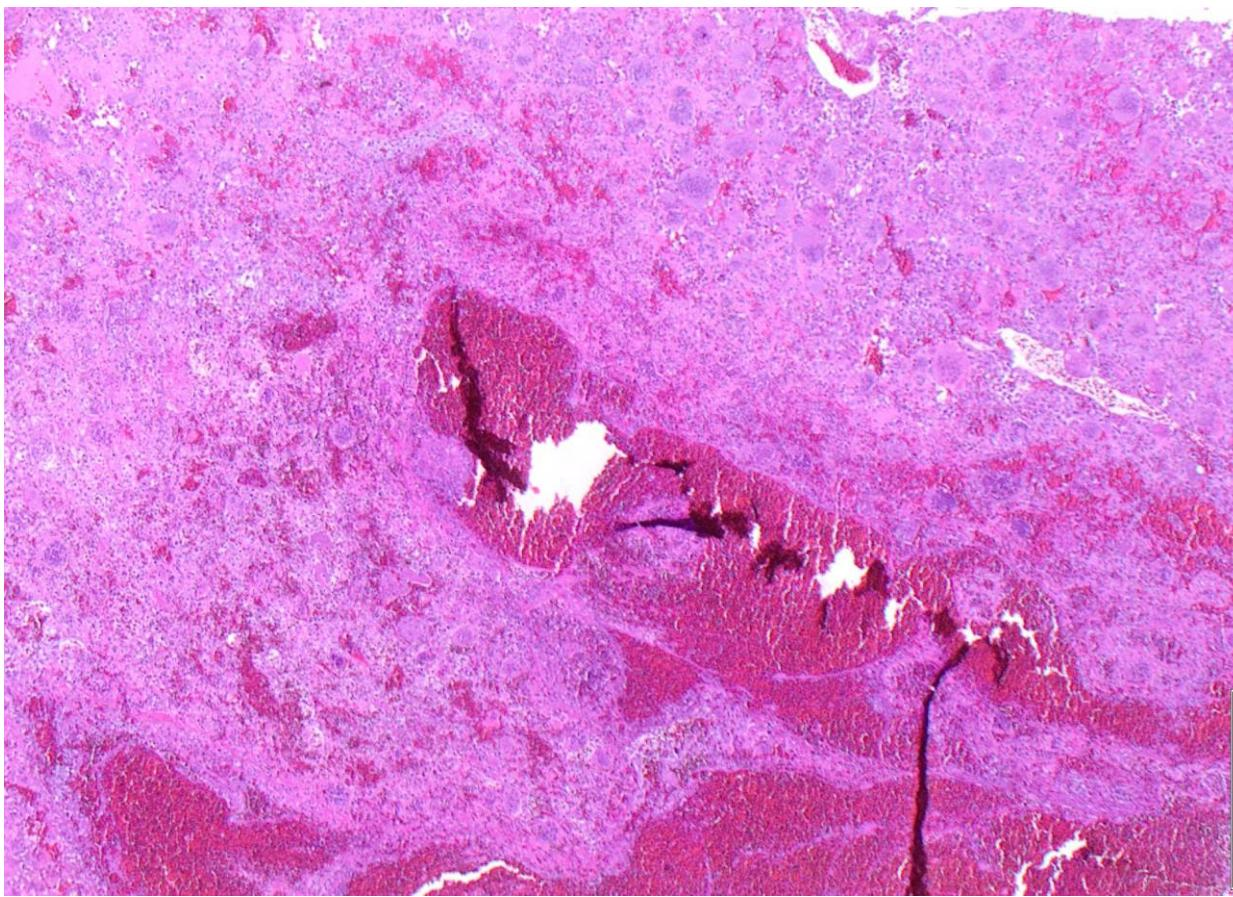

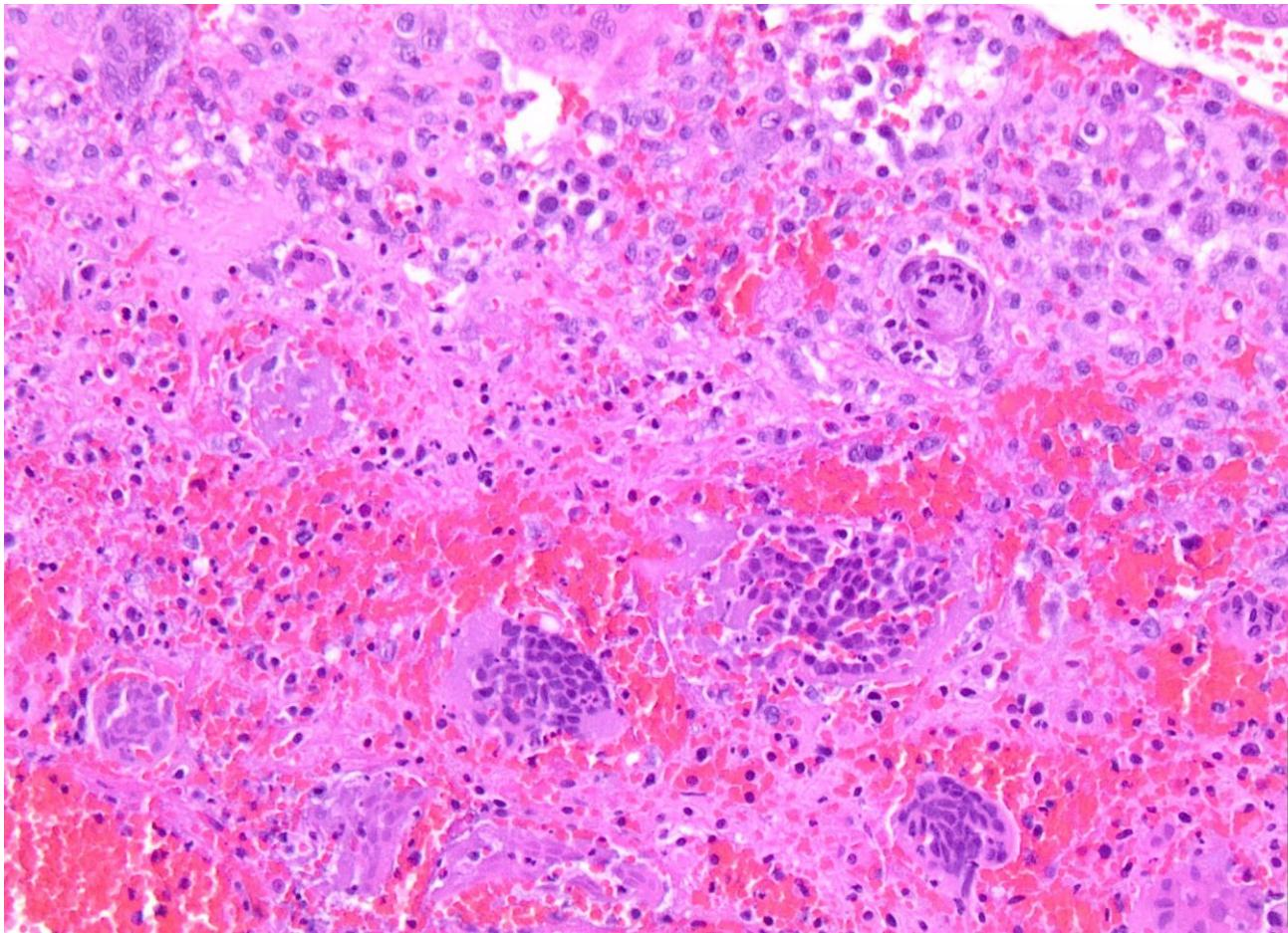

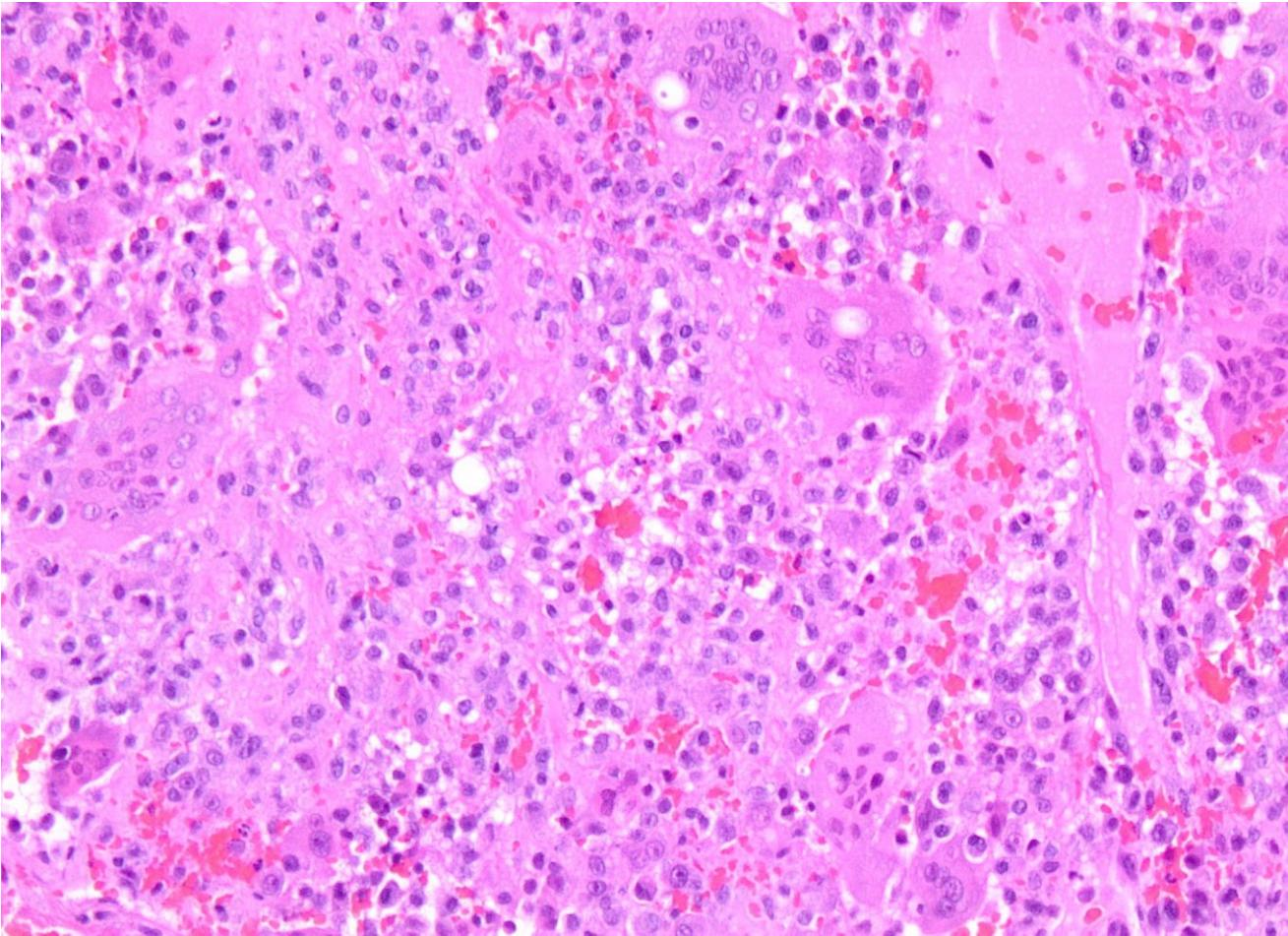

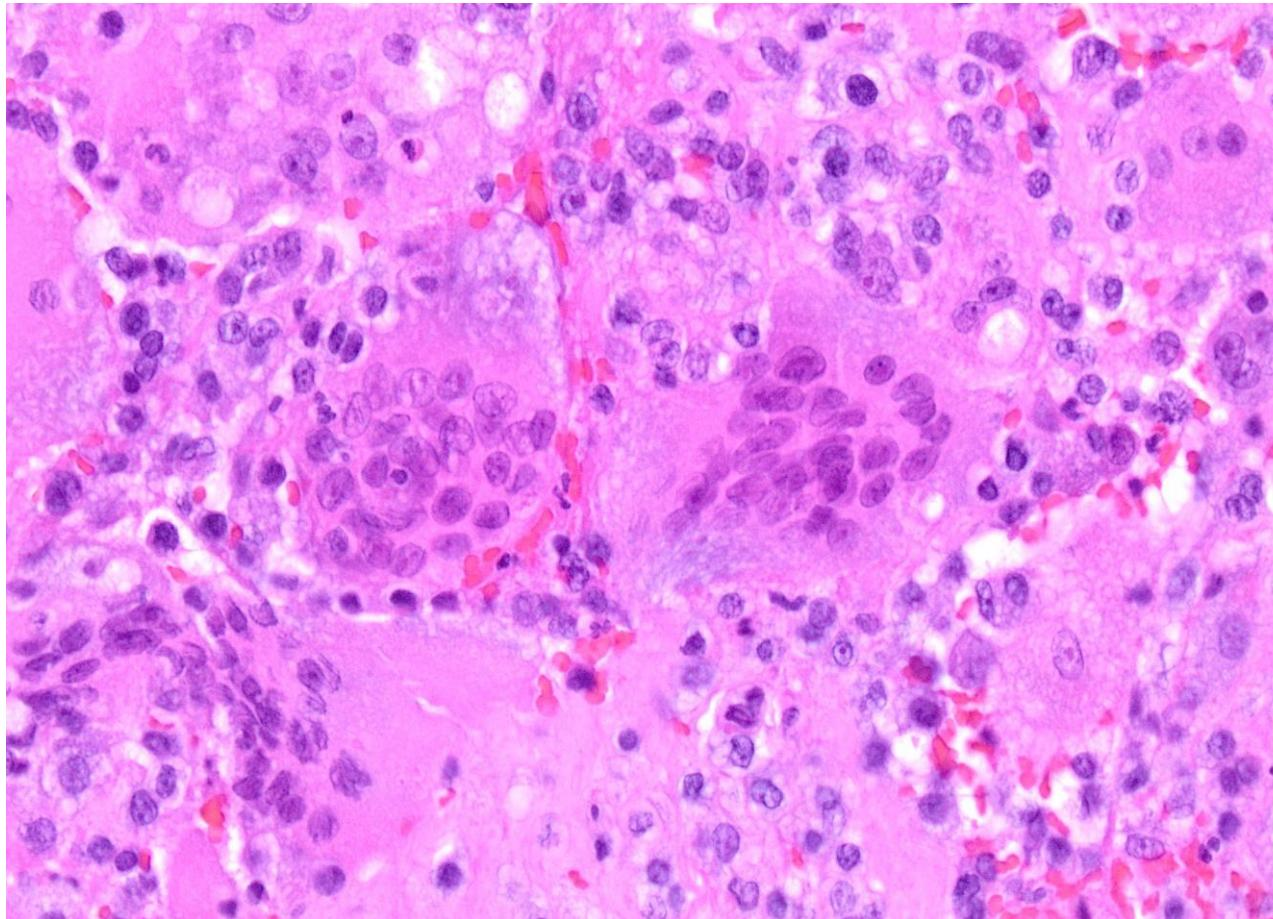

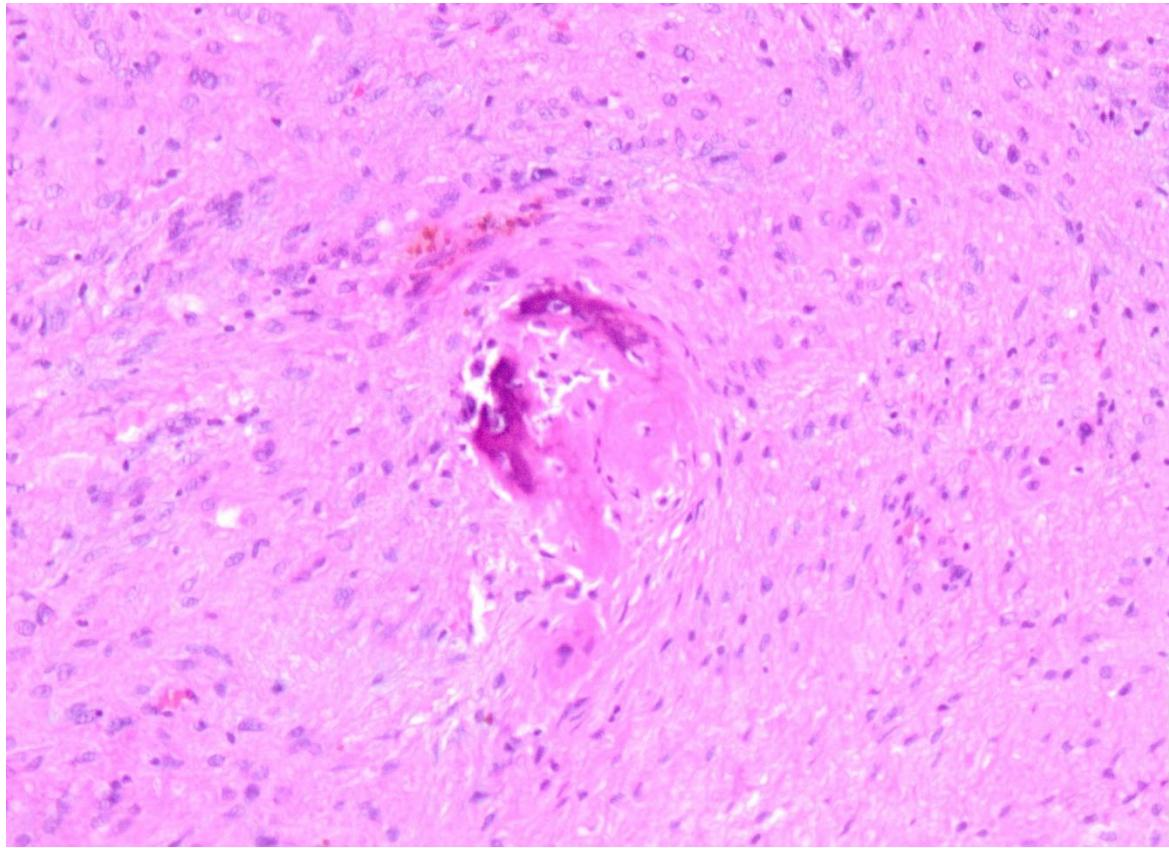

**p63**



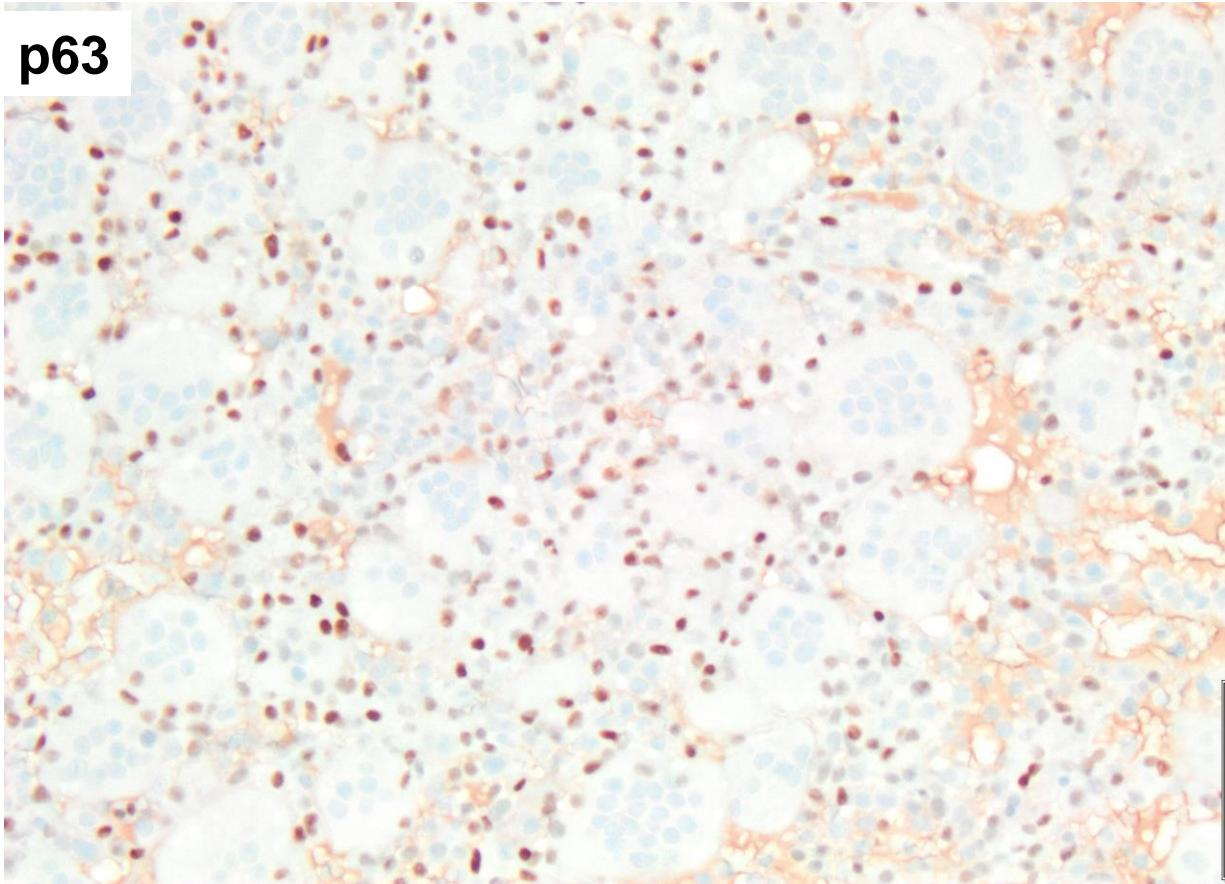

**SATB2**





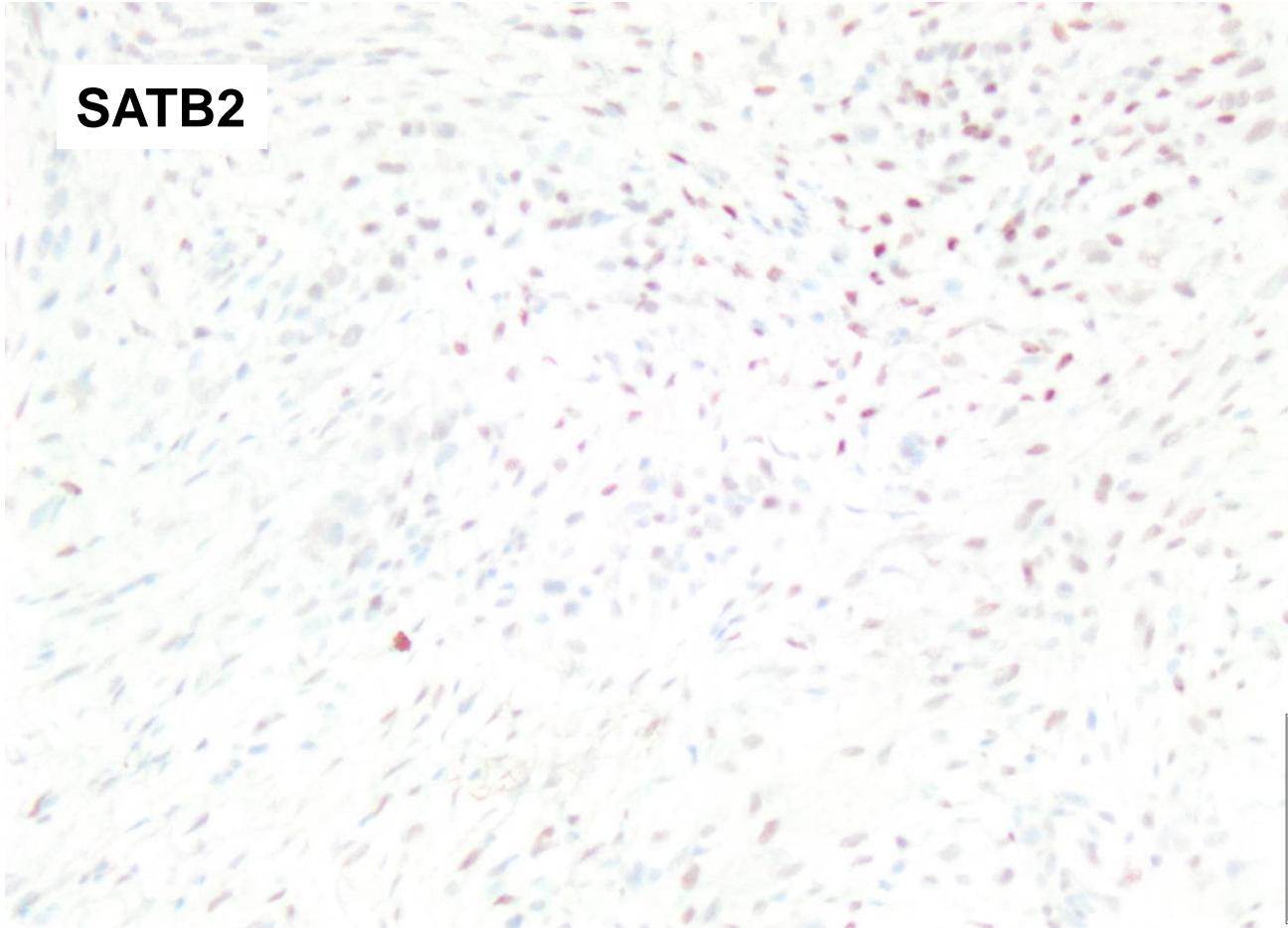

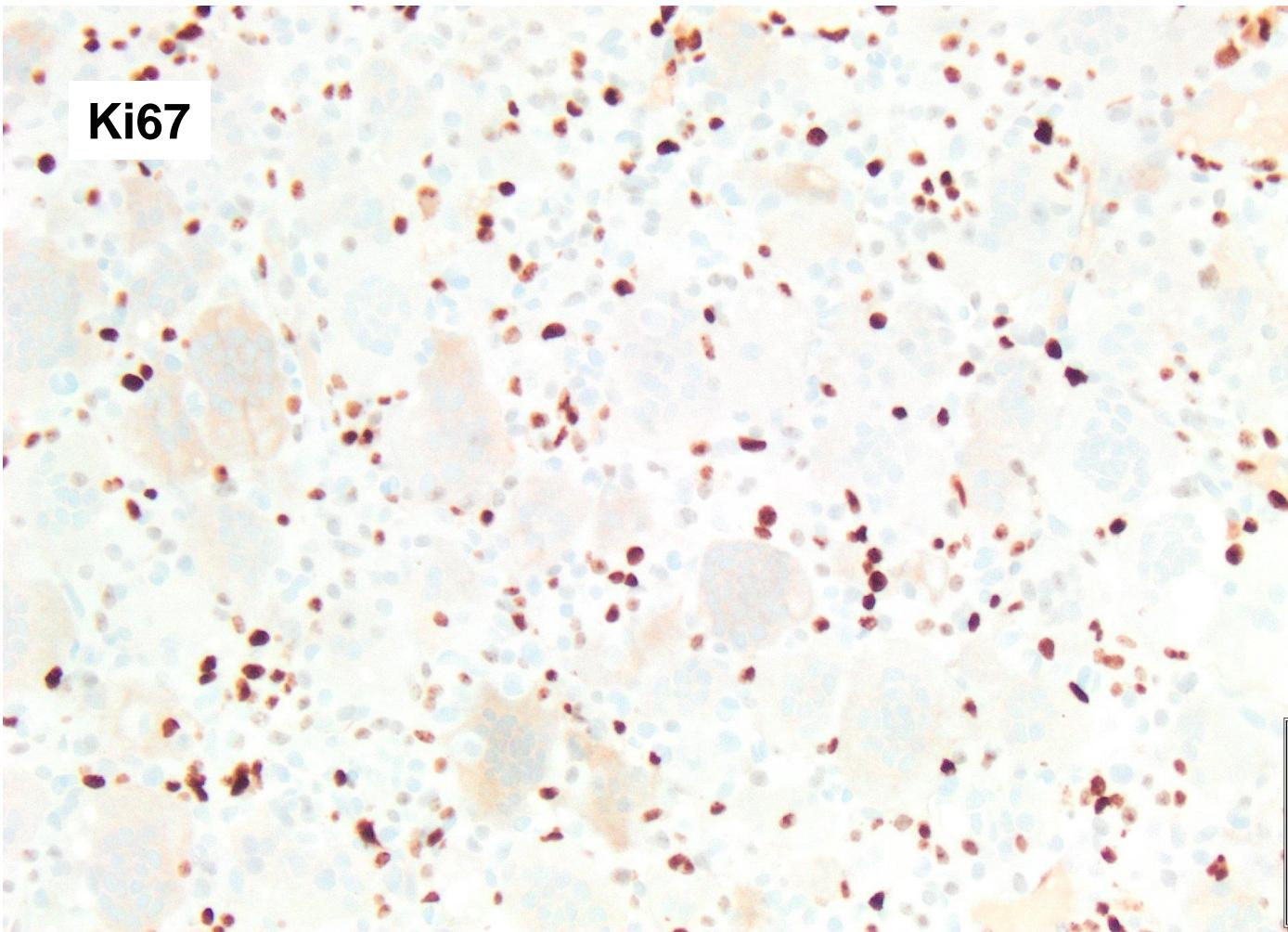

# Kasuistik 24-21

Welche Zusatzuntersuchungen beauftragen Sie?

Welche Diagnose stellen Sie?