

Kasuistik 26-21

67-jähriger Mann

17 cm großer Tumor

Intraossär linker proximaler

Femur









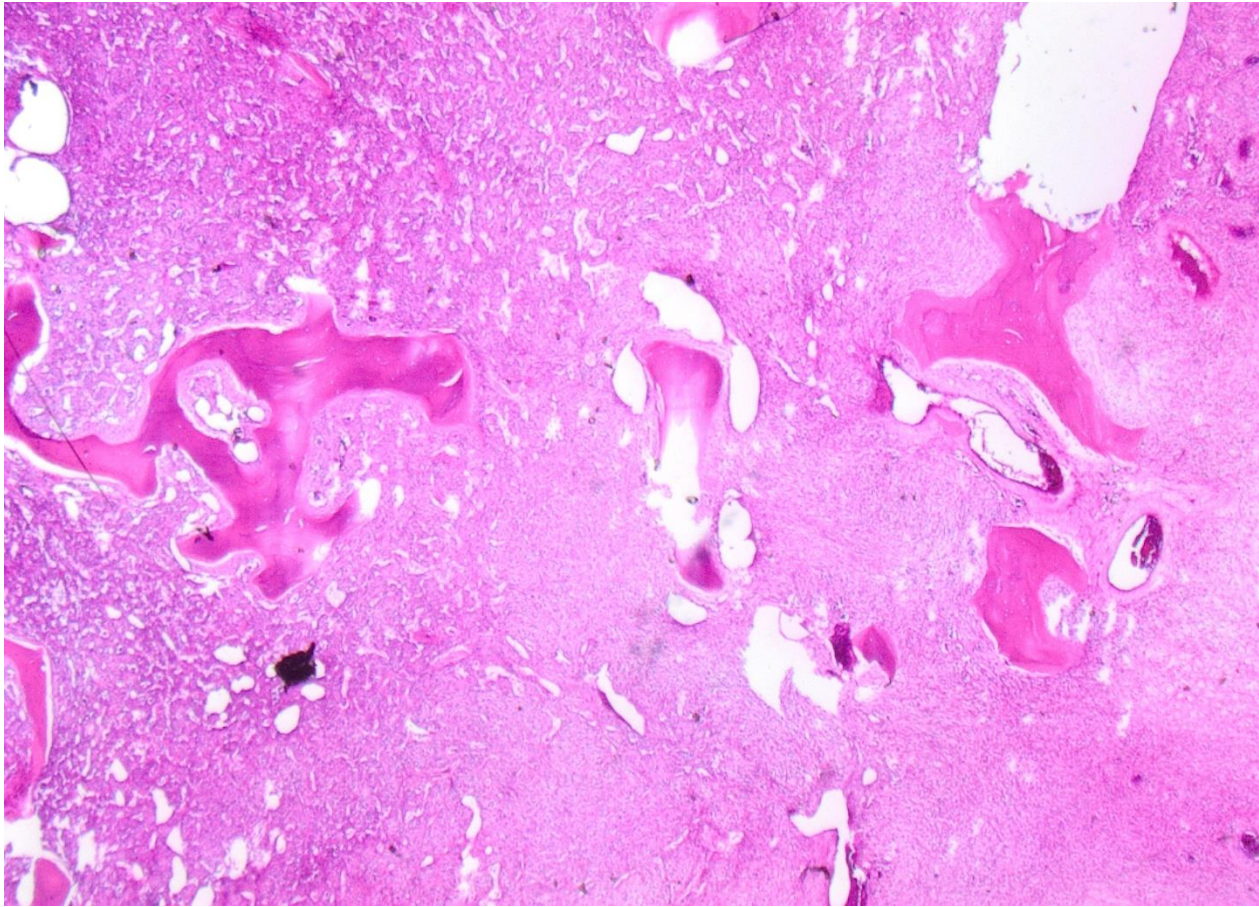

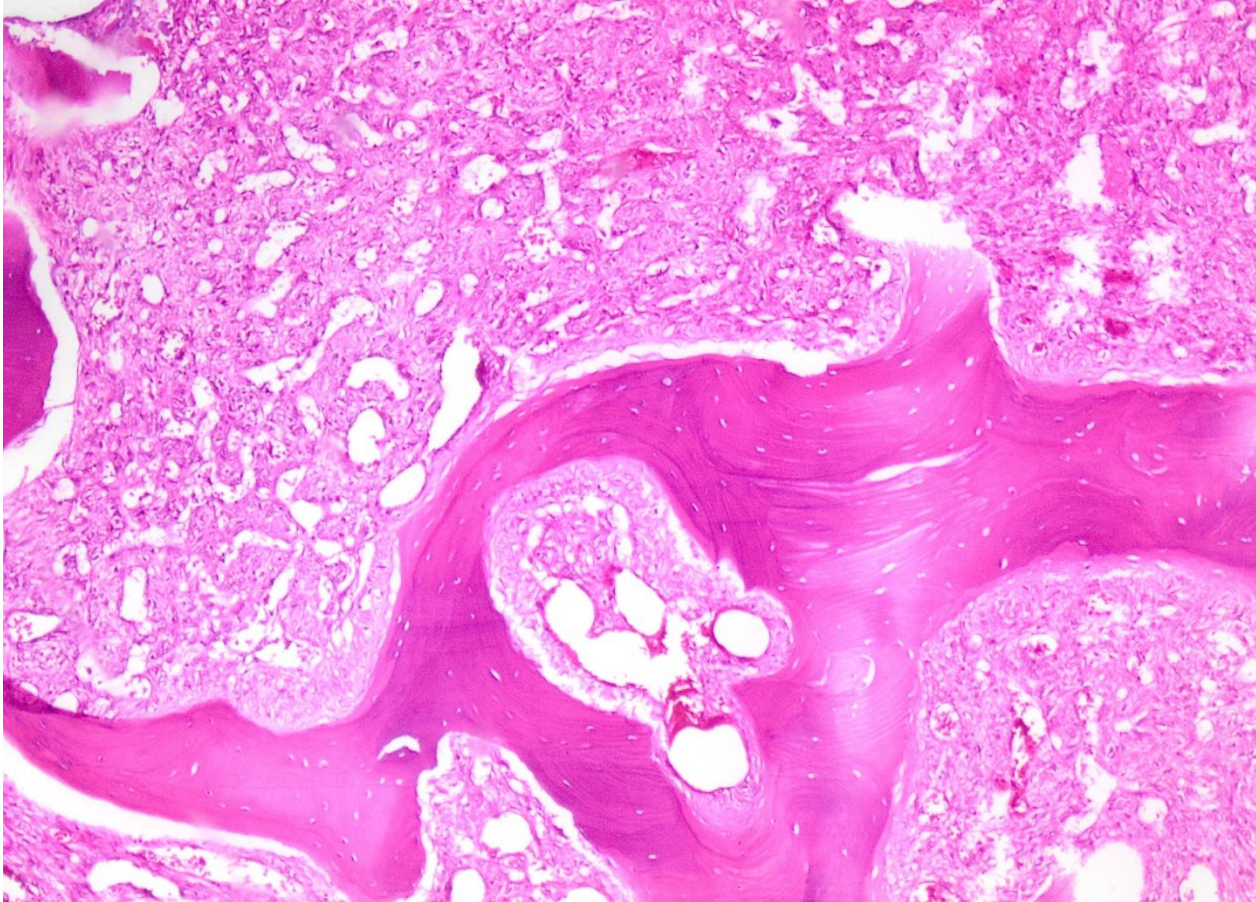

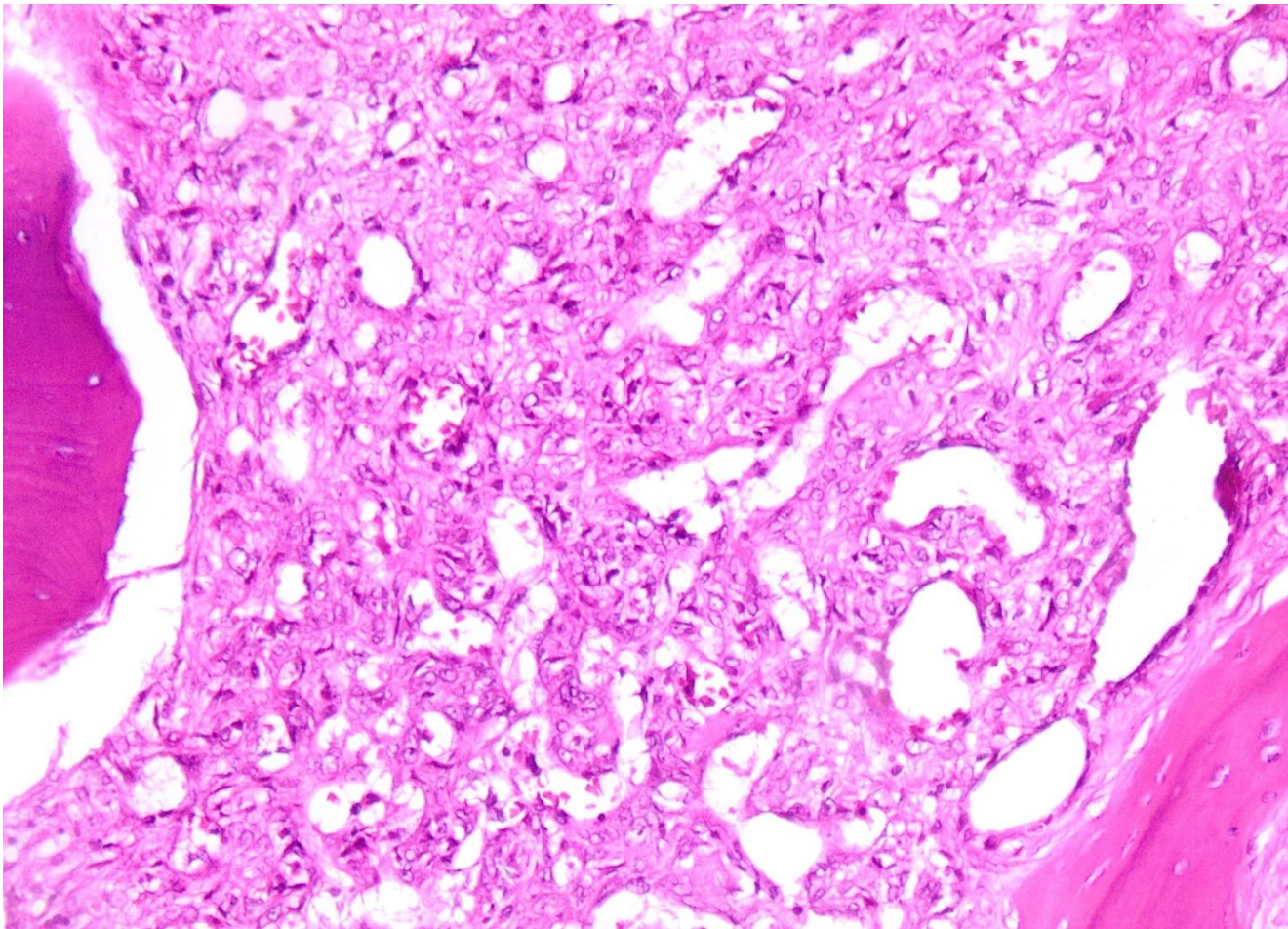

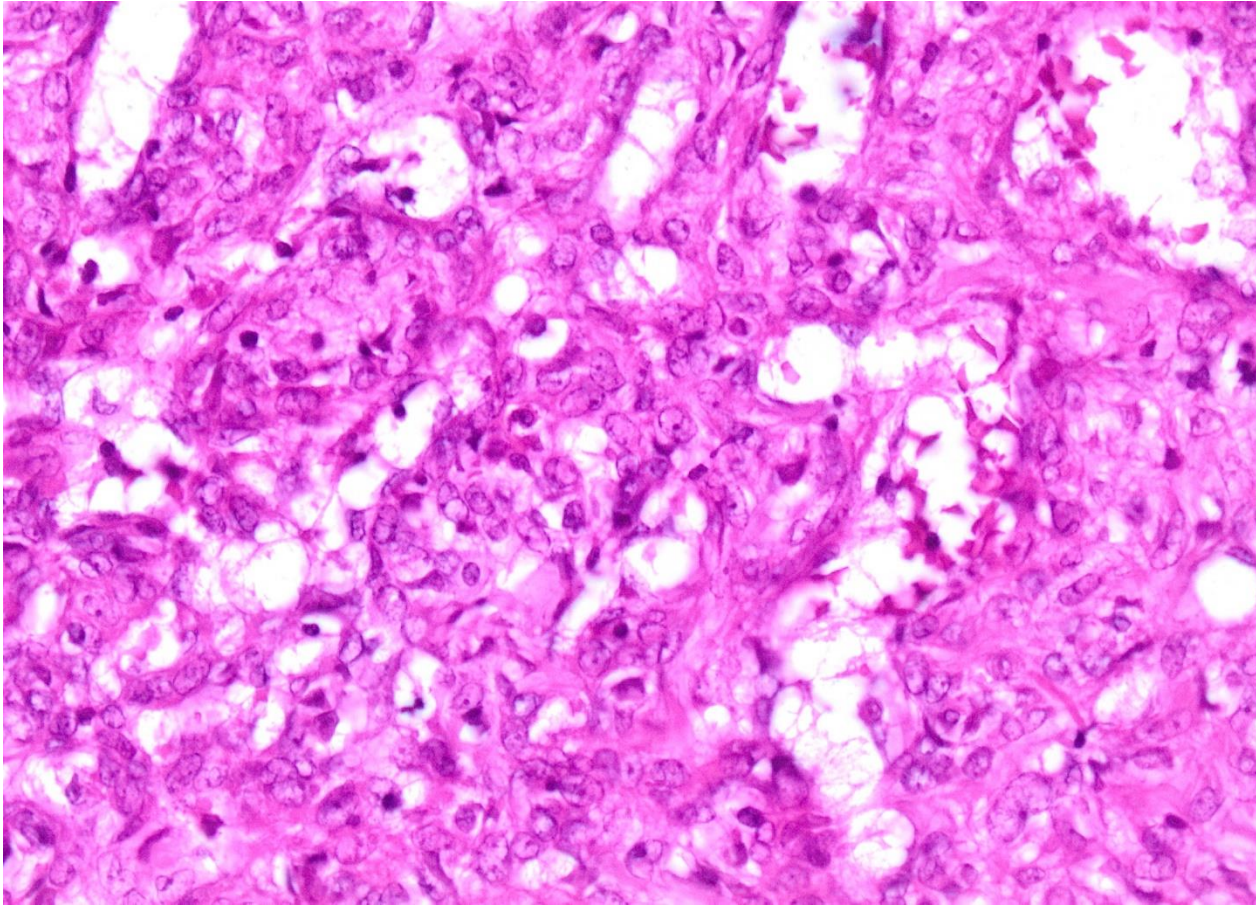

Kasuistik 26-21

Welche Zusatzuntersuchungen beauftragen Sie?

Welche Diagnose stellen Sie?