

Kasuistik 27-21

71-jährige Frau

4 cm großer Tumor

rasch entwickelt

Glabella

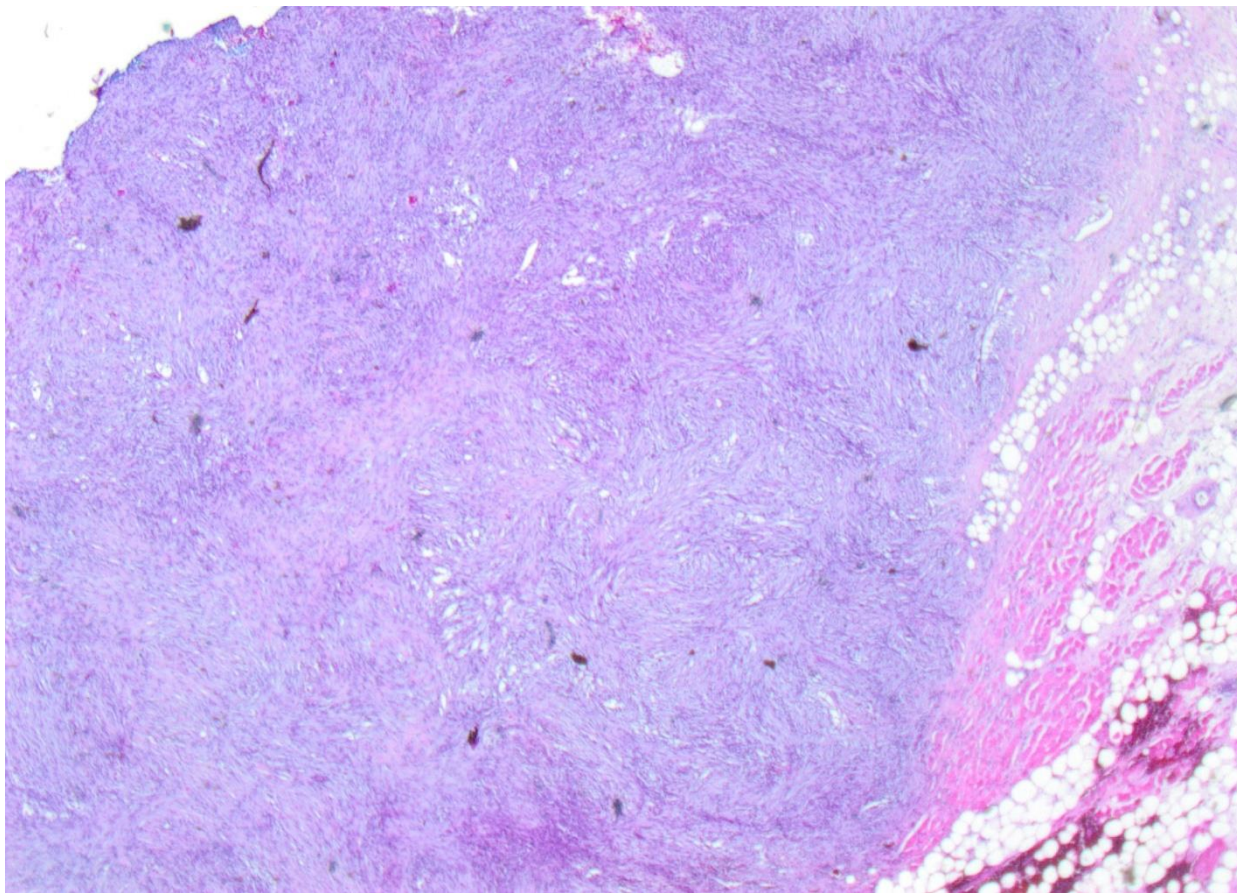

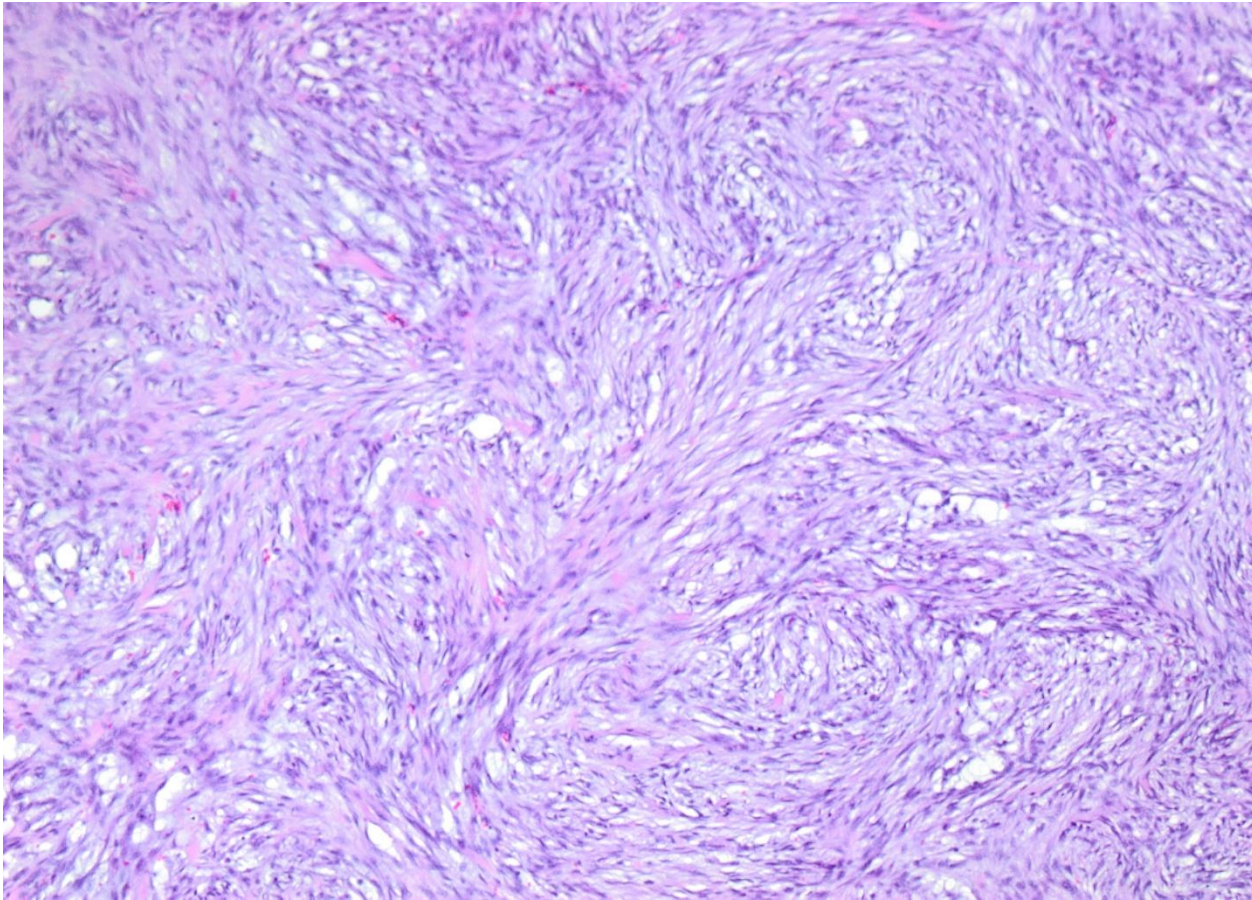

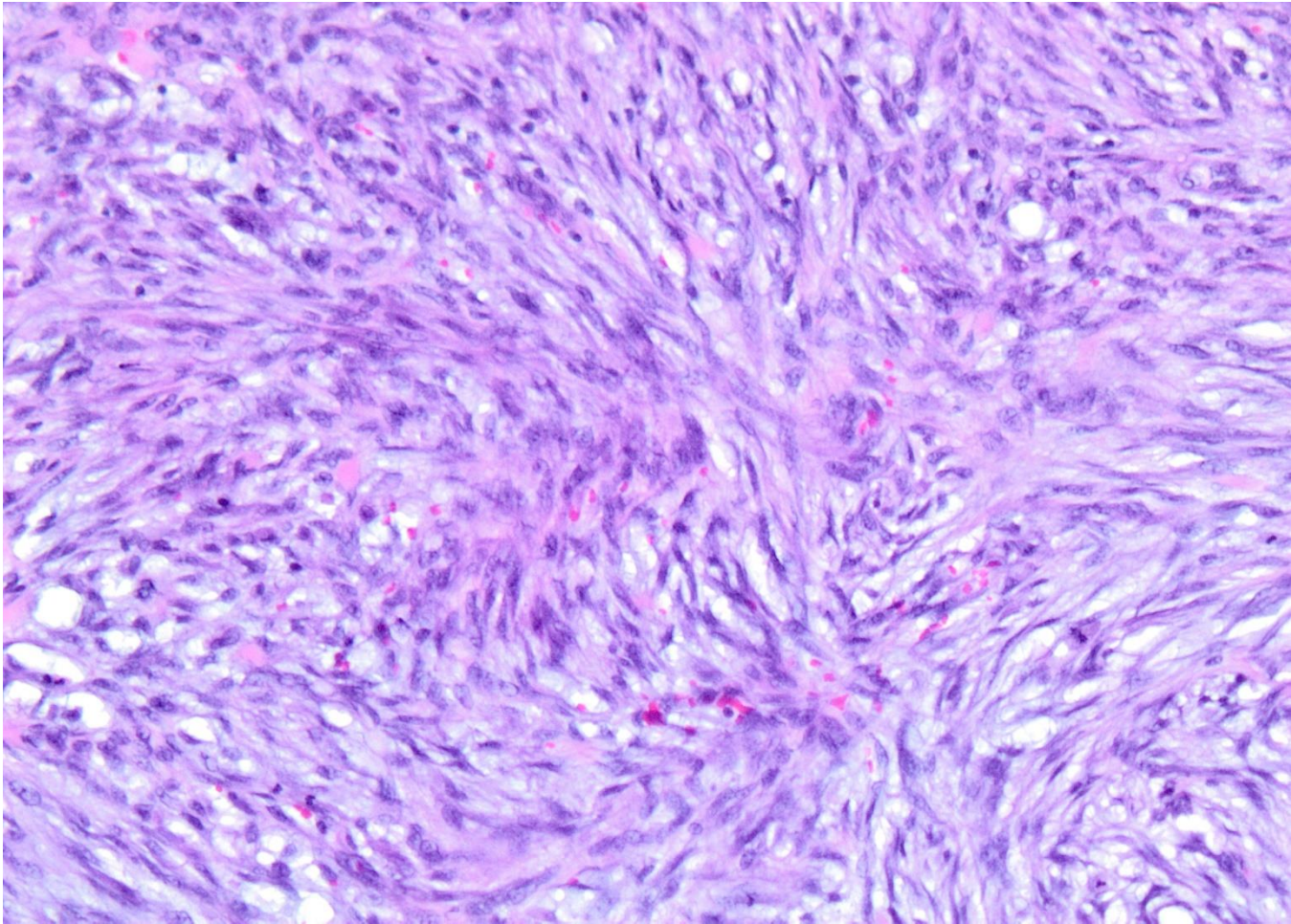

Sm-Aktin





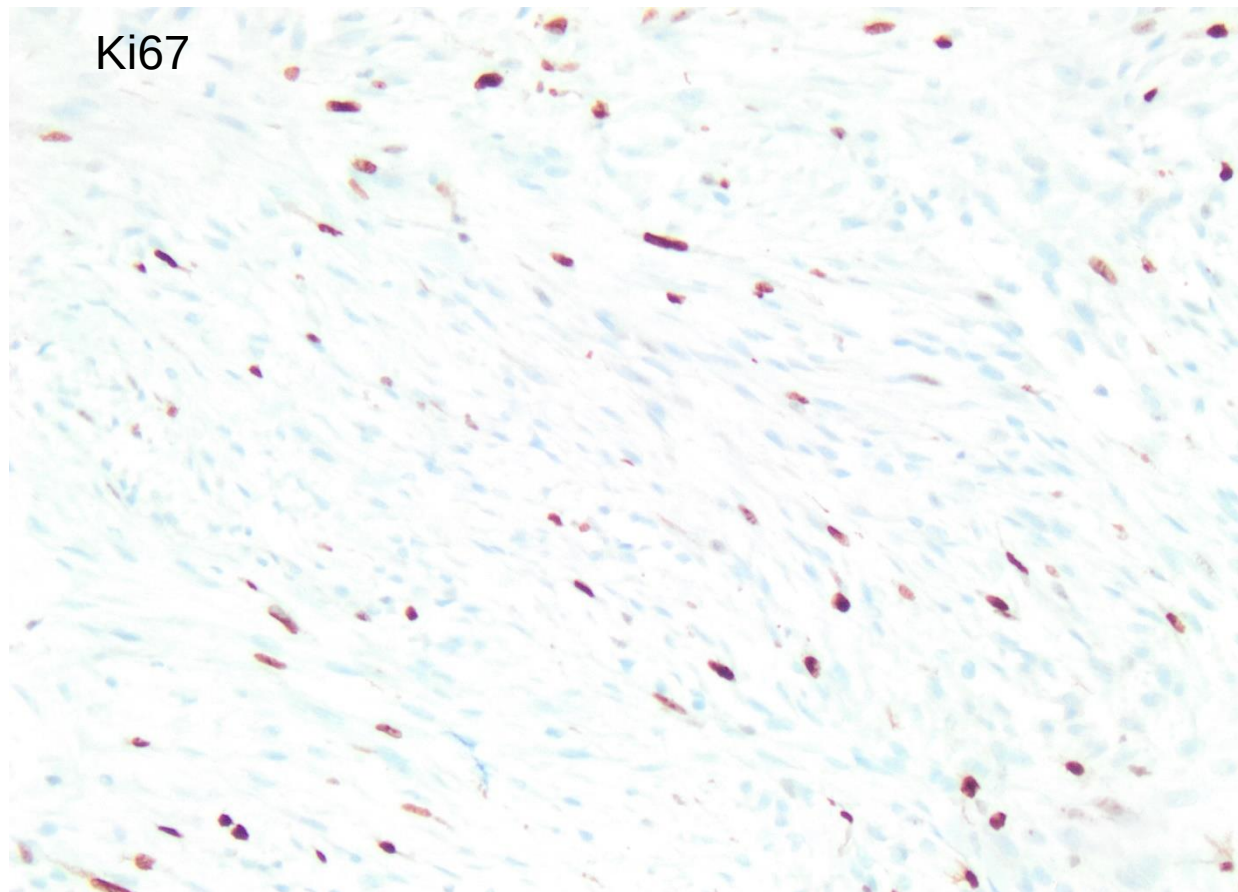

Kasuistik 27-21

Welche Zusatzuntersuchungen beauftragen Sie?

Welche Diagnose stellen Sie?